

# HYBRID IMAGING FOR THE DETECTION OF OBSTRUCTIVE CORONARY ARTERY DISEASE

Esa Joutsiniemi

TURUN YLIOPISTON JULKAISUJA – ANNALES UNIVERSITATIS TURKUENSIS SARJA - SER. D OSA – TOM. 1438 | MEDICA - ODONTOLOGICA | TURKU 2019



# HYBRID IMAGING FOR THE DETECTION OF OBSTRUCTIVE CORONARY ARTERY DISEASE

Esa Joutsiniemi

TURUN YLIOPISTON JULKAISUJA – ANNALES UNIVERSITATIS TURKUENSIS SARJA - SER. D OSA – TOM. 1438 | MEDICA – ODONTOLOGICA | TURKU 2019

### **University of Turku**

Faculty of Medicine Cardiology and Cardiovascular Medicine, and Clinical Physiology and Isoptope Medicine Turku Doctoral Programme in Clinical Reseach Heart Centre and PET Centre Turku, Finland

### Supervised by

Associate Professor Antti Saraste, MD, PhD Heart Centre and Turku PET Centre University of Turku Turku, Finland Docent Heikki Ukkonen, MD, PhD Heart Centre University of Turku Turku, Finland

### **Reviewed by**

Docent Olli Anttonen, MD, PhD University of Oulu Päijät-Häme Central Hospital Lahti, Finland Docent Timo Mäkikallio, MD, PhD University of Oulu Oulu University Hospital Oulu, Finland

### Opponent

Professor Jari Laukkanen, MD, PhD University of Jyväskylä Jyväskylä Central Hospital Jyväskylä, Finland

The originality of this thesis has been checked in accordance with the University of Turku quality assurance system using the Turnitin Originality Check service.

ISBN 978-951-29-7724-6 (PRINT) ISBN 978-951-29-7725-3 (PDF) ISSN 0355-9483 (Print) ISSN 2343-3213 (Online) Painosalama Oy – Turku, Finland 2019

To Siiri and Alvar

#### Esa Joutsiniemi

Hybrid Imaging for the Detection of Obstructive Coronary Artery Disease University of Turku, Faculty of Medicine, Cardiology and Cardiovascular Medicine, and Clinical Physiology and Isotope Medicine, Turku Doctoral Programme in Clinical Reseach, Heart Centre and PET Centre, Turku, Finland

#### ABSTRACT

Coronary artery disease (CAD) is globally one of the leading causes of morbidity and mortality. CAD develops over decades when coronary arteries obstruct, typically causing chest pain symptoms and, in the worst case, death. Nowadays, obstructive CAD can be prevented and treated with modern and potent therapies; hence, accurate diagnostic tools have become more important. The aim of this thesis was to evaluate hybrid imaging techniques, i.e., combinations of two imaging techniques, for use in the detection of obstructive CAD. We evaluated the feasibility and accuracy of combined coronary computed tomography angiography (CTA) and either positron emission tomography (PET) myocardial perfusion imaging or coronary Doppler ultrasound to detect obstructive CAD in 107 symptomatic patents with an intermediate (30-70%) pretest probability of disease. Techniques were compared with invasive coronary angiography combined with physiological evaluation by fractional flow reserve. Our results showed that hybrid PET-CTA was highly accurate for detecting obstructive CAD and more accurate than either technique alone. Furthermore, measurement of myocardial blood flow by PET during vasodilator stress only was sufficient to evaluate the hemodynamic significance of coronary stenosis. We found that assessment of the coronary flow velocity profile at rest by Doppler ultrasound provides information on the hemodynamic significance of coronary stenosis identified by coronary CTA and may aid in detecting obstructive CAD.

These results show the feasibility of hybrid imaging and demonstrate that it provides improved accuracy in detecting obstructive CAD as compared with standalone coronary CTA.

KEYWORDS: Coronary Artery Disease, Computed Tomography, Coronary Ultrasound, Positron Emission Tomography

#### Esa Joutsiniemi

Hybridikuvantaminen ahtauttavan sepelvaltimotaudin diagnostiikassa Turun yliopisto, Lääketieteellinen tiedekunta, Kardiologia ja kardiovaskulaarilääketiede sekä Kliininen fysiologia ja isotooppilääketiede, Turun kliininen tohtoriohjelma, Sydänkeskus ja PET keskus, Turku, Suomi

#### TIIVISTELMÄ

Sepelvaltimotauti on yksi yleisimmistä kuolemaan johtavista sairauksista maailmassa. Tauti kehittyy vuosikymmenten aikana, jolloin sepelvaltimot ahtautuvat aiheuttaen taudille tyypilliset oireet. Nykyisillä, tehokkailla hoitomuodoilla tautia voidaan ennaltaehkäistä ja hoitaa, minkä vuoksi sairauden täsmällinen diagnostiikka on muodostunut entistä tärkeämmäksi. Tämän väitöskirjan tavoite oli tutkia hybridikuvantamisen, eli kahden eri kuvantamistutkimuksen yhdistelmän diagnostista osuvuutta ahtauttavan sepelvaltimotaudin toteamisessa oireisilla potilailla, joilla taudin todennäköisyys oli keskisuuri. Tutkimme sepelvaltimoiden tietokonetomografian (TT) ja joko positroniemissiotomografia (PET) -menetelmällä mitatun sydänlihaksen verenvirtauksen tai ultraäänellä mitatun sepelvaltimovirtausprofiilin yhdistelmää 107 aineistossa. potilaan Kuvantamismenetelmiä verrattiin perinteiseen katetriangiografiaan, täydennettiin tarvittaessa sepelvaltimon jota sisäisellä painemittauksella. Tulokset osoittavat, että sepelvaltimoiden TT:n ja PET-kuvauksen yhdistelmä on tarkka menetelmä ahtauttavan sepelvaltimotaudin toteamisessa ja yhdistelmä on tarkempi kuin kumpikaan menetelmä yksin. Sydänlihaksen verenvirtauksen mittaaminen PET kameralla pelkän adenosiinirasituksen aikana ilman levossa tehtävää mittausta riittää ahtauttavan sepelvaltimotaudin toteamiseen. Lisäksi havaitsimme, että sepelvaltimon virtausprofiilin mittaaminen levossa Dopplerultraäänellä auttaa sepelvaltimoiden TT -kuvauksessa todetun ahtauman vaikeusasteen arvioinnissa ja voi auttaa taudin diagnostiikassa.

Hybridikuvantaminen parantaa ahtauttavan sepelvaltimotaudin diagnostiikkaa verrattuna pelkkään sepelvaltimoiden TT-kuvaukseen. Hybridikuvantaminen on toteutettavissa kliinisessä diagnostiikassa.

AVAINSANAT: sepelvaltimotauti, tietokonetomografia, sepelvaltimoultraääni, positroniemissiotomografia

# Table of Contents

Ab	strac	t	4
Tiiv	vistel	mä	5
Abl	brevi	ations	8
Lis	t of C	Driginal Publications	9
1	Intro	oduction	10
2	<b>Revi</b> 2.1 2.2 2.3 2.4 2.5 2.6	iew of Literature Coronary artery disease. Diagnosis of coronary artery disease Electrocardiogram exercise testing Computed tomography angiography Invasive coronary angiography 2.5.1 Invasive fractional flow reserve Functional tests of myocardial ischemia 2.6.1 Single-photon emission computed tomography (SPECT) 2.6.2 Positron emission tomography perfusion imaging	12 13 14 15 16 16 17
3	2.7 <b>Aim</b> s	2.6.2 Positron emission tomography perfusion imaging 2.6.3 Stress echocardiography 2.6.4 Coronary ultrasound Hybrid imaging	20 21 22
4	<b>Mate</b> 4.1 4.2 4.3	erials and Methods Study design. Subjects. 4.2.1 Study I. 4.2.2 Study II. 4.2.3 Study III. Methods. 4.3.1 Imaging protocols 4.3.1.1 CT imaging. 4.3.1.2 PET imaging. 4.3.1.3 TTDE imaging. 4.3.1.4 Invasive angiography and FFR. 4.3.2 Data analysis 4.3.2.1 CT analysis	25 25 26 27 27 27 27 27 27 28 29 31

			4.3.2.2	PET analysis TTDE analysis	.31 32
			4.3.2.4	ICA analysis	.32
		4.3.3		al methods	
			4.3.3.1	Study I	.32
			4.3.3.2		.33
			4.3.3.3	Studý III	.33
5		ults			34
	5.1	Cardia	ic positro	n emission tomography/ computed	
		tomog	raphy im	aging accurately detects anatomically and	
		functio	nally sigi	nificant coronary artery disease (Study I)	34
				haracteristics	
		5.1.2		ography	34
		5.1.3	PEIPEI	fusion Imaging	35
	5.2	5.1.4 Comp	Hybrid II	maging bsolute flow vs myocardial flow reserve in	30
	5.Z	Compa	aning of a		20
		5 2 1	Throcho	) (Study II) Id values of absolute MBF and MFR for	39
		J.Z. I	detection	n of stenosis	30
		5.2.2	Compar	ison of diagnostic accuracy	40
			Effect of	beta-blocker therapy	41
	5.3	Restin	d corona	ry flow velocity in the functional evaluation of	
	0.0	corona	arv arterv	ry flow velocity in the functional evaluation of stenosis (Study III)	42
		5.3.1	Patients		42
		5.3.2	Invasive	coronary angiography (ICA)	42
		5.3.3	Feasibili	tv of TTDE	43
		5.3.4	Sequent	ty of TTĎE tial computed tomography angiography and	
			transtho	racic Doppler echocardiography vs. computed	
			tomogra	phy anglography alone	44
6	Disc	ussior	າ		47
	6.1	Studie	s I, II and	± III	47
	6.2	Limitat	tion of the	e studies	50
	6.3	Clinica	ıl implem	entation	51
7	Con	clusio	ns		52
Ack	know	ledgen	nents		53
References					
Ori	ginal	Public	ations.		67

# Abbreviations

	- • • •
BMI	Body mass index
CAD	Coronary artery disease
CHF	Congestive heart failure
CTA	Computed tomography angiography
DM	Diabetes mellitus
FFR	Fractional flow reserve
HR	Heart rate
ICA	Invasive coronary angiography
i.v.	Intravenous
LAD	Left anterior descending artery
LCX	Left circumflex artery
LM	Left main artery
LV	Left ventricle
MI	Myocardial infarction
MBF	Myocardial blood flow
MFR	Myocardial flow reserve
NPV	Negative predictive value
PET	Positron emission tomography
PPV	Positive predictive value
PET/CT	Hybrid positron emission tomography and computed tomography
RCA	Right coronary artery
SCAD	Stable coronary artery disease
SPECT	Single-photon emission computed tomography
TTDE	Transthoracic Doppler echocardiography

# List of Original Publications

This dissertation is based on the following original publications, which are referenced in the text by the corresponding Roman numerals, I-III.

- Kajander S, Joutsiniemi E, Saraste M, Pietilä M, Ukkonen H, Saraste A, Sipilä HT, Teräs M, Mäki M, Airaksinen J, Hartiala J, Knuuti J. Cardiac positron emission tomography/computed tomography imaging accurately detects anatomically and functionally significant coronary artery disease. *Circulation.* 2010 Aug 10; 122(6):603–13. doi: 10.1161/CIRCULATIONAHA.109.915009. Epub 2010 Jul 26.
- II Joutsiniemi E, Saraste A, Pietilä M, Mäki M, Kajander S, Ukkonen H, Airaksinen J, Knuuti J. Absolute flow or myocardial flow reserve for the detection of significant coronary artery disease? Eur Heart J Cardiovasc Imaging. 2014 Jun; 15(6):659–65. doi:10.1093/ehjci/jet274. Epub 2014 Jan 9.
- III Joutsiniemi E, Saraste A, Pietilä M, Ukkonen H, Kajander S, Mäki M, Koskenvuo J, Airaksinen J, Hartiala J, Saraste M, Knuuti J. Resting coronary flow velocity in the functional evaluation of coronary artery stenosis: study on sequential use of computed tomography angiography and transthoracic Doppler echocardiography. Eur Heart J Cardiovasc Imaging. 2012 Jan; 13(1):79–85. doi: 10.1093/ejechocard/jer153. Epub 2011 Aug 30.

These articles have been reproduced with the kind permission of their copyright holders.

# 1 Introduction

Coronary artery disease (CAD) is one of the leading causes of morbidity and mortality in Western countries (GBD 2016 Causes of Death Collaborators). Assessment of symptoms and risk factors of cardiovascular disease are important in evaluation of the likelihood of obstructive CAD (Diamond and Forrester, 1979; Pryor et al., 1983). However, accurate diagnostic tools for CAD detection are needed to efficiently target therapies of CAD. Over 70 years ago (1942), Arthur M. Master developed an exercise electrocardiography (ECG) test for medical use to recognize obstructive CAD (Wener et al., 1953). Since then, the CAD diagnosis has been mainly based on clinical history, a positive exercise ECG test and an invasive coronary angiography (ICA). Non-invasive diagnostic CAD tests that are based on imaging have developed fast recently. The first rotating gamma camera was invented in 1977, which permitted detection of flow-limiting CAD by myocardial perfusion imaging with single-photon emission computed tomography (SPECT) (Hutton, 2014). The milestone of cardiac computed tomography imaging was the introduction of single-slice helical CT systems into clinical practice in 1996, when the ability to image the heart was dramatically improved. The shorter gantry rotation time led to better image quality and the use of ECG gating further improved the image quality by targeting the imaging in mid-diastolic phase when the cardiac movement is minimal (Hurlock et al., 2009).

The first successful clinical coronary artery bypass grafting (CABG) was made by a team led by Robert H. Goetz in the United States on May 2, 1960, to a 38-year-old man with obstructive CAD (Goetz *et al.*, 1961). Andreas Gruentzig performed the first successful percutaneous transluminal coronary angioplasty (PTCA; at present percutaneous coronary intervention (PCI)) in Zürich on September 16, 1977. The procedure was performed to a symptomatic patient after a positive exercise test with favourable long-term follow-up results (Gruentzig, 1978; Gruentzig *et al.*, 1987; *King 3<sup>rd</sup> and Schlumpf, 1993*). Revascularization by either PCI or CABG has proven effective in improving CAD symptoms and they also provide prognostic benefit in some patient subgroups (Montalescot *et al*, 2013).

Recent studies demonstrate that the benefits of PCI are limited to the treatment of flow-limiting stenoses (Pijls *et al.*, 2007; Tonino *et al.*, 2010; Windecker *et al.*, 2014; Mancini *et al.*, 2014). These findings have generated a need for better non-invasive

tools to assess the hemodynamic significance of stenoses detected in coronary arteries (Tonino *et al.*, 2009; Tavakol *et al.*, 2012).

Modern multidetector computer tomography equipment has emerged in the diagnostic field of cardiac imaging. It is possible to visualize coronary arteries and atherosclerotic lesions by coronary CT angiography (CTA) and reliably exclude obstructive CAD. However, CTA has only limited diagnostic value when estimating the hemodynamic significance of stenosis (Gibbons 2008). Therefore, there is a need for additional imaging techniques to discriminate between flow-limiting and non-flow-limiting stenoses. It has been pointed out since the 1980s that myocardial perfusion can be evaluated by positron emission tomography (PET) (Hack *et al.*, 1980; Bergmann *et al.*, 1984). Myocardial ischemia is visualized in perfusion imaging by reduced tracer uptake during stress, compared to the uptake at rest. When CT and PET technology improved to the current state, it became possible to combine the CT and either PET or SPECT as hybrid scanners and to perform both scans consecutively.

The usefulness of Doppler ultrasound for detection of flow-limiting coronary artery stenosis was demonstrated nearly 20 years ago (Hozumi *et al.*, 2001; Higashiue *et al.*, 2001). This method has rarely been used in clinical practice because of the need for special skills and its limited ability to visualize the right coronary artery (RCA) and the left circumflex artery (LCX) due to their anatomic course (Saraste *et al.*, 2005).

In spite of this progress there is a clinical need to develop better noninvasive diagnostic tools to diagnose CAD. Hybrid imaging combining visualization of coronary anatomy and evaluation of functional consequenses of coronary stenoses is a very promising concept in addressing this need. In our study, we have evaluated combined coronary CTA and either PET perfusion imaging or coronary ultrasound to detect hemodynamically significant CAD. In order to apply these methods in clinical decision making information on their feasibility and diagnostic performance is needed.

# 2 Review of Literature

### 2.1 Coronary artery disease

Coronary artery disease (CAD) is caused by atherosclerosis of the coronary arteries. It is usually a slowly developing process, starting in adolescence and continuing throughout one's lifetime. In the beginning, macrophages at the inner wall of the artery (intima) collect LDL-cholesterol, causing atherosclerotic plaque formation at a rate that depends on an individual's risk factor levels (Kovanen, 2016). Symptomatic CAD develops when an atherosclerotic plaque leads to a narrowing of a coronary artery (stenosis) and to reduced blood flow to the myocardium, causing an imbalance between the delivery and need for oxygen (ischemia) and nutrients. Myocardial ischemia causes the symptoms of CAD. The main symptom is discomfort or pain in the chest (angina pectoris). In some patients, ischemia can also be caused by spasm of a normal or atherosclerotic artery or dysfunction of the small arteries. Ischemia can also present as left ventricular dysfunction caused by prior myocardial necrosis, myocardial stunning or hibernation. These mechanisms may act independently or in combination. When ischemia is provoked by physical or emotional stress, the condition is called stable coronary artery disease (SCAD).

The prevalence of SCAD in population-based studies varies from 4-14%; the variation is mainly caused by age and sex. The prevalence increases with age in both sexes (Montalescot *et al.*, 2013). The most common risk factors linked to the prevalence of SCAD are age, family history, hypertension, hypercholesterolemia, diabetes, obesity, smoking and sedentary lifestyle (Piepoli *et al.*, 2016).

SCAD often appears as a chronic situation in which myocardial ischemia causes typical symptoms (as mentioned above) or heart failure. When rupture of a plaque causes coronary thrombosis and myocardial infarction (MI), the symptoms start or progress rapidly, and the situation is then called acute coronary syndrome (ACS). The term ACS is used to describe a broad spectrum of clinical conditions, from unstable angina pectoris to ST-segment elevation MI in ECG, which are all due to a continuum of myocardial ischemia. MI is defined as evidence of myocardial necrosis in a clinical setting consistent with acute myocardial ischemia and detection of changes in cardiac biomarker levels (e.g., cardiac troponin (cTn)); and with 1) symptoms of ischemia, 2) new ECG changes (ST-T, new LBBB, Q-waves), 3) imaging finding of new loss of myocardium or wall motion abnormality or 4) identification of intracoronary thrombus (Thygesen *et al.*, 2012). The prognosis of CAD is highly variable, depending on risk factors, and it is very important to identify patients who benefit from aggressive preventive therapy and interventions, and, conversely, patients with a good prognosis. The reliable detection of ischemia has an important role in the evaluation of prognosis.

### 2.2 Diagnosis of coronary artery disease

Diagnosing SCAD is often a complex task that involves not only clinical evaluation of symptoms and risk factors but also diagnostic tests demonstrating either myocardial ischemia or coronary stenosis (Montalescot, 2013).

Clinical history is the cornerstone of the diagnosis. Risk factors alone provide a reasonable estimate on the probability of SCAD, but the nature of symptoms is more important. Discomfort of the chest can be evaluated by four characteristics: location, character, duration and relation to exertion. Myocardial ischemia usually causes discomfort in the chest, but it may be felt between epigastrium to jaw and radiate to back or arm. Typical ischemic pain is dull, often described as pressure or tightness, and it will not last over 10 minutes in the majority of cases. Chest pain caused by SCAD is typically related to exercise or emotional stress, and relieved at rest or by administration of sublingual nitrate. This classic symptom is called angina pectoris (Diamond, 1983; Fox *et al.* 2006).

Because chest pain is a very common symptom, clinical prediction models have been developed to estimate the probability of obstructive CAD. As early as 1979, Diamond and Forrester showed the importance of age, sex and symptoms in predicting obstructive CAD (Diamond and Forrester, 1979). In 1983 Pryor and his colleagues added risk-factors (smoking, hyperlipidemia, hypertension, diabetes and family history) to the earlier Diamond-Forrester-model and developed a better model to predict likelihood for CAD, called the Duke Clinical Score (DCS) (Pryor *et al.*, 1983). Current clinical guidelines recommend the use of pretest probability (PTP) estimates based on age, gender and type of chest pain that were updated with the prevalence of CAD in a more recent population than the original Diamond and Forrester model (Montalescot 2013, Genders 2011). This update and more recent studies indicate that the prevalence of CAD has decreased over time (Cheng 2011). Recent studies also indicate that information on coronary calcium can refine estimates of pretest probability (Genders, 2012).

If diagnosis of CAD remains uncertain after clinical evaluation, objective findings of stenosis or myocardial ischemia are needed to verify the diagnosis. Non-invasive diagnostic tests perform best when PTP is between 15-85%, i.e., from low-intermediate to high-intermediate. In current clinical practice guidelines exercise ECG or functional imaging tests detecting myocardial ischemia are recommended as the first line test in patients with a PTP of 15-85%. Coronary CTA can be considered

as an alternative to these in patients with a PTP of 15–50%. Coronary CTA has a high negative predictive value and can be used to exclude obstructive CAD. If the symptoms are non-cardiac and PTP is < 15%, other causes of chest pain than CAD, such as gastrointestinal, musculoskeletal or pulmonary causes should be considered. Conversely, if the PTP is > 85%, the CAD diagnosis can be made clinically, and further testing will not improve accuracy; however, diagnostic tests are recommended for risk stratification purposes. Proceeding directly to ICA is a reasonable option if symptoms do not respond to medical therapy or if non-invasive tests indicate a high risk of adverse cardiac events (Montalescot et al., 2013). ICA may also be an option if non-invasive test are inconclusive. Taken together, noninvasive tests are recommended in patients an intermediate PTP of flow-limiting CAD. The detection of ischemia in non-invasive tests is based on ECG chances, abnormal perfusion or myocardial function during stress. Perfusion imaging techniques are described in section 2.6. Anatomic testing with CTA is also an option, especially when PTP is low-intermediate (15-50%). Depending on the PTP estimate, risk factors, symptoms, other findings, and availability, a test that performs best is individually chosen.

# 2.3 Electrocardiogram exercise testing

Using 12-lead ECG monitoring (exercise ECG) in patients with suspected SCAD and a moderate PTP bicycle exercise testing is a useful option because of its simplicity and availability. In addition to the diagnosis, the stress test also provides prognostic information. During the stress test, the clinician can evaluate symptoms of the patients, blood pressure response, physical state and heart rate response, which are useful information in clinical decision-making.

Acquiring the best diagnostic information from an exercise ECG means that it must be symptom- and sign-limiting and without influence of an anti-ischemic drug. The main diagnostic abnormality is a form of horizontal or down-sloping ST-segment depression in one or more ECG-leads. The ST-depression must be  $\geq 0.1$ mV or  $\geq 1$ mm to specify a positive test (and diagnose significant CAD), and a specificity of 85-90% and sensitivity of 45-50% were reported with these values (Froelicher *et al.*, 1998; Morise and Diamond, 1995). Exercise ECG is not diagnostic for CAD in the presence of resting ECG changes that preclude evaluation of ischemia, such as left bundle branch block (LBBB), Wolf-Parkinson-White syndrome (WPW) or ventricular paced rhythm. In addition, false positive results are more common in the presence of left ventricular hypertrophy, atrial fibrillation, electrolyte disorders, digitalis use and in patients with intraventricular conduction abnormalities other than LBBB (Pradhan *et al.*, 2012). The exercise testing is also less sensitive and specific in women for unknown reasons (Morise and Diamont, 1995; Okin and Kligfield, 1995).

## 2.4 Computed tomography angiography

The first clinical studies with computed tomography angiography (CTA) imaging were performed almost 40 years ago (Guthaner et al., 1979). With the development of techniques and CT scanners, the CTA has gradually provided increasingly better possibilities to visualize the heart's anatomy, especially coronary arteries. The 64-row multi-detector CT has made it possible to reduce the imaging time and allow imaging of small coronary arteries with very high resolution (< 1mm). The use of a contrast medium allows direct visualization of coronary arteries, and cardiac motion can be stopped for analysis with the use of ECG gating. First clinical studies have already shown that coronary CTA can rule out the presence of CAD reliably (Nieman et al., 2002), but hemodynamically significant CAD was more difficult to detect, and positive predictive value (PPV) has been only moderate (Abdulla et al., 2007; Di Tanna et al., 2008; Mowatt et al., 2008). In 2008 Mowatt and his colleagues published a review article that included 40 studies, 28 of which provided sufficient data for inclusion in the meta-analysis, all using  $\geq$  50% stenosis to define CAD. In that analysis, the sensitivity of coronary CTA for detecting CAD ( $\geq$  50% stenosis by ICA) was 99%, specificity 89%, median PPV across studies was 93% (range 64-100%) and NPV was 100% (range 86-100%). The results were 90%, 97%, 76% (44-93%) and 99% (95-100%), respectively, when analyzing segment based. Sensitivity, specificity, PPV and NPV were 95%, 83%, 64% and 99%, respectively, for detecting  $\geq$  50% stenosis in another prospective, multi-center study (Budoff et al., 2008) in patient-based analysis. This indicates that coronary CTA is an excellent tool to exclude CAD, but it has limited accuracy for analyzing the hemodynamic relevance of stenosis, because angiographic severity is a poor predictor of hemodynamic significance (Gaemperli et al., 2012). A recent meta-analysis confirmed that from non-invasive diagnostic tools, CTA performed best to detect anatomically significant CAD, but functional tests perform better in detecting functionally significant CAD (Knuuti et al., 2018). After introduction of high-end, multi-detector CT scanners, the image resolution has been shown to be sufficient for evaluating even small coronary arteries (diameter < 1,5mm) (Koepfli *et al.*, 2004).

A large study of over 9000 patients proved that CTA alone provides better prognostic information than functional testing in patients who have stable chest pain with low or intermediate risk for obstructive CAD (Hoffmann *et al.*, 2017). Even with new CT scanners, the amount of false positive and false negative results increase when diagnosing patients with a body mass index over 30 kg/m<sup>2</sup>. Patients with a high calcium score (over 400) and heart rate over 70 beats per minute also increase the number of artefacts and remain challenging to diagnose. (Raff *et al.*, 2005; Meijboom *et al.*, 2008, Gueret *et al.*, 2013). In a prospective, multicenter, randomized controlled trial with 4146 patients, Williams *et al.* (2016) compared standard care or standard care plus CTA to guide management of patients with coronary disease. They demonstrated that CTA can be used not only to rule out hemodynamically significant CAD but also to guide management of patients with CAD. Furthermore, the study showed a significantly lower rate of the combined end-point of cardiovascular death or non-fatal myocardial infarction (2.3% vs. 3.9% during 5-year follow-up) in patients who had coronary CTA performed in addition to the routine testing, which consisted predominantly of exercise ECG in that study (Williams 2018).

# 2.5 Invasive coronary angiography

Invasive coronary angiography (ICA) has been regarded as the gold standard of CAD diagnosis. The definition of CAD is when a patient has a symptom caused by CAD with an objective finding of myocardial ischemia and/or flow-limiting coronary artery stenosis. The coronary anatomy and possible coronary stenosis can be visualized using ICA with injection of a contrast media via catheter to a coronary artery. Because of complication risks (i.e., allergic reactions from contrast media or the local anesthesia agent, contrast-induced nephropathy, cholesterol emboli, vascular injury and bleeding at the puncture site, brady- and tachyarrhythmia, MI, cerebrovascular complications, perforation of great vessels and death) (Tavakol *et al.*, 2012), ICA is usually performed after noninvasive testing in patients with suspected SCAD. ICA can be performed without noninvasive testing to verify CAD if a person has low ejection fraction (<50%) and typical angina pectoris, high event risk or other diagnostic methods are not possible (Montalescot *et al.*, 2013).

ICA is also the preferred investigation procedure in situations when a patient has high PPV for CAD and severe symptoms, an acute coronary syndrome (e.g., myocardial infarction with or without ST-elevation) or if a coronary intervention is needed. Bavry *et al.* (2006) and Elgendy and colleagues (2016) have shown that routine invasive strategy improves long-term survival and reduces the risk of ischemic events in non-ST-elevation infarction.

Even if ICA has been regarded as the gold standard, its limitations are similar to CTA's in that it provides only morphological information about the degree of stenosis. Furthermore, because of ICA's risks, a clinical need exists for accurate, noninvasive methods to diagnose hemodynamically significant CAD.

### 2.5.1 Invasive fractional flow reserve

Pijls and colleagues derived and published in 1993 a simple principle called fractional flow reserve (FFR), which is based on the fundamentals of fluid dynamics (Pijls *et al.*, 1993, Pijls *et al.*, 1995). It has become a useful method for aiding decision making on revascularization because of the fact that only part of the angiographic visualized 50% - 90 % stenosis are functionally flow limiting, and outcome studies show the

positive effect of FFR-guided revascularization on clinical outcomes (Pijls *et al.*, 2005; Tonino *et al.*, 2009; Tonino *et al.*, 2010; van Nunen *et al.*, 2015).

FFR is defined as the ratio of distal coronary pressure to aortic pressure during the maximal hyperemic state, and it is independent of changes in hemodynamics, microcirculation and basal flow. The normal FFR is 1, because pressure in a normal coronary artery should equal aortic pressure throughout the artery (Pijls *et al.*, 1993). The FFR  $\leq$  0.80 is considered to best identify a coronary stenosis with hemodynamic significance. When FFR is used together with routine angiography in decision making for coronary stenting, it reduces mortality, rate of myocardial infarction and rate of repeat revascularization compared with standard angiography-guided angioplasty (Tonino *et al.*, 2009; Pijls *et al.*, 2010; van Nunen *et al.*, 2015).

FFR measurement is an excellent tool for estimating the hemodynamic significance of stenosis and is recommended for routine use when considering coronary angioplasty, unless the stenosis is not clearly visually significant (> 90%) or non-significant (< 30%) (Tonino *et al.*, 2010). Thereby, the clinical outcome is also achieved with a lower number of stented arteries and less resource use (Tonino *et al.*, 2010; van Nunen *et al.*, 2015).

# 2.6 Functional tests of myocardial ischemia

Currently, there are various imaging techniques available to detect myocardial ischemia. Ischemia testing with imaging can be done with pharmacologic stress and, therefore, used for patients with diminished tolerance to physical stress. Imaging is also recommended for patients with abnormal resting electrocardiogram, or an intermediate or high probability to CAD (Cremer *et al.*, 2014). When Dehmer *et al.* (2012) analyzed the United State's National Cardiovascular Registry data from January 2010 to June 2011, they noticed that less than half of patients undergoing ICA had had a previous non-invasive diagnostic test of CAD. Over 90% of the patients tested before ICA had undergone a functional test, mostly stress myocardial perfusion imaging (81%). Ten percent had undergone a stress echocardiogram and the rest had an exercise ECG. SPECT and PET perfusion imaging were the most commonly used myocardial perfusion imaging techniques and their advantages and disadvantages are described below.

# 2.6.1 Single-photon emission computed tomography (SPECT)

SPECT myocardial perfusion imaging (MPI) has been widely used for almost 40 years and has proven in many publications to have both diagnostic and prognostic value (Verberne, 2015). The diagnosis of ischemia using SPECT imaging is based on imaging tracer uptake in the myocardium that reflects relative myocardial blood

flow. Myocardial ischemia is visualized by reduced tracer uptake during stress, compared to the uptake in rest. The most commonly used tracers are Technetium-99m based tracers, and they are used with a symptom-limited exercise test; a pharmacological test is an option if the patient is unable to perform the exercise test (Verberne, 2015). A pharmacological stress test uses the vasodilators adenosine or dipyridamole to produce hyperemia of the myocardium to mimic stress perfusion of the myocardium. If adenosine is contraindicated (because of asthmatic bronchospasm), either dobutamine or regadenoson is an alternative stressor. Regadenoson, the selective adenosine A2A receptor agonist, can be dosed as a single bolus and is more specific to the A2A receptor. Therefore, it causes selective coronary vasodilatation with lesser side effects (such as AV-block, angina pectoris, dyspnea, flushing and headache) (Cerqueira, 2006).

Like other imaging techniques, SPECT provides a more sensitive prediction of the presence of CAD than does an exercise ECG alone (Montalescot *et al.*, 2013; Knuuti *et al*, 2018). In 2012 Jaarsma and her colleagues performed a large metaanalysis from 114 SPECT studies that demonstrated the sensitivity of 88% and specificity of 61% in a patient-based analysis. In a vessel-based analysis sensitivity and specificity were 69% and 79%, respectively. SPECT also has disadvantages, and it is recognized that SPECT can underestimate the extent of ischemia, especially in multivessel disease. SPECT protocol also takes much more time than other MPI techniques (up to 4 hours), and attenuation artifacts and GI tracer interferences are common. (Heller *et al.*, 2009)

### 2.6.2 Positron emission tomography perfusion imaging

Positron emission tomography (PET) is based on short-lived positron emitting radionuclides. PET has been used for myocardial imaging for over 40 years (Hack *et al.*, 1980; Bergmann *et al.*, 1984). By the end of the 1980s, the first human studies had been published indicating that PET offers the possibility to measure quantitative myocardial blood flow (Bergmann *et al.*, 1989).

PET myocardial perfusion imaging techniques were developed during the last decade, and its clinical usefulness in CAD detection has been studied extensively (Jaarsma 2012, Knuuti 2018). Its image quality is better when compared to SPECT, its imaging protocol is shorter, and its diagnostic accuracy is higher (Bateman *et al.*, 2006; Heller *et al.*, 2009). A meta-analysis of 19 publications demonstrated that PET has high diagnostic accuracy with 92% sensitivity and 85% specificity (Nandalur *et al.*, 2008). Similar results have been achieved with PET/CT instrumentations with different tracers (Samson *et al.*, 2007). In 2012 Jaarsma *et al.* found, in a meta-analyses of 166 articles of different myocardial perfusion methods, that PET achieved the best diagnostic performance over both SPECT and cardiac magnetic resonance imaging, with a pooled sensitivity of 84% and specificity 81%.

A systematic review summarized the available literature on the prognostic value of PET perfusion imaging (Dorbala, 2013). The prognostic value of PET perfusion imaging has been demonstrated in several single-center studies and a large recent multicenter registry study of PET perfusion imaging (Dorbala, 2012). The prognostic value of PET perfusion imaging is also validated in several unique subsets of patients.

The tracers have differences in myocardial uptake, myocardial extraction fraction, half-life, positron range, production and use in clinical setting. Nowadays there are three commonly used myocardial perfusion tracers in PET imaging: <sup>15</sup>O water, <sup>13</sup>N ammonia and <sup>82</sup>Rubidium. In clinical settings the key differences between the tracers for diagnosing CAD depend on myocardial uptake and extraction fraction. In <sup>15</sup>O water the myocardial tracer does not accumulate in myocardium. Quantitative modeling is possible and interpretation is straightforward, since the uptake is linear dependent on myocardial blood flow; if the tracer uptake is 25% less from normal, the myocardial blood flow is 25% lower than normal region as illustrated in Figure 1 (Knuuti *et al*, 2009; Knuuti and Saraste, 2012; Maddahi and Packard, 2014). PET tracers do not allow imaging in combination with a treadmill exercise test because of short half life. A pharmacological stress is used, instead.

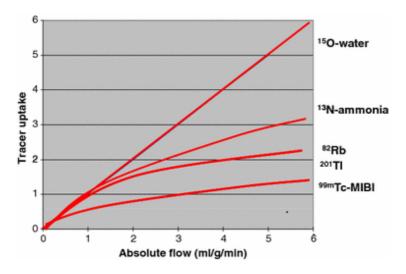

**Figure 1.** Graphical presentation of the relationship between absolute myocardial perfusion and tracer uptake. Reproduced with permission from J Nucl Cardiol. 2009 Jul-Aug;16(4):497–506. doi: 10.1007/s12350-009-9101-1. Epub 2009 Jun 3.

Modern PET scanners have enabled measurements of myocardial perfusion in absolute terms when evaluating patients with suspected CAD (Groves *et al.*, 2009, Knuuti and Saraste, 2012). Reduced myocardial flow reserve (MFR), defined as the ratio of maximal myocardial blood flow (MBF) at stress to basal MBF at rest, is used as a marker of the hemodynamically significant coronary artery stenosis (Uren *et al.*,

1994; DiCarli *et al.*, 1995; Murthy *et al.*, 2011). Later studies have established that MBF alone during vasodilator stress is accurate and sufficient for CAD detection in patients with no previous myocardial infarction (Hajjiri *et al.*, 2009; Danad, 2017). When measuring myocardial blood flow during adenosine induced hyperemia, studies have shown that the MBF value < 2.5 ml/g/min gives the best combination of sensitivity and specificity with diagnosing occlusive CAD (Kajander *et al.*, 2011). Recent studies by Danad *et al.* (2014) indicated that MBF value under 2.3 ml/g/min gives even better accuracy in diagnosing obstructive CAD.

Studies have also shown that quantitative MBF by PET scanner provides prognostic information on CAD and is an independent predictor of major cardiac event and cardiac mortality of patients with known or suspected CAD (Yoshinaga *et al.*, 2006; Herzog *et al.*, 2009; Murthy *et al.*, 2011; Ziadi *et al.*, 2011).

### 2.6.3 Stress echocardiography

Stress echocardiography remains an important tool in functional testing of myocardial ischemia (Sicari *et al.*, 2009). It is an established technique that encompasses two-dimensional echo imaging of wall motion, and also color Doppler imaging, during exercise or pharmacological stress agent infusion. Stress echocardiography provides important information on the structure of heart, global and segmental functions during rest and stress, information about valvular function, pulmonary hypertension, diastolic dysfunction, and hypertrophic myocardial diseases, and it also has prognostic value (Tweet *et al.*, 2015). While conventional exercise ECG has only moderate sensitivity and specificity, the exercise testing with echocardiography gives better diagnostic accuracy and more information about presence and location of myocardial ischemia (Gibbons *et al.*, 1997; Fox *et al.* 2006). Pooled sensitivity and specificity of stress echocardiography are reported as 81% and 86%, respectively (Mieres *et al.*, 2005; Fox *et al.*, 2006).

Physical exercise is (usually) performed via treadmill or bicycle in either supine or upright positions. Pharmacological stress agents can be used if the patient is unable to perform an exercise test. Dobutamine is the most often-used stress agent; dipyridamole or adenosine are less frequently used alternatives. Myocardial ischemia leads to abnormal wall motion during exercise detected in echocardiography. Exercise capacity/tolerance also provides important prognostic information, and it has been reported that the pharmacological stress echocardiography test has lower sensitivity and specificity compared with the use of physical exercise in single- and multivessel CAD, and there appear to be no significant differences between men and women (Mieres *et al.*, 2005). Performing stress echocardiography requires expertise and experience and is more user-dependent than other diagnostic imaging techniques of CAD; the echocardiographic image quality also varies depending on patient characteristics.

### 2.6.4 Coronary ultrasound

The first in vivo description of blood flow disturbance at a site of coronary stenosis by transthoracic Doppler echocardiography (TTDE) and the first transthoracic evaluation of the hemodynamic effects of a coronary artery stenosis in humans were made over 20 years ago (Kenny *et al.*, 1992). The measurements are based in Doppler phenomena arising from the change in the frequency of a sound wave due to a reflector moving towards or away from <u>transducer</u>. All potential ultrasound-windows are used to locate the coronary arteries in a coronary ultrasound study. The normal coronary flow velocity is lower than intracardiac blood flow velocities, and the color Doppler flow mapping scale must be adjusted between 9 cm/s to 24 cm/s to visualize the coronary blood flow in diastole (Hozumi *et al.*, 1998).

A flow-limiting coronary artery stenosis causes local acceleration and turbulence of the flow at the site of stenosis and is detectable by TTDE (Kenny *et al.*, 1992). It is possible to measure myocardial flow velocity reserve (CFVR, i.e., the ratio between rest and maximal coronary flow velocity during vasodilator-induced hyperemia) in the distal coronary artery (Hozumi *et al.*, 2001; Matsumura *et al.*, 2003). The CFVR < 2.0 implies that stenosis is hemodynamically significant and flow limiting (Kern *et al.*, 2006). Other methods include measurement of flow velocity at the site of stenosis and compare it with non-accelerated, pre-stenosis values when evaluating suspected stenosis in the coronary artery. Maximal-to-pre-stenosis ratio (M/P) over 2.0 to 2.2 has been shown as a cut-off value for over 50% stenosis, as diagnosed by quantitative coronary angiography (Holte *et al.*, 2015).

Previous studies have reported the usefulness of coronary ultrasound for stenosis detection in the LAD (Hozumi *et al.* 1998; Hozumi *et al.*, 2001; Higashiue *et al.*, 2001) and also good sensitivity (74-86%) and specificity (92-96%) (Hozumi *et al.*, 2001; Caiati *et al.*, 2009; Holte *et al.*, 2015). Both feasibility and the number of correctly diagnosed stenosis have been lower, (34-63%) and (37-40%), respectively, in the RCA and LCX (Saraste *et al.*, 2005; Holte *et al.*, 2015).

The major limitation of TTDE for routine use when imaging coronary stenosis is its poor diagnostic accuracy with RCA and LCX because of their anatomic course and variations (Saraste *et al.*, 2005). The key is to use all possible standard and non-standard windows and views to visualize RCA and LCX. Specific skills and expert knowledge of coronary anatomy and imaging is needed, which limits the usefulness of TTDE in daily clinical work. The usefulness of detecting stenosis in the LAD is commonly reported (Hozumi *et al.*, 2001; Holte *et al.*, 2015). Its other limitation is the variance in angle between coronary blood flow and Doppler beam, leading to errors in flow velocity measurements. Similarly, filling pressure, hypertrophy and regional contractility may affect the results (Holte *et al.*, 2015). Numerous reports have been published on the good feasibility and diagnostic technique for the flow limiting stenosis in LAD (Kenny *et al.*, 1992; Hozumi *et al.*, 1998, Krzanowski *et al.*, 2000; Saraste *et al.*, 2000). The success rate for analyzing LCX and

RCA has been limited because of anatomic obstacles (Krzanowski *et al.*, 2003; Saraste *et al.*, 2005; Vegsundvåg *et al.*, 2009). CTA combined with coronary ultrasound has also led to better PPV with finding of hemodynamically significant coronary/intra-coronal plaque (Pizzuto *et al.*, 2009).

# 2.7 Hybrid imaging

The term hybrid imaging means the combination of information obtained with different imaging techniques into a single study (Gaemperli *et al.*, 2012). Coronary CTA gives an estimate of the degree of atherosclerotic burden and can rule out hemodynamically significant coronary artery disease, although it fails to determine the functional significance of coronary stenosis. Coronary CTA was combined with SPECT in 2007 to allow better evaluation of the spatial relationship between coronary stenosis and perfusion defects. Hybrid SPECT/CT yielded sensitivity, specificity, NPV, PPV and accuracy for the detection of any myocardial perfusion defect by patient (75%, 90%, 93%, 68% and 87%, respectively) (Gaemperli *et al.*, 2007). The major limitation of SPECT is that it only allows measurement of relative perfusion and, in that case, it is vulnerable to the balanced impairment of perfusion in 3-vessel disease, small vessel disease or in other myocardial diseases with a lack of myocardial perfusion.

PET/CT hybrid scanners allow visualization of the coronary stenosis and quantification of myocardial perfusion in absolute terms. This improves the diagnostic accuracy in cases with balanced reduction of perfusion. Studies using PET/CT hybrid imaging have shown promising results in the detection of functionally significant CAD, improving the PPV of coronary CT scanners without worsening the NPV (Namdar *et al.*, 2005). Similarly, in a recently published head-to-head comparison, quantitative PET perfusion imaging showed the best diagnostic accuracy with FFR-defined stenosis (sensitivity 87% and specificity 84%) compared with SPECT/CT, and quantification was particularly useful in patients with multivessel disease (Danad *et al.*, 2017). Reduced myocardial perfusion in PET has prognostic value and is a significant predictor of cardiac death and myocardial infarction (Ziadi *et al.*, 2011; Dorbala *et al.*, 2013, Maaniitty *et al.*, 2017).

The integration of PET and CT has made it feasible to assess coronary anatomy and perfusion in the same session and has made the diagnosis of significant CAD faster, more accurate and patient friendly. The quality of scanners has improved leading to better accuracy and PPV compared with CTA alone.

Modern hybrid PET/CT scanners offer superb diagnostic tools for evaluating symptomatic patients with suspected CAD. Single measurement of absolute MBF is a valid method to diagnose hemodynamically significant coronary artery stenosis and allows a shorter imaging protocol and lower radiation dose than measurement of MFR. The meta-analysis from 2015 showed that stress myocardial perfusion

imaging with CT/PET can accurately rule out hemodynamically significant CAD and act as a gatekeeper for PCI (Takx *et al.*, 2015).

With modern TTDE devices, it has been able to visualize the coronary artery stenosis for over 20 years (Kenny *et al.*, 1992; Saraste *et al.*, 2000). Despite better devices and better image quality, the use of TTDE for coronary flow imaging, as well as the combination of coronary ultrasound with CT, is a less common method for diagnosing significant CAD. In hybrid imaging of TTDE/CT, CTA shows the anatomic changes and stenosis of coronary arteries; when combined with TTDE of coronary arteries, it is able to assess the functional significance of each stenosis. Therefore, the hybrid imaging of TTDE/CT results in better PPV when compared with CTA alone (Pizzuto *et al.*, 2009).

 Table 1. The performance of different tests for anatomically and functionally significant coronary artery disease.

Anatornically significant CAD				
Test	Sensitivity (%), (95% CI)	Specificity (%), (95% CI)	+LR (95% CI)	-LR (95% CI)
Stress ECG	58 (4669)	62 (54–69)	1.53 (1.21–1.94)	0.68 (0.49-0.93)
Stress echo	85 (80–89)	82 (72–89)	4.67 (2.95–7.41)	0.18 (0.13-0.25)
CCTA	97 (93–99)	78 (67–86)	4.44 (2.64–7.45)	0.04 (0.01-0.09)
SPECT	87 (83–90)	70 (63–76)	2.88 (2.33–3.56)	0.19 (0.15-0.24)
PET	90 (78–96)	85 (78–90)	5.87 (3.40–10.15)	0.12 (0.05-0.29)
Stress CMR	90 (83–94)	80 (69–88)	4.54 (2.37-8.72)	0.13 (0.07-0.24)

#### Anatomically significant CAD

#### Functionally significant CAD

Test	Sensitivity (%), (95% CI)	Specificity (%), (95% Cl)	+LR (95% CI)	−LR (95% CI)
ICA	68 (60–75)	73 (55–86)	2.49 (1.47–4.21)	0.44 (0.36–0.54)
CCTA SPECT PET Stress CMR	93 (89–96) 73 (62–82) 89 (82–93) 89 (85–92)	53 (37–68) 83 (71–90) 85 (81–88) 87 (83–91)	1.97 (1.28–3.03) 4.21 (2.62–6.76) 6.04 (4.29–8.51) 7.10 (5.07–9.95)	0.13 (0.06–0.25) 0.33 (0.24–0.46) 0.13 (0.08–0.22) 0.13 (0.09–0.18)

(+LR = positive likelihood ratio, -LR = negative likelihood ratio, CI = confidence interval, CCTA = coronary computed tomography angiography, CMR = cardiac magnetic resonance) Referenced from *Eur Heart J. 2018 Sep 14*;39(35):3322-30. *doi: 10.1093/eurheartj/ehy267* 

# 3 Aims of the Study

The purpose of the study was to investigate hybrid imaging methods in the diagnosis of stable CAD in symptomatic patients with intermediate (30-70%) pretest likelihood of CAD.

The detailed aims were as follows:

- 1. To study the feasibility of hybrid PET/CT in the detection of obstructive CAD (Study I)
- 2. To compare the accuracy of quantified myocardial flow reserve and absolute stress myocardial blood flow alone in the diagnosis of obstructive CAD (Study II)
- 3. To study the feasibility and accuracy of sequential CTA and TTDE in the detection of hemodynamically significant CAD (Study III)

# 4 Materials and Methods

### 4.1 Study design

The study comprises three substudies (I–III) that were performed during 2007 – 2013. The aim of these studies was to investigate the accuracy and feasibility of hybrid imaging methods in patients with an intermediate pretest likelihood of CAD.

Study I studied the feasibility and accuracy of hybrid PET/CT imaging to detect CAD in a symptomatic patient population. Study II compared absolute stress perfusion alone to perfusion reserve for detecting hemodynamically significant CAD. Study III evaluated the feasibility of sequential use of CTA and TTDE for a combined anatomic and functional evaluation of coronary stenosis; the combination of CTA/TTDE was compared with CTA alone.

### 4.2 Subjects

#### 4.2.1 Study I

The study population comprised 107 subjects with an intermediate pretest likelihood of CAD based on age, sex, symptoms and their exercise test results (Table 2). The exclusion criteria were atrial fibrillation, heart failure, severe renal dysfunction, unstable asthma, iodine allergy, second or third degree AV-block, unstable angina pectoris or pregnancy. Patients with a clinical history of myocardial infarction or angiographically proven CAD were ineligible. All patients went PET-CTA using a 64-slice scanner with quantitative PET (<sup>15</sup>O-water) and CT angiography. In Study I, the PET/CT results were compared with invasive angiography and FFR measurement when appropriate.

Gender (M/F)	64/43
Mean age (Y)	63.6 ± 7.0 (range, 49–80)
Weight (kg)	77.9 ± 17.8 (range, 50–113)
BMI	26.6 ± 3.9 (range, 18.4–39.1)
Risk factors for CAD	#positive
Family history	48 (45%)
Diabetes	15 (14%)
Hypertension	44 (41%)
Hypercholesterolemia	54 (50%)
Smoking or ex-smoking	28 (26%)
Exercise test	90 (84%)
Medication	
Statins	54 (50%)
Beta blockers	64 (60%)
Aspirin	78 (73%)
Long acting nitrates	10 (9%)

Table 2. Patient characteristics (Study I, n=107)

(Reproduced with permission from *Circulation.* 2010 Aug 10;122(6):603–13. doi: 10.1161/CIRCULATIONAHA.109.915009. Epub 2010 Jul 26)

### 4.2.2 Study II

In Study II, the study population was the same as in Studies I and III, but the complete PET images of three patients were unavailable and the patients were excluded. Thus, the final study population comprised 104 patients, whose characteristics are shown in Table 3.

Gender (male/female)	64/40
Age (years)	64 (50–80)
Weight (kg)	78 (50–116)
Body mass index	26.6 (18.0–39.1)
Risk factors:	
Family history of CAD	42 (40.4%)
Diabetes	13 (13.0%)
Impaired glucose tolerance	9 (8.7%)
Hypertension	39 (37.5%)
Hypercholesterolemia	53 (51.0%)
Current or previous smoker	24 (23.1%)
Medication:	
Statin	49 (48.5%)
Beta blocker	56 (53.8%)
Aspirin	70 (67.3%)
Long acting nitrate	7 (6.7%)

Table 3. Characteristics of study patients (Study II, n=104)

(Reproduced with permission from *Eur Heart J Cardiovasc Imaging. 2014 Jun;15(6):659–65. doi:* 10.1093/ehjci/jet274. Epub 2014 Jan 9.)

### 4.2.3 Study III

As part of a study I, we prospectively enrolled 107 patients with chest pain and 30–70% pretest likelihood of CAD based on age, symptoms, sex, and the exercise test result. Exclusion criteria were the same as in Study I. Six patients were excluded from the study because of failure to perform TTDE prior to invasive coronary angiography. Table 4 summarizes the characteristics of the final study population comprising 101 patients.

Gender (male/female)	60/41
Age (years)	64 (50–80)
Weight (kg)	78 (50–116)
Body mass index	26.6 (18.0–39.1)
Risk factors:	
Family history of CAD	43 (42.6%)
Diabetes	14 (13.9%)
Impaired glucose tolerance	9 (8.9%)
Hypertension	40 (39.6%)
Hypercholesterolemia	56 (55.5%)
Current or previous smoker	26 (25.7%)
Medication:	
Statin	49 (48.5%)
Beta blocker	58 (57.4%)
Aspirin	72 (71.3%)
Long acting nitrate	8 (7.9%)

 Table 4. Characteristics of study III patients. Reproduced with permission from Eur Heart J

 Cardiovasc Imaging. 2012 Jan; 13(1):79–85. doi: 10.1093/ejechocard/jer153. Epub 2011 Aug 30).

# 4.3 Methods

### 4.3.1 Imaging protocols

### 4.3.1.1 CT imaging

Figure 2 demonstrates the imaging protocol in all studies (I-III). All patients were scanned with a 64-row PET/CT scanner (GE Discovery VCT, General Electric Medical Systems, WI, USA). If not contraindicated, 0-30 mg intravenous metoprolol was administered before the scan to reach the target heart rate (HR) of <60/min. 800  $\mu$ g of sublingual nitrate was given prior to the scan. An iodinated contrast infusion (60-80 ml of 400 mg I/ml iomeprolol at 4-4.5 ml/s) was followed by a saline flush. The collimation was 64x0.625 mm, gantry rotation time 350 ms, tube current 600-750 mAs and voltage 100-120 kV, depending on patient size. Prospectively gated acquisition was applied whenever possible (86/107 patients) to reduce the radiation

dose. ECG-based tube current modulation was utilized to decrease the dose when the retrospectively gated mode was used (21 patients).

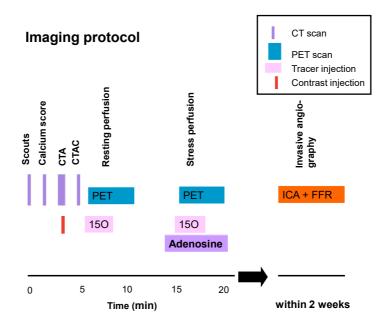

**Figure 2.** The combined PET/CT imaging protocol used in study I and II. (CTAC = CT-based attenuation correction) (Reproduced with permission from *Circulation.2010Aug10;122(6):603–13. doi: 10.1161/CIRCULATIONAHA.109.915009. Epub 2010 Jul 26*).

### 4.3.1.2 PET imaging

In Studies I and II, the rest-stress perfusion cardiac PET was performed immediately after CT angiography with a 64-row PET/CT scanner. Dynamic PET scans at rest and during pharmacologic stress were performed. <sup>15</sup>O-labeled water (900-1100 MBq) was injected (Radiowater Generator, Hidex Oy, Turku, Finland) as an intravenous bolus over 15s at an infusion rate of 10 ml/min. A dynamic acquisition of 4 min 40 s was performed (14x5 s, 3x10 s, 3x20 s and 4x30 s). A stress scan was performed during adenosine-induced hyperaemia after a 10 min decay of the <sup>15</sup>O radioactivity. Adenosine was started two minutes before the scan start and infused to the end of the scan at 140µg/kg body weight/min. Alignment of PET images and CT images used for attenuation correction was instantly adjusted and confirmed visually for all rest and stress studies after imaging. Images were reconstructed using 2D OSEM algorithm.

#### 4.3.1.3 TTDE imaging

Study III evaluated coronary artery segments with >20% stenosis in CTA using TTDE by cardiologists who were blinded to the severity of stenosis in CTA in a separate imaging session using Acuson Sequoia C512 ultrasound unit (Siemens Acuson, Mountain View, CA, USA) equipped with a standard 3.5-MHz transducer (3V2c). The expected anatomic course of the coronary artery segments of interest was studied using color Doppler mapping and all possible standard and nonstandard windows and views as previously described. The velocity scale of color Doppler was actively changed, but it was initially set to 0.24 m/s. The color box size was reduced to maintain the high frame rate. The left main coronary artery (LM) and proximal LAD were studied from the left parasternal short- and long-axis views focusing on the area adjacent to the sinus Valsalva (Figure 2). The origin of the first septal branch of the LAD marking the border between the proximal and the middle segments of the LAD could be visualized in most patients. The left parasternal windows, at varying levels using modified short- and long-axis views focusing on the anterior interventricular groove (LAD) or atrioventricular groove (LCX) were used to visualize the middle and the distal LAD as well as the proximal LCX. The more distal parts of the LCX were studied using the apical long-axis view, focusing on the lateral mitral ring, and the four-chamber view, focusing on the inferior mitral ring. The ostium and the proximal RCA were seen from the left parasternal short-axis view in the area of the right sinus Valsalva. The part of the RCA passing the anterior surface of the tricuspid ring until the inferior margin of the right ventricle was considered as the proximal RCA, and the proximal and the middle RCA were searched from the right parasternal short- and long-axis views when the patients were lying on their right side, focusing on the anterior and medial tricuspid rings. The subcostal short-axis view, focusing on the medial tricuspid ring on the inferior surface of the heart, was also used. The distal RCA was visualized from the subcostal four- and two-chamber views, focusing on the posterior tricuspid ring. The right posterior descending branch of the RCA was visualized using a modified, apical twodimensional view.

Possible coronary stenosis was identified in the segments of interest as localized color aliasing, indicating accelerated and turbulent flow, as described earlier and illustrated in Figure 3. Accelerated and turbulent flow at the site of stenosis causes a strong signal that facilitates its identification, whereas normal coronary flow is slow and laminar and causes only a weak Doppler signal. To assess severity of coronary stenosis by TTDE, we measured maximal flow velocity by pulsed-wave Doppler at the site of aliasing and prestenotic flow velocity in the nearest proximal, non-aliased point of the vessel to calculate the M/P ratio (Figure 3). Blood flow velocity was measured at the beginning of diastole, using a pulsed-wave Doppler with 2 MHz frequency in an average sample volume of 5 mm. Successive cardiac cycles were analyzed to find average flow velocity. The angle between flow and Doppler beam

was kept as small as possible and used angle correction. In some coronary segments, because of the artery's horizontal course, the angle between ultrasound beam and flow remained  $>60^{\circ}$ . In these segments, stenotic flow velocity was approximated by the appearance of aliasing upon rescaling of the color Doppler Nyqvist limit. A predefined cut-off value was used for the M/P ratio (2.2) for comparison of CTA alone vs. CTA and TTDE (Hozumi *et al.*, 2000), in addition to testing the optimal cut-off value of the M/P ratio to detect significant stenosis in our patients.

Flow in the septal branches of the LAD were also evaluated from left parasternal short-axis views using color Doppler to detect total LAD and RCA occlusions, as described previously (Saraste *et al.*, 2005; Otsuka *et al.*, 2005; Watanabe *et al.*, 2001). Chronic occlusion results in heightened collateral flow through septal branches that causes flow acceleration and makes long, continuous segments of flow signals visible by TTDE. In patients with non-detectable flow in either the LAD or the RCA, reversed heightened flow from right to left in the septal branches of the LAD were considered as a marker of total occlusion in the LAD, whereas heightened Doppler signals in the normal direction were considered as a sign of total occlusion in the RCA.

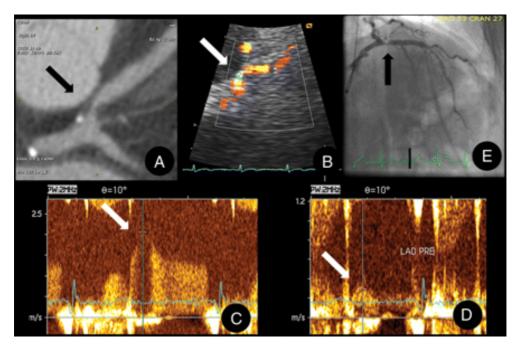

**Figure 3.** Analysis of coronary stenosis by sequential computed tomography angiography and transthoracic Doppler echocardiography.

(A) Computed tomography angiography image of >50% stenosis in the proximal left anterior descending (LAD; arrow). Transthoracic Doppler echocardiography

demonstrates accelerated coronary flow at the site of stenosis seen as local aliasing (arrow) in a modified parasternal short-axis color Doppler image when Nyqvist limit is set to 0.2 m/s (B). Pulsed-wave Doppler recording at the site of aliasing demonstrates maximal diastolic flow velocity of 2.4 m/s (arrow in C), whereas prestenotic flow velocity is 0.24 m/s (arrow in D) resulting in the M/P ratio of 10. Invasive coronary angiography demonstrated significant stenosis causing luminal narrowing of 73% (arrow in E). (Reproduced with permission from *Eur Heart J Cardiovasc Imaging. 2012 Jan;13(1):79-85. doi: 10.1093/ejechocard/jer153. Epub 2011 Aug 30*).

### 4.3.1.4 Invasive angiography and FFR

All coronary angiographies were performed on the Siemens Axiom Artis coronary angiography system (Siemens, Munich, Germany). FFR measurement was performed on stenosis > 30%, when feasible, using ComboMap<sup>\*</sup> pressure/flow instrument and a 0.014-inch BrightWire<sup>\*</sup> pressure guidewires (Volcano Corp., Rancho Cordova, CA, USA). Hemodynamically significant stenosis was detected based on FFR value <0.8 in 14/23 of these vessels. FFR was calculated as the ratio between mean distal pressure and mean aortic pressure; the pressure was measured distally to the lesion during maximal hyperemia induced by 18  $\mu$ g intracoronary boluses of adenosine with simultaneous measurement of aortic pressure through the coronary catheter.

### 4.3.2 Data analysis

### 4.3.2.1 CT analysis

An experienced cardiologist and radiologist analyzed the vessels separately and then in concord on an ADW 4.4 Workstation (General Electric, Milwaukee, WI., USA) blinded to other results and clinical data, using a standard 17 vessel segment system adapted from the original AHA model.

### 4.3.2.2 PET analysis

Studies I and II quantitatively analyzed the PET images using validated Carimas<sup>TM</sup> software; an experienced observer analyzed the images blinded to other results and clinical data as studied earlier (Nesterov *et al.*, 2009). The definition of regions of interest (ROI) in the myocardium and blood pool inside the left ventricular cavity was performed automatically but was usually accompanied by visual confirmation and appropriate manual adjustment. Volume view and reorientation were done manually, but modelling and reporting of results were automatic. The

reproducibility of the analysis has been reported by Nesterov *et al.* (2009). Average MBF values were measured for regions of the RCA, LAD and LCX, using individual known coronary anatomy both at rest and during stress. The 312 region was altogether analyzed. Average MFR was calculated in each region as the ratio of stress-to-rest MBF. The absolute increase was calculated as the absolute difference between stress and rest MBF. Optimal threshold values of MFR, absolute increase of MBF and absolute stress MBF for detecting significant coronary stenosis were defined by ROC analysis. We also tested 2.0 as the predefined cut-off value of MFR (Uren *et al.*, 1994) and 2.4ml/g/min as the predefined cut-off value of absolute stress MBF (Nesterov *et al.*, 2009). Stenosis in the LM coronary artery was considered to affect perfusion in both the LAD and LCX areas.

### 4.3.2.3 TTDE analysis

Coefficient of variation for repeated measurements of the M/P ratio by the same or two independent observers in 10 stenoses varying from 30 to 95% (2, 6 and 2 in the RCA, LAD, LCX, respectively) in four patients were 5 and 6%, respectively.

### 4.3.2.4 ICA analysis

Quantitative analysis of coronary angiograms (QCA) was performed using software with an automated edge detection system (Quantcore, Siemens, Munich, Germany) by an experienced cardiologist blinded to the results of PET, CTA and FFR.

Significant stenosis was defined as luminal diameter narrowing >50% by QCA. Regardless of the degree of narrowing, stenosis with FFR  $\geq$ 0.8 was classified as non-significant when FFR was available.

### 4.3.3 Statistical methods

### 4.3.3.1 Study I

Sensitivity, specificity, PPV, NPV, and accuracy were calculated for each imaging method (CT, PET and PET/CT). An ROC analysis curve was used to reconfirm the best cutoff points of MBF stress in the current population. The McNemar test was performed to compare the accuracy of CT, PET, and PET/CT against the gold standard (i.e., ICA with FFR). A value of P<0.05 was considered statistically significant. Statistical tests were performed with SAS version 9.1 (SAS Institute Inc, Cary, NC).

### 4.3.3.2 Study II

Accuracy, sensitivity, specificity, PPV and NPV were calculated for each imaging method (CT, PET, and PET/CT). A ROC analysis curve was used to reconfirm the best cut-off points of MBF stress, MFR, and the absolute increase of MBF at stress in the current population. Area under the curve (AUC) values were compared using the Chi-square test. McNemar's test was performed to compare the accuracy of stress MBF, increase of MBF and MFR cut-offs <2.0 and <2.5 against the gold standard (i.e., ICA with FFR). The effect of beta-blocker therapy was tested using Fisher's exact test. The analyses were performed both per main vessel and per patient (correctly classified as either with or without significant coronary artery stenosis). A P-value of <0.05 was considered statistically significant. The statistical tests were performed with SAS version 9.1 (SAS Institute Inc, Cary, NC).

### 4.3.3.3 Study III

Continuous variables are expressed as the mean  $\pm$  SD and compared between two groups by independent sample t-test. Receiver operating characteristic (ROC) analysis was used to find the optimal cut-off point of the M/P ratio. Sensitivity, specificity, PPV, NPV, and accuracy were calculated for CTA alone and in combination with focused TTDE (in all lesions that were evaluated by TTDE, stenosis was classified according to TTDE findings) on patient and segment levels. McNemar's test was performed to compare accuracy, sensitivity, and specificity of the strategy of CTA alone and in combination with focused TTDE. A P-value of <0.05 was considered as statistically significant.

# 5 Results

### 5.1 Cardiac positron emission tomography/ computed tomography imaging accurately detects anatomically and functionally significant coronary artery disease (Study I)

#### 5.1.1 Patent characteristics

For the study we enrolled 107 patients without previous myocardial infarction with 30-70% pretest likelihood of CAD.

All patients underwent coronary CTA. Myocardial PET perfusion was successfully made to 104 patients with PET/CT hybrid scanner, and ICA was made within two weeks. The FFR measurements were performed in > 30% stenoses when feasible. When coronary artery was either totally occluded or stenosis was > 90% and FFR was not performed, the clinical information of ICA and quantitative analysis of coronary angiogram (QCA) was considered positive and vessel graded accordingly.

Forty-four patients of 107 (41%) had  $\geq$  50% stenosis in their coronary arteries in ICA, and after FFR, stenosis was graded significant in 40 patients. In 18 patients out of 40, the stenosis was either total occlusion or > 90% stenosis, such that FFR was not performed. Four other patients had intermediate stenosis in which FFR could not be performed due to logistic or technical reasons. Patients without FFR and stenosis  $\geq$  50% by QCA were considered as having a significant stenosis. By the combination of ICA, QCA and FFR, 80 of 428 arteries were significantly stenosed.

#### 5.1.2 CT Angiography

CTA alone had a PPV of 81%, an NPV of 97%, and an accuracy of 90% per patient. In per vessel analyses PPV, NPV and accuracy were 76%, 94%, and 91%, respectively. In most false cases, CT overestimated the degree of stenosis. There were only two patients in whom CAD was missed, but in 10 patients, at least one significantly stenosed coronary artery was not detected. These lesions were evenly distributed into different coronary branches.

#### 5.1.3 PET Perfusion Imaging

Perfusion at rest was normal in all patients. The stress perfusion in patient-based analysis had a PPV, an NPV, and an accuracy of 86%, 97%, and 92%, respectively. The corresponding values in per vessel analysis were 78%, 98%, and 92%. Potentially false-negative PET perfusion results occurred in two patients. They had  $\geq$ 50% stenosis detected at ICA, but FFR could not be performed. Six patients had false-positive PET perfusion; five of them had diffusely reduced myocardial perfusion but no epicardial CAD. A regional perfusion defect was incorrectly diagnosed in one patient. In per vessel analysis, four other patients exhibited at least one perfusion abnormality in a region without significant epicardial CAD.

#### 5.1.4 Hybrid Imaging

Most patients with false-positive CT angiography had normal PET perfusion, which corrects the diagnoses. Four out of five patients with false-positive PET findings had diffusely abnormal perfusion, but no epicardial CAD in CT; these cases were correctly identified in hybrid imaging. In one case, there was diffusely reduced perfusion, but one stenosed vessel. Table 5 shows the characteristics of the five patients with suspected microvascular disease (i.e., those with diffusely reduced perfusion without accompanying epicardial CAD). Furthermore, CTA vessel analysis helped to assign the perfusion zones of the LCX and the RCA, because the dominant vessel is easily distinguished. In combined analysis, only one false-negative and no false-positives were diagnosed. PPV, NPV, and accuracy were 100%, 97%, and 98%, respectively.

Patient	gender	smoker	Body Mass Index	Diabetes	Family history of CAD	PET stress MBF (ml/g/min)	Agatston score
P006	male	no	21.8	no	no	1.7–2.1	117
P010	male	yes	33.1	no	yes	1.2–2.3	6
P077	male	no	19.4	no	yes	1.4–1.8	16
P079	female	no	19.1	no	yes	1.6–2.0	0
P090	male	yes	25.7	no	yes	1.7–1.8	0

Table 5. Patients with diffuse perfusion abnormalities but non-stenotic epicardial coronary arteries

(Reproduced with permission from Circulation. 2010 Aug 10;122(6):603–13. doi: 10.1161/ CIRCULATIONAHA.109.915009. Epub 2010 Jul 26).

PPV, NPV, and accuracy of per vessel analysis were 96%, 99%, and 98%, respectively. In three vessels with intermediate (30% to 70%) stenosis in CTA, hybrid imaging was abnormal but invasive tests identified non-significant lesions. Hybrid imaging suggested non-significant lesions in five other vessels, but ICA showed  $\geq$  50%

stenosis. All of these vessels, however, were classified according to ICA alone because of a lack of FFR. Table 6 summarizes the discrepant findings between hybrid imaging and the gold standard.

Hybrid imaging was more accurate per patient than CTA (P = 0.0039) or PET alone (P = 0.014) and was better in the per vessel analysis (P < 0.0001 and P < 0.0001, correspondingly). Figures 4 and 5 present ROC tables that are in agreement with earlier cutoff values (Nesterov *et al.*, 2009). An MBF value of 2.5 ml/g/min gives the best combination of sensitivity and specificity when analyzed both with and without CTA information. The estimated probability of CAD based on ROC analysis (Figures 6 and 7) demonstrated that practically all regions with MBF < 2.0 ml/g/min were abnormal.

Patient	Vessel	CTA stenosis	PET stress MBF (ml/g/min)	Invasive stenosis (QCA)	
P020	LAD	50–69%	3.1 (normal)	55 %	Mid LAD intermediate stenosis, no successful FFR
	RCA	50–69%	2.1 (abnormal)	39 %	Two stenoses distally in RCA, no FFR.
P031	RCA	50–69%	2.0 (abnormal)		Severe calcifications in CTA and reduced flow, in ICA intermediate stenosis in mid RCA, no FFR
P033	LAD	>70%	3.0 (normal)	5U_6U%	Proximal and mid LAD intermediate stenoses, no successful FFR
P034	RCA	30–49%	0.8 (abnormal)	31_/10%	Long but mild wall irregularities in distal RCA, no successful FFR
P070	LAD	50–69%	3.1 (normal)	50 %	Mid LAD intermediate stenosis, FFR was not successful
P084	RCA	50–69%	1.9 (abnormal)	39%	Distal RCA intermediate stenosis, no FFR

Table 6. Discrepant findings between combined CTA and PET against gold standard

(Reproduced with permission from *Circulation.* 2010 Aug 10;122(6):603–13. doi: 10.1161/CIRCULATIONAHA.109.915009. Epub 2010 Jul 26).

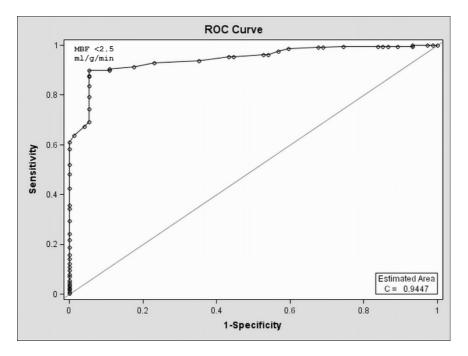

Figure 4. ROC curve of vessel-based PET perfusion against gold standard (ICA + FFR) with cutoff values (without CTA information).

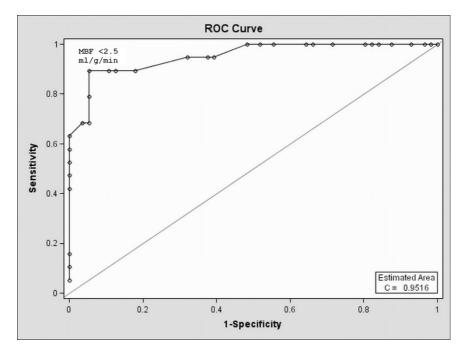

**Figure 5.** ROC curve of PET perfusion against gold standard with cut-off values (with CTA information). (Reproduced with permission from *Circulation*. 2010 Aug 10;122(6):603–13. doi: 10.1161/CIRCULATIONAHA.109.915009. Epub 2010 Jul 26).

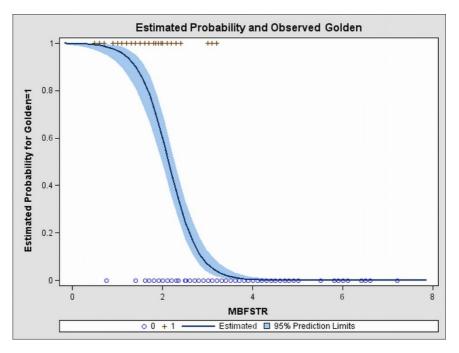

Figure 6. Estimated probability of significant CAD against stress MBF.

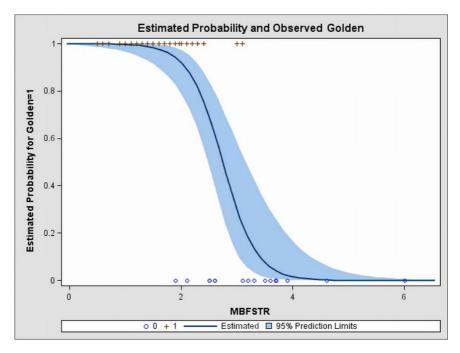

**Figure 7.** Estimated probability of significant CAD against stress MBF (with significant stenosis in CTA). (Reproduced with permission from *Circulation*. 2010 Aug 10;122(6):603–13. doi: 10.1161/CIRCULATIONAHA.109.915009. Epub 2010 Jul 26).

# 5.2 Comparing of absolute flow vs myocardial flow reserve in significant CAD (Study II)

Study II analyzed the original PET perfusion data by comparing myocardial quantitative blood flow (MBF) during adenosine stress to myocardial flow reserve (MFR). Also the absolute increase of MBF from rest to stress was measured and compared with MFR. The effect of beta-blocker therapy was also considered in its own analysis.

## 5.2.1 Threshold values of absolute MBF and MFR for detection of stenosis

In the analysis the average rest MBF was comparable in the myocardial regions subtended by significantly stenosed coronary arteries and non-stenosed arteries  $(0.96 \pm 0.27 \text{ vs. } 1.0 \pm 0.25 \text{ mL/g/min}, \text{P} = 0.04)$ , but absolute MBF during adenosine stress was significantly lower in the regions subtended by significantly stenosed coronary arteries  $(1.77 \pm 0.59 \text{ vs. } 3.53 \pm 1.0 \text{ mL/g/min}, \text{P} < 0.0001)$ . The absolute increase of MBF was significantly lower in the stenosed regions than in non-stenosed regions  $(0.81 \pm 0.59 \text{ vs. } 2.49 \pm 0.95 \text{ mL/g/min}, \text{P} < 0.0001)$ . Thus, average MFR was lower in the presence of hemodynamically significant stenosis than in the absence of stenosis  $(1.94 \pm 0.79 \text{ vs. } 3.5 \pm 1.0, \text{P} < 0.001)$ . Figure 8 shows example polar maps of absolute MBF at rest and stress in a patient with significant coronary stenosis.

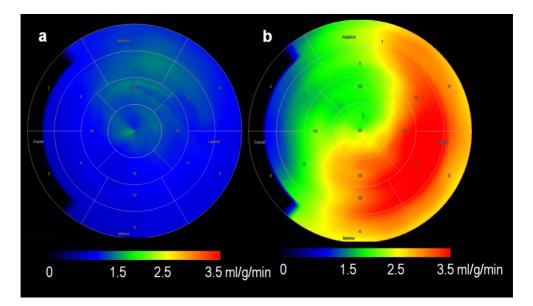

**Figure 8.** Examples of polar maps of MBF as assessed by <sup>15</sup>O-water PET and analysed using the CARIMAS<sup>TM</sup> -software at rest (a) and during adenosine stress (b). Reproduced with permission from *Eur Heart J Cardiovasc Imaging*. 2014 Jun; 15(6):659–65.doi: 10.1093/ehjci/jet274. Epub 2014 Jan 9.

Figure 9 shows the ROC curves of MFR, rest MBF alone, stress MBF alone, and an increase of MBF from rest to stress for detection of significant coronary stenosis. The optimal cut-off value for detecting significant coronary stenosis was: absolute stress (AUC: 0.95) MBF was 2.4 mL/g/min, absolute increase of MBF from rest to stress was 1.5 mL/g/min (AUC: 0.95) and MFR 2.5 (AUC: 0.90).

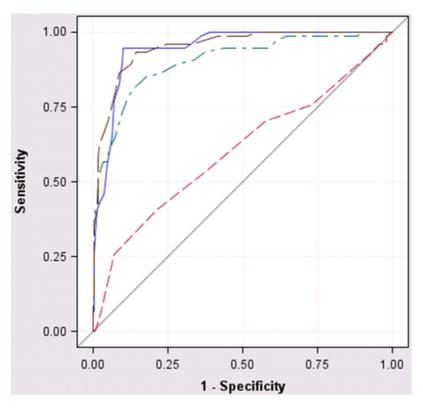

**Figure 9.** The ROC curves comparing diagnostic accuracy of MFR (green, dotted line), stress MBF alone (blue, continuous line), absolute increase of MBF from rest to stress (brown, cut line), and rest MBF alone (red, cut line) for detection significant coronary stenosis. Reproduced with permission from *Eur Heart J Cardiovasc Imaging*. 2014 Jun;15(6):659–65. doi: 10.1093/ehjci/jet274. Epub 2014 Jan 9.

#### 5.2.2 Comparison of diagnostic accuracy

In ROC curve analysis (Figure 9), absolute stress MBF alone performed better than MFR in the detection of significant coronary stenosis (area under the ROC curve 0.95 vs. 0.90, P = 0.02). The performance of absolute stress MBF and increase of MBF (area under the ROC curve 0.95) was comparable (P = 0.52).

Table 7 shows the diagnostic accuracies for detecting significant stenosis in the whole patient group (vessel- and patient-based) with MFR, absolute stress MBF alone, and absolute increase of MBF from rest to stress. Sensitivity of absolute

increase of MBF from rest to stress by adenosine was better than that of MFR with 2.5 cut-off (P = 0.003), while specificity remained comparable (P = 0.08). Similarly, stress MBF alone resulted in better sensitivity (P = 0.035) than MFR with cut-off 2.5 without compromising specificity (P = 0.27). The stress MBF alone had better accuracy than MFR with cut-off 2.5 (P = 0.04), whereas absolute increase of MBF and MFR had comparable accuracy.

Table 7 shows that on patient-based analysis, diagnostic accuracies, sensitivities and specificities of MFR, stress MBF alone, and absolute increase of MBF from rest to stress, were comparable. The number of patients with all regions correctly classified by stress MBF alone was 88 (accuracy 84%) and MFR 75 (accuracy 74%).

**Table 7.** Diagnostic accuracy of myocardial flow reserve (stress MFR <2.5), absolute stress myocardial blood flow (MBF) and absolute increase of (increase MBF) for the detection of significant stenosis in the whole patient group. *Reproduced with permission from* Eur Heart J Cardiovasc Imaging. 2014 Jun;15(6):659–65. doi: 10.1093/ehjci/jet274. Epub 2014 Jan 9.

	Vessel-based analysis (n=312)					
	accuracy	sensitivity	specificity	PPV	NPV	
MFR	86	80	87	66	93	
Stress MBF	90*	89*	90	73	96	
Increase MBF	88	92	87	69	97	
	Patient-based analysis (n=104)					
	accuracy	sensitivity	specificity	PPV	NPV	
MFR	88	87	88	80	92	
Stress MBF	91	95	89	84	97	
Increase MBF	89	95	86	80	97	

PPV=positive predicive value, NPV=negative predictive value, \*:p<0.05 vs. MFR

We compared diagnostic accuracies of MFR with the cut-off value of 2.5 or 2.0. On vessel-based analysis, the accuracy, sensitivity, specificity, PPV, NPV, and of MFR with cut-off value of 2.0 were 87, 57, 95, 84, and 88% (for both sensitivity and specificity P < 0.0001 vs. 2.5 cut-off), respectively. The corresponding values on patient-based analysis were 85, 66, 95, 89 (P = 0.005 vs. 2.5 cut-off), and 83% (P = 0.03 vs. 2.5 cut-off). Table 6 shows the results with MFR cut-off value of 2.5.

#### 5.2.3 Effect of beta-blocker therapy

Because of i.v. beta-blocker usage before CT angiography and the PET scans, diagnostic accuracy of MFR and absolute stress MBF were studied separately in patients who received (n = 79) or did not receive (n = 25) i.v. beta-blocker therapy prior to perfusion imaging. In the regions that were subtended by non-stenosed coronary arteries, rest MBF was comparable in patients who received or did not receive beta-blocker prior to imaging  $(1.0 \pm 0.2 \text{ vs. } 1.0 \pm 0.3 \text{ mL/min/g}, P = 0.60)$ . MFR was not different  $(3.5 \pm 1.0 \text{ vs. } 3.1 \pm 0.9 \text{ mL/min/g}, P = 0.10)$ , though stress

MBF was slightly higher in patients who received beta-blocker ( $3.5 \pm 1.0 \text{ vs}$ .  $3.0 \pm 0.9 \text{ mL/min/g}$ , P = 0.04).

Table 8 shows that the diagnostic accuracy of MFR, absolute stress flow, and absolute increase of MBF during adenosine stress were comparable in patients who received or did not receive beta-blocker therapy.

**Table 8.** Diagnostic accuracy of myocardial flow reserve (stress MFR), absolute stress myocardial blood flow (MBF) and absolute increase of (increase MBF) for the detection of significant stenosis in patients who received or did not receive intravenous beta-blocker prior to imaging (vessel-based analysis). *Reproduced with permission from* Eur Heart J Cardiovasc Imaging. 2014 Jun;15(6):659–65. doi: 10.1093/ehjci/jet274. Epub 2014 Jan 9.

	beta-blocker (n=237)					
	accuracy	sensitivity	specificity	PPV	NPV	
MFR	87	83	88	63	95	
Stress MBF	91	96	90	69	99	
Increase MBF	88	91	87	64	98	
	no beta-blocker (n=75)					
	accuracy	sensitivity	specificity	PPV	NPV	
MFR	80	78	81	70	87	
Stress MBF	91	93	90	83	96	
Increase MBF	88	93	85	78	95	

PPV=positive predicive value, NPV=negative predictive value.

# 5.3 Resting coronary flow velocity in the functional evaluation of coronary artery stenosis (Study III)

#### 5.3.1 Patients

Study III measured the ratio of maximal diastolic flow velocity to prestenotic flow velocity (M/P ratio) in the coronary segments with stenosis in CTA in patient population described 4.2.3.

#### 5.3.2 Invasive coronary angiography (ICA)

There were no cardiac events between CTA and ICA. In invasive coronary angiography, 34 (34%) patients out of 101 had stenosis  $\geq$  50% in their coronary arteries. Hemodynamically significant lesions after invasive angiography and FFR were detected in 33 patients. In 14 of them, the lesions were either total occlusions or extremely tight (> 90%) stenosis in which FFR was not possible. Four other patients had 30 – 70% stenosis in which FFR could not be performed due to scheduling or technical reasons. In patients with no FFR performed, > 50% stenosis by QCA was considered positive and the vessel graded accordingly. Altogether, there were 66 significant coronary artery stenoses; 39 in the LAD, 12 in the LCX, and 14 in the RCA. Only one patient had significant LM disease. Among these stenoses were

six total occlusions (three in the mid LAD and three in the mid RCA). There were two subsequent stenoses in 10 vessels (8 LAD, 1 LCX, and 1 RCA). Fifteen patients had single-vessel disease, 10 had two-vessel disease, and eight had multivessel disease.

#### 5.3.3 Feasibility of TTDE

Figure 3, (page 30) shows the assessment of a coronary stenosis with the use of TTDE together with corresponding CTA and invasive coronary angiography. Based on CTA, 285 lesions causing luminal narrowing of > 20% in 670 segments in 76 patients were evaluated with TTDE. There were 224 lesions (83% of the evaluated segments without total occlusion) in which the M/P ratios were quantified using the pulsed-wave Doppler recordings of flow velocity profiles. In 52 segments, either TTDE indicated the total occlusion or the M/P ratio was approximated based on color Doppler signal due to inability to align ultrasound beam with the flow. There were eight segments in the RCA and one in the LAD in which the area of interest could not be visualized by TTDE (3% of segments).

The average M/P ratio was higher in coronary segments with hemodynamically significant than non-significant stenosis  $(3.59 \pm 1.82 \text{ vs.} 1.28 \pm 0.60 \text{ m/s}, \text{P} < 0.001$ , Figure 10). The optimal cut-off value of the M/P ratio based on ROC curve analysis for discriminating non-significant and significant stenosis was 2.2 (AUC = 0.92 ± 0.02, sensitivity 82%, specificity 94%, n = 224 stenosis, P < 0.001, Figure 11).

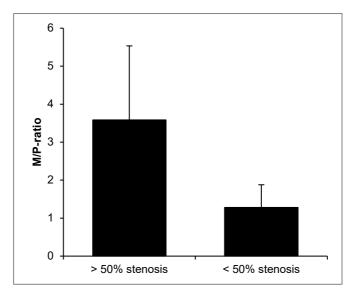

**Figure 10.** Validation of the M/P-ratio in 224 coronary lesions evaluated by TTDE; the average M/Pratio was significantly higher in significant (n=53) than non-significant (n=169) stenosis. Modified from *Eur Heart J Cardiovasc Imaging.* 2012 Jan; 13(1):79–85. doi: 10.1093/ejechocard/jer153. Epub 2011 Aug 30).

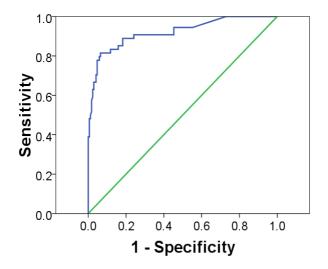

**Figure 11.** Based on the receiver operating characteristic curve analysis, the optimal cut-off value for the detection of significant stenosis was 2.2 (AUC 0.92) providing good diagnostic accuracy (P < 0.001). Reproduced with permission from *Eur Heart J Cardiovasc Imaging. 2012 Jan; 13(1):79– 85. doi: 10.1093/ejechocard/jer153. Epub 2011 Aug 30*).

Based on the evaluation of flow in the septal branches of LAD, TTDE correctly diagnosed two total occlusions in both the RCA and the LAD. One total occlusion in both vessels was missed.

# 5.3.4 Sequential computed tomography angiography and transthoracic Doppler echocardiography vs. computed tomography angiography alone

Coronary CTA alone showed high diagnostic accuracy for detecting significant stenosis or total occlusion on both a patient level (accuracy 90%, sensitivity 91%, specificity 89%, PPV 82%, and NPV 95%, n = 101) and a segment level (accuracy 93%, sensitivity 71%, specificity 95%, PPV 61%, and NPV 97%, n = 670) as Figures 12A and 12B shows. False findings were those with the detected stenosis overestimated by CTA resulting in a reduction in PPV.

Subsequent CTA and TTDE provided higher PPV (78%) and better diagnostic accuracy on a segment level than CTA alone (accuracy 96%, p = 0.006) without impairment of NPV (97%; Table 9, Figure 12A). The false negative results (8 in the LAD, 3 in the LCX, and 3 in RCA) included two total occlusions, two subtotal (> 95%) stenosis, seven stenoses that were 65 – 90%, and seven stenoses that were 50 – 65% by QCA. The specificity of subsequent CTA and TTDE for significant stenosis was better (98%, \*P = 0.004), whereas sensitivity was comparable (77%, P = 0.39) with CTA alone.

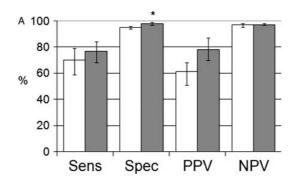

**Figure 12A.** Diagnostic performance of CTA alone (white bars) and in combination with TTDE (grey bars) (segment level). Reproduced with permission from *Eur Heart J Cardiovasc Imaging.* 2012 Jan; 13(1):79–85. doi: 10.1093/ejechocard/jer153. Epub 2011 Aug 30).

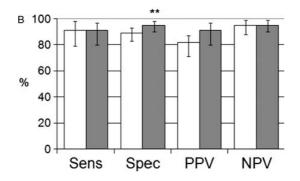

**Figure 12B.** Diagnostic performance of CTA alone (white bars) and in combination with TTDE (grey bars) (patient level). Reproduced with permission from *Eur Heart J Cardiovasc Imaging. 2012 Jan;* 13(1):79–85. doi: 10.1093/ejechocard/jer153. Epub 2011 Aug 30).

On a patient level, consecutive CTA and TTDE had accuracy of 93% (P = 0.07 vs. CTA alone), sensitivity of 91% (P = 1.0 vs. CTA alone), specificity of 95% (P\*\* = 0.21 vs. CTA alone), PPV of 91%, and NPV of 95% (Figure 12B).

Seventy-five stenoses were classified as > 50% by CTA alone. In these segments, accuracy, sensitivity, specificity, PPV, and NPV of TTDE were 79, 80, 77, 84, and 72%, respectively. The nine false negative results (6 in the LAD, 1 in the LCX, and 2 in the RCA) included two total occlusions, two subtotal stenosis (> 95%), and two intermediate stenoses between 50 and 65% by QCA. Thirty-eight stenoses were measured as 50 – 70% by CTA alone. In these segments, accuracy, sensitivity, specificity, PPV, and NPV of TTDE were 82, 86, 75, 83, and 80%, respectively. TTDE correctly identified 15 of 20 stenoses in the vessels with two consecutive stenoses.

**Table 9.** Diagnostic performance of sequential CCTA and TTDE for the detection of significant stenosis. *Reproduced with permission from* Eur Heart J Cardiovasc Imaging. *2012 Jan; 13(1):79–85. doi: 10.1093/ejechocard/jer153. Epub 2011 Aug 30*).

	stenosis (n)	sensitivity (%)	specificity (%)	PPV (%)	NPV (%)
All*	66/670	77	98	78	97
LAD	39/218	82	96	82	96
LCX	12/151	67	99	89	97
RCA	14/214	79	98	69	98

\*=LM+LAD+LCX+RCA (there was only one diseased LM)

#### 6.1 Studies I, II and III

Study I compared hybrid PET/CT imaging with individual imaging modalities in the detection of flow-limiting CAD. It demonstrated superiority of PET/CT hybrid imaging and had several unique features. 1) The first study to take full advantage of CT angiography and PET perfusion was performed with a hybrid imaging device, including quantitative perfusion analysis. 2) The study was performed in symptomatic patients with intermediate pretest likelihood of CAD as part of a routine clinical diagnostic work-up. 3) The patients underwent ICA blinded to the non-invasive test results to avoid referral bias. 4) The CTA and CT/PET results were compared to the combination of ICA and FFR, providing anatomic and functional results of circulation and perfusion of heart for comparisons.

Study I shows that hybrid PET/CT is an excellent non-invasive, diagnostic method to rule out and diagnose hemodynamically significant CAD and to assess its severity. The imaging protocol is also short with a low radiation dose. The CTA alone had very good NPV (97% per patient and 94% per vessel) but only modest PPV compared with ICA, and with CTA it was very difficult to accurately evaluate the severity of stenosis. Even with a certain degree of stenosis, it is very difficult to estimate its functional significance to the myocardial perfusion, a common handicap in all anatomic imaging. Because normal PET perfusion rules out hemodynamically significant CAD (NPV 97% per patient and 98% per vessel), we can use PET perfusion imaging by itself to exclude occluding CAD. Reduced perfusion can also be a sign of microvascular disease, not only epicardial coronary artery disease. These changes can also increase the risk of cardiac events and death (Herzog *et al.*, 2009) but are difficult to diagnose with common anatomic imaging methods. The PPV result of 86% (per patient in PET) suggests that small-vessel disease was also contributing to the findings.

Myocardial flow reserve (MFR), i.e., ratio of stress and rest flow, has been commonly used to detect hemodynamically significant CAD with many imaging modalities, but we used absolute quantification of perfusion in PET in this study. Although absolute quantification has been validated in many studies with other tracers (Muzik *et al.*, 1998; Yoshinaga *et al.*, 2003; Parkash *et al.*, 2004), it has rarely been used in clinical studies. Our study used <sup>15</sup>O-water, which has not commonly

used because it requires an on-site cyclotron. The advantage of <sup>15</sup>O-water is the linear uptake depending on the perfusion flow. Our ROC curve shows that the cut-off between normal and pathological MBF is < 2.5 ml/g/min, and practically all regions with MBF < 2.0 ml/g/min were abnormal. MBF values between 2.0 - 2.5 ml/g/min are considered mildly abnormal and clinical decisions are made by cardiologist depending on patient symptoms and other findings. Absolute quantification allows accurate detection of each myocardial region individually without relative changes in perfusion distribution, leading to better PPV and also more reliable diagnosis of CAD in multivessel and small-vessel diseases (Kajander *et al.*, 2011; Ziadi *et al.*, 2012; Fiechter *et al.*, 2012; Naya *et al.*, 2014).

Performing CTA and PET perfusion imaging separately makes it possible to take advantages of both of these techniques. We avoid PET imaging when CTA is normal in everyday clinical use, but in this novel study, we needed to get information about the plaques that are not flow-limiting. It is valuable to diagnose CAD changes even if myocardial perfusion is not impaired. This will help us to advise our patient about correct preventive actions (i.e. start preventive medications or advice lifestyle modification) (Newby *et al.*, 2015; Fordyce *et al.*, 2016). The hybrid PET/CT perfusion imaging successfully combines both anatomical and functional imaging techniques. When CTA detects the degree and location of stenosis in a coronary artery and in that way separates microvascular from epicardial disease, the PET perfusion shows whether the findings are flow-limiting or not. In this study, the accuracy of the PET/CT hybrid imaging was superior. Also, the recent meta-analysis of hybrid cardiac imaging demonstrated improved diagnostic specificity of obstructive CAD when compared with stand-alone coronary CTA, without lowering sensitivity (Rizvi *et al.*, 2018).

Study II continued our research on the clinical value of absolute quantification of MBF with the same patient population as Study I's. Because quantitative analysis has been shown to improve diagnostic accuracy and provide prognostic information (Muzik *et al.*, 1998, Haijjiri *et al.*, 2009) when compared with traditional myocardial flow reserve measurements, we wanted to study if stress MBF alone could be accurate and sufficient to detect CAD in patients without previous myocardial infarction. By measuring the MBF alone, we simplify and shorten the imaging protocols and reduce the radiation dose to the patient. The hypothesis that quantification of MBF during stress alone is reliable for diagnosing the CAD had not been prospectively validated in the clinical setting before this study.

Study II is a prospective study to show that absolute stress MBF alone is sufficient to diagnose CAD in a relatively large number of patients. This study provides the first data showing that the stress MBF actually performs better than MFR in CAD detection. There are several factors that can explain the superiority of MBF over MFR. First, the reduced MFR may be caused by changes in resting flow, not necessarily changes in stress flow. Hypertension, hypertrophic cardiomyopathy and dilated cardiomyopathy are examples of states that can increase cardiac workload at rest and may cause distortion to the measurements and diagnosis (Neglia *et al.*, 2002; Cecchi *et al.*, 2003). Second, the quantification of MBF involves dynamic and complex data acquisition and processing and, therefore, a single measurement is less affected by statistical noise. It is important, however, to realize that neither stress MBF nor MFR can differentiate whether reduced maximal flow is caused by microvascular dysfunction or epicardial coronary stenosis. This is not a problem when using a hybrid PET/CT scanner like we used in Study I, whereas in MBF analysis the reduced perfusion is diagnosed even when in relative MFR analysis these patients are classified as normal.

The optimal threshold value of stress MBF for detecting >50% flow-limiting coronary stenosis was 2.4 ml/g/min in this study, which was in line with previous PET studies with <sup>15</sup>O-water. In MFR analysis the value < 2.0 is usually considered abnormal, but in our study the optimal threshold for detection of significant coronary stenosis was 2.5 instead of 2.0, leading to a better specificity without reducing sensitivity. Figure 9 (page 40) presents the ROC curve analysis comparing the diagnostic accuracy of MFR, stress MBF alone, absolute increase of MBF from rest to stress, and rest MBF alone for hemodynamically significant coronary artery stenosis.

As Study I reported, the imaging protocol included coronary CT angiography in the same imaging session as the PET perfusion study. Therefore, beta-blocking therapy was used in most of the patients (79 out of 104) to reduce heart rate < 60 bpm before imaging. We separately analyzed MBF for patients with and without beta-blocking therapy and found no difference in diagnostic accuracy between these two groups. It has been also previously demonstrated that beta blockers do not affect invasive measurements of FFR (Ozdemir *et al.*, 2007).

Study III demonstrated that the combination of CTA and TTDE is a potential method for anatomical and functional evaluation of CAD. Previous studies have demonstrated good sensitivity (64 - 86%) and specificity (92 - 96%) for diagnosing flow-limiting LAD stenosis in CAD but only limited feasibility when analyzing RCA (17 - 62%) or LCX (37 - 38%) (Krzanowski *et al.*, 2000; Saraste *et al.*, 2005; Caiati *et al.*, 2009). This study was the first demonstration of a combined use of CTA and TTDE that can improve the success rate, since CTA allows focused analysis of TTDE. Relative increase in resting flow velocity by TTDE can discriminate flow-limiting stenosis from non-significant coronary lesions, defined by invasive coronary angiography and FFR.

When measuring the coronary flow with TTDE, the turbulent and accelerated flow in-site of stenosis causes a strong color signal that is easy to notice when you know the expected location of coronary stenosis. The fact that CTA provided the exact location of stenosis is likely to contribute to the high success rate of measurements in Study III. However, coronary TTDE gives only limited information about anatomical structures, and examination requires specific training and expertise on coronary anatomy.

The study measured the ratio of maximal diastolic flow velocity to prestenotic flow (M/P-ratio), and the site of stenosis was located with CTA. Our findings confirm the prior observations that M/P-ratio is an accurate indicator of the severity of coronary stenosis. The study gives important additional information to previous studies on this subject, because our study validated the M/P-ratio for the first time with invasive FFR measurements. When analyzing the results, we found that the M/P-ratio of 2.2 was the best cut-off value to confirm the significant flow-limiting coronary artery stenosis. That is in line with the findings of previous studies in diagnosing > 50% stenosis of LAD (Hozumi *et al.*, 2000; Caiati *et al.*, 2009). It is important to measure prestenotic and maximal flow velocity close to each other to avoid the additive effects of consecutive lesions on the M/P-ratio.

Numerous single- and multicenter studies have shown the strength of CTA for excluding significant coronary stenosis, and the NPV is high, making CTA an excellent tool for investigating patients with low to intermediate pretest likelihood of flow-limiting CAD. However, CTA has only limited capacity to diagnose the severity of stenosis, and the PPV is relatively low. Typically, CTA tends to overestimate the stenosis, especially in the presence of densely calcified coronary plaques. Our study provides the first demonstration that evaluation with TTDE at the site of stenosis located by CTA can improve the diagnostic accuracy and PPV when compared with CTA alone. When treating symptomatic patients in a real-life setting, it is strongly recommended to get an objective finding of ischemia prior to revascularization. TTDE is a widely available bedside technique with no radiation exposure and provides an excellent tool for demonstration of flow-limiting stenosis before deciding on the management of CAD. In this blinded study protocol, we used the 17-segment model and predefined criteria for each coronary segment to match TTDE and CTA evaluation of stenosis. In real life, this could be facilitated by inspection of stenosis from CTA images by cardiologists, followed by echocardiography to further evaluate any suspected flow-limiting stenosis.

#### 6.2 Limitation of the studies

The limitations of Studies I and II are that FFR could not be measured for all stenoses. This was due to the anatomy of some vessels and lesions as well as logistics in a busy invasive laboratory. The agreement between hybrid imaging and combined ICA and FFR was very good, but FFR also has limitations. Our goal was to evaluate all stenoses with borderline significance with FFR, which was possible in most patients. Another limitation is the relatively small patient population. Furthermore, more than half of the patients did not have obstructive CAD. The latter can also be regarded as

strength, because negative findings are important when investigating real-life patient populations with atypical symptoms and intermediate pretest likelihood of CAD.

Study III was part of Study I with the same patient population. Again, all lesions were not evaluated with FFR. Because of that, further studies are needed in the future to compare the M/P-ratio with invasive hemodynamic measurements. Our study population included only one significant LM stenosis and six total occlusions, and more research is needed to clarify the results in these circumstances. Similarly, the number of lesions in RCA and LCX was relatively small compared with LAD, and segments with diameter < 1.5 mm were excluded. The value of sequential CTA and TTDE in these settings needs further clarification.

#### 6.3 Clinical implementation

The use of coronary CTA has increased in patients with suspected CAD. Recent studies have provided evidence that this approach results in good clinical outcomes (Newby *et al*, 2015; Hoffmann *et al*, 2017). Current clinical practice guidelines recommend functional tests to risk stratify and identify patients with ischemia prior to ICA, if CTA remains inconclusive (Montalescot *et al*, 2013; Moss *et al*, 2017). Most of modern PET/SPECT scanners are hybrid devices, which makes anatomic and functional testing in the same session feasible in practice. Combination of coronary ultrasound and CTA remains mainly for reseach purposes due to the need for spesific training and skills to visualize coronary flow. In addition to other hybrid imaging methods, myocardial CT perfusion imaging and FFR-CT are new promising methods to evaluate CAD in the future (Seitun *et al*, 2018; Sevag Packard *et al*, 2017).

## 7 Conclusions

The following conclusions may be drawn from the studies presented in this thesis.

- I Cardiac hybrid PET/CT imaging provides accurate, noninvasive detection of CAD in a symptomatic population with intermediate pretest likelihood of CAD.
- II Absolute quantification of MBF is an excellent diagnostic tool for evaluating symptomatic patients with intermediate likelihood of CAD. Absolute stress perfusion alone is superior to perfusion reserve when diagnosing hemodynamically significant coronary artery stenosis; it allows a shorter imaging protocol with a lower radiation dose than perfusion reserve.
- III A combination of coronary CTA and TTDE is feasible for combined anatomic and functional evaluation of coronary stenosis. Compared with coronary CTA alone, addition of TTDE improved the accuracy of diagnosing CAD.

These results show the feasibility of hybrid imaging and demonstrate that it provides improved accuracy in detecting obstructive CAD as compared with stand-alone coronary CTA.

## Acknowledgements

This study was carried out at the Heart Centre and the PET Centre, Turku University Hospital and University of Turku; Doctoral Programme in Clinical Reseach, Finland, during 2007-2019.

I would like to express my sincere gratitude to the following people:

Professor Juhani Airaksinen, MD, Director of Heart Centre Turku, and Professor Juhani Knuuti, MD, Director of Turku PET Centre. Your humane approach toward patients and colleagues, endless interest in the cardiology and clinical sciences and your enthusiastic spirit of living; you are both true role models to every medical doctor and researcher. Without your advice and support during these years this thesis would still be unfinished. Juhani Airaksinen has also taught me clinical cardiology and over the years, because of his expertise in clinical cardiology, he has been the person to call when important clinical decisions have to be made. I also want to thank him for motivating me to finish this thesis and for revising the manuscript.

My supervisor, Associate Professor Antti Saraste, MD, for your never-ending patience during these years, for answering my questions about the data collection, scientific writing and practical arrangements for the study. Antti, it has been a great privilege for me to be your doctoral student and work with you in clinical practice. I appreciate your inconceivable brilliance and extraordinary expertise in cardiac imaging research. You kept your positive attitude and trusted me also in times when the project seemed very complicated to me.

My supervisor, Docent Heikki Ukkonen, MD, for practical tutoring and intensive discussions from cardiology to clever humour during these years. You also arranged for me to have breaks from clinical work to complete this thesis. Your understanding way of practical management of the Heart Centre is a valuable humane skill and makes working easier in busy everyday life.

All the other co-authors of the original articles: Professor Jaakko Hartiala, MD, Professor Juha Koskenvuo, MD, Docent Sami Kajander, MD, Docent Mikko Pietilä, MD, Docent Maija Mäki, MD, Docent Mika Teräs, Docent Hannu Sipilä and Markku Saraste, MD for their valuable work that made clinical cardiac imaging possible for participants in this study. The reviewers of the thesis, Docent Olli Anttonen, MD, and Docent Timo Mäkikallio, MD, for their constructive criticism which markedly improved this thesis.

Thesis follow-up committee members, Docent Risto Vesalainen, MD, and Docent Antti Ylitalo, MD, for supportive attitude toward my work.

Ville Aalto for assistance with the crucial matter of statistics.

Carolyn Abbott for revision of the English language of the thesis, and special thanks to Roger Duckitt, MD, for revision of the English of the acknowledgements.

All participants in this study, without whom this work would never have been possible.

All my colleagues and workmates in Turku University Hospital, Uusikaupunki Regional Hospital, Mehiläinen and Pihlajalinna for pleasant workdays and positive atmosphere. Especially, I would like to thank cardiac nurses Teija Leino, M.Sc, Taru Haijanen and Essi Sainio from Uusikaupunki Hospital for their unlimited patience in adjusting timetables in cardiac outpatient clinic. Special thanks to Riikka Lautamäki, Helena Tuunainen, Tuomas Paana, Ville Kytö, Samuli Jaakkola, Teemu Ahola and Mikko Savontaus for bringing youthful energy to the Heart Centre during these years.

All my friends for kindness and support both inside and outside the academic world. I want use this opportunity to thank especially our golf group 'Tuupparit'; Lassi Nelimarkka, Klaus Elenius, Mikko Pietilä, Janne Lähdesmäki, Antti Perheentupa, Kari Laine and Heikki Kaukavuori. During these fifteen years of golf every spring and autumn you have shown to me that even if you are educated, intelligent, scientifically appreciated, in high position, middle-aged, successful and talented debater you can still sometimes play lousy golf and tell terrible jokes. Thank you for doing that.

My parents, Tuomo and Marja-Leena Joutsiniemi, for continuous and invaluable support and love that I have recived through the years. I warmly thank also my brothers Anssi and Hannu for giving me perspective to life outside Turku, on brotherhood and topics related to it.

Finally, I devote my deepest and warmest gratitude to my dear children, Siiri and Alvar. Your genuine happiness brings brightness to my everyday life. You are my world and I love you. This work is dedicated to you.

Turku, June 2019

Esa Joutsiniemi

### References

- Abdulla J, Abildstrom SZ, Gotzsche O, Christensen E, Kober L, Torp-Pedersen C. 64-multislice detector computed tomography coronary angiography as potential alternative to conventional coronary angiography: a systematic review and meta-analysis.. *Eur Heart J. 2007 Dec;28(24):3042-50. Epub 2007 Nov 2.*
- Anagnostopoulos C, Almonacid A, El Fakhri G, Curillova Z, Sitek A, Roughton M, Dorbala S, popma JJ, Di Carli MF. Quantitative relationship between coronary vasodilator reserve assessed by 82Rb PET imaging and coronary artery stenosis severity. *Eur J Nucl Med Mol Imaging. 2008;35:1593-601.*
- Austen WG, Edwards JE, Frye RL, Gensini GG, Gott VL, Griffith LS, McGoon DC, Murphy ML, Roe BB. A reporting system on patients evaluated for coronary artery disease: report of the Ad Hoc Committee for Grading of Coronary Artery Disease, Council on Cardiovascular Surgery, American Heart Association. *Circulation.* 1975;51:5-40.
- Bateman TM, Heller GV, McGhie AI, Friedman JD, Case JA, Bryngelson JR, Hertenstein GK, Moutray KL, Reid K, Cullom SJ. Diagnostic accuracy of rest/stress ECG-gated Rb-82 myocardial perfusion PET: comparison with ECG-gated Tc-99m sestamibi SPECT. J Nucl Cardiol. 2006 Jan-Feb;13(1):24-33.
- Bavry AA, Kumbhani DJ, Rassi AN, Bhatt DL, Askari AT. Benefit of early invasive therapy in acute coronary syndromes: a meta-analysis of contemporary randomized clinical trials. J Am Coll Cardiol. 2006 Oct 3;48(7):1319-25. Epub 2006 Sep 12.
- Berger A, Botman KJ, MacCarthy PA, Wijns W, Bartunek J, Heyndrickx GR, Pijls NH, De Bruyne B. Long-term clinical outcome after fractional flow reserve-guided percutaneous coronary intervention in patients with multivessel disease. J Am Coll Cardiol. 2005;46:438-42.
- Bergmann SR, Fox KA, Rand AL, McElvany KD, Welch MJ, Markham J, Sobel BE. Quantification of regional myocardial blood flow in vivo with H215O. *Circulation. 1984 Oct;70(4):724-33.*
- Bergmann SR, Herrero P, Markham J, Weinheimer CJ, Walsh MN. Noninvasive quantitation of myocardial blood flow in human subjects with oxygen-15-labeled water and positron emission tomography. J Am Coll Cardiol. 1989 Sep;14(3):639-52.
- Botman KJ, Pijls NH, Bech JW, Aarnoudse W, Peels K, van Straten B, Penn O, Michels HR, Bonnier H, Koolen JJ. Percutaneous coronary intervention or bypass surgery in multivessel disease? A tailored approach based on coronary pressure measuremet. *Catheter Cardiovasc Interv.* 2004;63:184-91.
- Budoff MJ, Dowe D, Jollis JG, Gitter M, Sutherland J, Halamert E, Scherer M, Bellinger R, Martin A, Benton R, Delago A, Min JK. Diagnostic performance of 64-multidetector row coronary computed tomographic angiography for evaluation of coronary artery stenosis in individuals without known coronary artery disease: results from the prospective multicenter ACCURACY (Assessment by Coronary Computed Tomographic Angiography of Individuals Undergoing Invasive Coronary Angiography) trial. J Am Coll Cardiol. 2008 Nov 18;52(21):1724-32. doi: 10.1016/j.jacc.2008.07.031.
- Böttcher M, Czernin J, Sun K, Phelps ME, Schelbert HR. Effect of beta 1 adrenergic receptor blockade on myocardial blood flow and vasodilatory capacity. *J Nucl Med. 1997 Mar*;38(3):442-6.
- Caiati C, Zedda N, Cadeddu M, Chen L, Montaldo C, Iliceto S, Lepera ME, Favale S. Detection, location, and severity assessment of left anterior descending coronary artery stenoses by means of contrastenhanced transthoracic harmonic echo Doppler. *Eur Heart J. 2009 Jul;30(14):1797-806. doi:* 10.1093/eurheartj/ehp163. Epub 2009 May 9.

- Cerqueira MD. Advances in pharmacologic agents in imaging: new A2A receptor agonists. *Curr Cardiol Rep. 2006 Mar;8(2):119-22. Review*
- Cecchi F, Olivotto I, Gistri R, Lorenzoni R, Chiriatti G, Camici PG. Coronary microvascular dysfunction and prognosis in hypertrophic cardiomyopathy. N Engl J Med. 2003 Sep 11;349(11):1027-35.
- Cheng VY, Berman DS, Rozanski A, Dunning AM, Achenbach S, Al-Mallah M, Budoff MJ, Cademartiri F, Callister TQ, Chang H-JH-JH-J, Chinnaiyan K, Chow BJW, Delago A, Gomez M, Hadamitzky M, Hausleiter J, Karlsberg RP, Kaufmann P, Lin FY, Maffei E, Raff GL, Villines TC, Shaw LJ, Min JK. Performance of the Traditional Age, Sex, and Angina Typicality-Based Approach for Estimating Pretest Probability of Angiographically Significant Coronary Artery Disease in Patients Undergoing Coronary Computed Tomographic Angiography: Results From the Mul. *Circulation* 2011;124:2423–2432.
- Cremer P, Hachamovitch R, Tamarappoo B. Clinical decision making with myocardial perfusion imaging in patients with known or suspected coronary artery disease. *Semin Nucl Med. 2014 Jul*;44(4):320-9. *doi:* 10.1053/j.semnuclmed.2014.04.006.
- Czernin J, Müller P, Chan S, Brunken RC, Porenta G, Krivokapich J, Chen K, Chan A, Phelps ME, Schelbert HR. Influence of age and hemodynamics on myocardial blood flow and flow reserve. *Circulation.* 1993 Jul;88(1):62-9.
- Danad I, Raijmakers PG, Driessen RS, Leipsic J, Raju R, Naoum C, Knuuti J, Mäki M, Underwood RS, Min JK, Elmore K, Stuijfzand WJ, van Royen N, Tulevski II, Somsen AG, Huisman MC, van Lingen AA, Heymans MW, van de Ven PM, van Kuijk C, Lammertsma AA, van Rossum AC, Knaapen P. Comparison of Coronary CT Angiography, SPECT, PET, and Hybrid Imaging for Diagnosis of Ischemic Heart Disease Determined by Fractional Flow Reserve. JAMA Cardiol. 2017 Oct 1;2(10):1100-7. doi: 10.1001/jamacardio.2017.2471
- Danad I, Uusitalo V, Kero T, Saraste A, Raijmakers PG, Lammertsma AA, Heymans MW, Kajander SA, Pietilä M, James S, Sörensen J, Knaapen P, Knuuti J. Quantitative assessment of myocardial perfusion in the detection of significant coronary artery disease: cutoff values and diagnostic accuracy of quantitative [(15)O]H2O PET imaging. J Am Coll Cardiol. 2014 Oct 7;64(14):1464-75. doi: 10.1016/j.jacc.2014.05.069.
- Dehmer GJ, Weaver D, Roe MT, Milford-Beland S, Fitzgerald S, Hermann A, Messenger J, Moussa I, Garratt K, Rumsfeld J, Brindis RG. A contemporary view of diagnostic cardiac catheterization and percutaneous coronary intervention in the United States: a report from the CathPCI Registry of the National Cardiovascular Data Registry, 2010 through June 2011. J Am Coll Cardiol. 2012 Nov 13;60(20):2017-31. doi: 10.1016/j.jacc.2012.08.966. Epub 2012 Oct 17.
- Diamond GA. A clinically relevant classification of chest discomfort. J Am Coll Cardiol. 1983 Feb;1(2 Pt 1):574-5.
- Diamond GA, Forrester JS. Analysis of probability as an aid in the clinical diagnosis of coronary-artery disease. *N Engl J Med. 1979 Jun 14;300(24):1350-8*.
- Diamond GA, Staniloff HM, Forrester JS, Pollock BH, Swan HJC. Computer-assisted diagnosis in the non-invasive evaluation of patients with suspected coronary-artery disease. J Am Coll Cardiol. 1983;1:444-5.
- Di Carli M, Czernin J, Hoh CK, Gerbaudo VH, Brunken RC, Huang SC, Phelps ME, Schelbert HR. Relation among stenosis severity, myocardial blood flow, and flow reserve in patients with coronary artery disease. *Circulation.* 1995 Apr 1;91(7):1944-51.
- Di Carli MF, Dorbala S. Cardiac PET-CT. J Thorac Imaging. 2007;22:101-6.
- Di Carli MF, Dorbala S, Meserve J, El Fakhri G, Sitek A, Moore SC. Clinical myocardial perfusion PET/CT. J Nucl Med. 2007;48:783-93.
- Di Carli MF, Hachamovitch R. New technology for noninvasive evaluation of coronary artery disease. *Circulation.* 2007;115:1464-80.
- Di Mario C, Meneveau N, Gil R, de Jaegere P, de Feyter PJ, Slager CJ, Roelandt JR, Serruys PW. Maximal blood flow velocity in severe coronary stenoses measured with a Doppler guidewire. Limitations for the application of the continuity equation in the assessment of stenosis severity. *Am J Cardiol. 1993 May 20;71(14):54D-61D.*

- Di Tanna GL, Berti E, Stivanello E, Cademartiri F, Achenbach S, Camerlingo MD, Grilli R. Informative value of clinical research on multislice computed tomography in the diagnosis of coronary artery disease: A systematic review. *Int J Cardiol. 2008 Nov 28;130(3):386-404. doi: 10.1016/j.ijcard.2008.06.032. Epub 2008 Aug 30.*
- Dorbala S, Di Carli MF. Cardiac PET perfusion: prognosis, risk stratification, and clinical management. Semin Nucl Med. 2014 Sep;44(5):344-57. doi:10.1053/j.semnuclmed.2014.05.003.
- Dorbala S, Di Carli MF, Beanlands RS, Merhige ME, Williams BA, Veledar E, Chow BJW, Min JK, Pencina MJ, Berman DS, Shaw LJ. Prognostic Value of Stress Myocardial Perfusion Positron Emission Tomography: Results From a Multicenter Observational Registry. *Journal of the American College of Cardiology, Volume 61, Issue 2, 15 January 2013, Pages 176–84.*
- El Fakhri G, Kardan A, Sitek A, Dorbala S, Abi-Hatem N, Lahoud Y, Fischman A, Coughlan M, Yasuda T, Di Carli MF. Reproducibility and accuracy of quantitative myocardial blood flow assessment with (82)Rb PET: comparison with (13)N-ammonia PET. *J Nucl Med. 2009;50:1062-71.*
- Elgendy IY, Kumbhani DJ, Mahmoud AN, Wen X, Bhatt DL, Bavry AA. Routine invasive versus selective invasive strategies for Non-ST-elevation acute coronary syndromes: An Updated metaanalysis of randomized trials. *Catheter Cardiovasc Interv.* 2016 Nov;88(5):765-74. doi: 10.1002/ccd.26679. Epub 2016 Aug 12. Review.
- Fiechter M, Ghadri JR, Gebhard C, Fuchs TA, Pazhenkottil AP, Nkoulou RN, Herzog BA, Wyss CA, Gaemperli O, Kaufmann PA. Diagnostic value of 13N-ammonia myocardial perfusion PET: added value of myocardial flow reserve. J Nucl Med. 2012 Aug;53(8):1230-4. doi: 10.2967/jnumed.111.101840. Epub 2012 Jun 29.
- Fordyce CB, Newby DE, Douglas PS. Diagnostic Strategies for the Evaluation of Chest Pain: Clinical Implications From SCOT-HEART and PROMISE. J Am Coll Cardiol. 2016 Feb 23;67(7):843-52. doi: 10.1016/j.jacc.2015.11.055. Review.
- Fox K, Garcia MA, Ardissino D, Buszman P, Camici PG, Crea F, Daly C, De Backer G, Hjemdahl P, Lopez-Sendon J, Marco J, Morais J, Pepper J, Sechtem U, Simoons M, Thygesen K, Priori SG, Blanc JJ, Budaj A, Camm J, Dean V, Deckers J, Dickstein K, Lekakis J, McGregor K, Metra M, Morais J, Osterspey A, Tamargo J, Zamorano JL. Guidelines on the management of stable angina pectoris: executive summary: The Task Force on the Management of Stable Angina Pectoris of the European Society of Cardiology. Task Force on the Management of Stable Angina Pectoris of the European Society of Cardiology; ESC Committee for Practice Guidelines (CPG). *Eur Heart J. 2006 Jun;27(11):1341-81. Epub 2006 May 30.*
- Froelicher VF, Lehmann KG, Thomas R, Goldman S, Morrison D, Edson R, Lavori P, Myers J, Dennis C, Shabetai R, Do D, Froning J. The electrocardiographic exercise test in a population with reduced workup bias: diagnostic performance, computerized interpretation, and multivariable prediction. Veterans Affairs Cooperative Study in Health Services #016 (QUEXTA) Study Group. Quantitative Exercise Testing and Angiography. Ann Intern Med. 1998 Jun 15;128(12 Pt 1):965-74.
- Gaemperli O, Saraste A, Knuuti J. Cardiac hybrid imaging. Eur Heart J Cardiovasc Imaging. 2012 Jan;13(1):51-60. doi: 10.1093/ejechocard/jer240. Epub 2011 Nov 17. Review
- Gaemperli O, Schepis T, Koepfli P, Valenta I, Soyka J, Leschka S, Desbiolles L, Husmann L, Alkadhi H, Kaufmann PA. Accuracy of 64-slice CT angiography for the detection of functionally relevant coronary stenoses as assessed with myocardial perfusion SPECT. *Eur J Nucl Med Mol Imaging.* 2007 Aug;34(8):1162-71. Epub 2007 Jan 12
- GBD 2016 Causes of Death Collaborators.Global, regional, and national age-sex specific mortality for 264 causes of death, 1980-2016: a systematic analysis for the Global Burden of Disease Study 2016. *Lancet.* 2017Sep 16;390(10100):1151-210. doi:10.1016/S0140-6736(17)32152-9.
- Genders TSS, Steyerberg EW, Alkadhi H, Leschka S, Desbiolles L, Nieman K, Galema TW, Meijboom WB, Mollet NR, Feyter PJ de, Cademartiri F, Maffei E, Dewey M, Zimmermann E, Laule M, Pugliese F, Barbagallo R, Sinitsyn V, Bogaert J, Goetschalckx K, Schoepf UJ, Rowe GW, Schuijf JD, Bax JJ, Graaf FR de, Knuuti J, Kajander S, Mieghem CAG van, Meijs MFL, Cramer MJ, Gopalan D, Feuchtner G, Friedrich G, Krestin GP, Hunink MG; CAD Consortium. A clinical prediction rule for the diagnosis of coronary artery disease: validation, updating, and extension. *Eur Heart J* 2011;32:1316–1330.

- Genders TSS, Steyerberg EW, Hunink MGM, Nieman K, Galema TW, Mollet NR, Feyter PJ d., Krestin GP, Alkadhi H, Leschka S, Desbiolles L, Meijs MFL, Cramer MJ, Knuuti J, Kajander S, Bogaert J, Goetschalckx K, Cademartiri F, Maffei E, Martini C, Seitun S, Aldrovandi A, Wildermuth S, Stinn B, Fornaro J, Feuchtner G, Zordo T De, Auer T, Plank F, Friedrich G, Pugliese F, Petersen SE, Davies LC, Schoepf UJ, Rowe GW, van Mieghem CA, van Driessche L, Sinitsyn V, Gopalan D, Nikolaou K, Bamberg F, Cury RC, Battle J, Maurovich-Horvat P, Bartykowszki A, Merkely B, Becker D, Hadamitzky M, Hausleiter J, Dewey M, Zimmermann E, Laule M. Prediction model to estimate presence of coronary artery disease: retrospective pooled analysis of existing cohorts. *BMJ 2012;344:e3485–e3485*.
- Gibbons RJ. Noninvasive diagnosis and prognosis assessment in chronic coronary artery disease: stress testing with and without imaging perspective. *Circ Cardiovasc Imaging. 2008 Nov;1(3):257-69; discussion 269. doi: 10.1161/CIRCIMAGING.108.823286.*
- Gibbons RJ, Balady GJ, Beasley JW, Bricker JT, Duvernoy WF, Froelicher VF, Mark DB, Marwick TH, McCallister BD, Thompson PD, Winters WL Jr, Yanowitz FG, Ritchie JL, Cheitlin MD, Eagle KA, Gardner TJ, Garson A Jr, Lewis RP, O'Rourke RA, Ryan TJ. ACC/AHA guidelines for exercise testing: executive summary. A report of the American College of Cardiology/American Heart Association Task Force on Practice Guidelines (Committee on Exercise Testing). *Circulation. 1997* Jul 1;96(1):345-54.
- Goetz RH, Rohman M, Haller JD, Dee R, Rosenak SS. Internal mammary-coronary artery anastomosis. A nonsuture method employing tantalum rings. *J Thorac Cardiovasc Surg. 1961 Mar;41:378-86.*
- Gould KL. Assessment of coronary stenoses with myocardial perfusion imaging during pharmacologic coronary vasodilatation. IV. Limits of detection of stenosis with idealized experimental cross-sectional myocardial imaging. *Am J Cardiol. 1978 Nov;42(5):761-8.*
- Groves AM, Speechly-Dick ME, Kayani I, Pugliese F, Endozo R, McEwan J, Menezes LJ, Habib SB, Prvulovich E, Ell PJ. First experience of combined cardiac PET/64-detector CT angiography with invasive angiographic validation. *Eur J Nucl Med Mol Imaging. 2009 Dec;36(12):2027-33. doi:* 10.1007/s00259-009-1213-y.
- Gruntzig A. Transluminal dilatation of coronary-artery stenosis. Lancet. 1978, vol.1(8058):263
- Gruentzig AR, King III SB, Schlumpf M, Siegenthaler W. Long-term follow-up after percutaneous transluminal coronary angioplasty. The early Zurich experience. N Engl J Med, 316 (1987), pp. 1127-32
- Gueret P, Deux J-F, Bonello L, Sarran A, Tron C, Christiaens L, Dacher J-N, Bertrand D, Leborgne L, Renard C, Caussin C, Cluzel P, Helft G, Crochet D, Vernhet-Kovacsik H, Chabbert V, Ferrari E, Gilard M, Willoteaux S, Furber A, Barone-Rochette G, Jankowski A, Douek P, Mousseaux E, Sirol M, Niarra R, Chatellier G, Laissy J-P. Diagnostic Performance of Computed Tomography Coronary Angiography (from the Prospective National Multicenter Multivendor EVASCAN Study). Am J Cardiol 2013;111:471–478.
- Guthaner DF, Wexler L, Harell G. CT demonstration of cardiac structures. *AJR Am J Roentgenol.* 1979 *Jul*;133(1):75-81.
- Hack SN, Eichling JO, Bergmann SR, Welch MJ, Sobel BE. External quantification of myocardial perfusion by exponential infusion of positron-emitting radionuclides. *J Clin Invest.* 1980 Nov;66(5):918-27.
- Hajjiri MM, Leavitt MB, Zheng H, Spooner AE, Fischman AJ, Gewirtz H. Comparison of positron emission tomography measurement of adenosine-stimulated absolute myocardial blood flow versus relative myocardial tracer content for physiological assessment of coronary artery stenosis severity and location. JACC Cardiovasc Imaging. 2009 Jun;2(6):751-8. doi: 10.1016/j.jcmg.2009.04.004.
- Heller GV, Calnon D, Dorbala S. Recent advances in cardiac PET and PET/CT myocardial perfusion imaging. J Nucl Cardiol. 2009 Nov-Dec;16(6):962-9. doi: 10.1007/s12350-009-9142-5
- Herzog BA, Husmann L, Valenta I, Gaemperli O, Siegrist PT, Tay FM, Burkhard N, Wyss CA, Kaufmann PA. Long-term prognostic value of 13N-ammonia myocardial perfusion positron emission tomography added value of coronary flow reserve. J Am Coll Cardiol. 2009 Jul 7;54(2):150-6. doi: 10.1016/j.jacc.2009.02.069.

- Higashiue S, Watanabe H, Yokoi Y, Takeuchi K, Yoshikawa J. Simple detection of severe coronary stenosis using transthoracic Doppler echocardiography at rest. *Am J Cardiol. 2001 May* 1;87(9):1064-8.
- Holte E, Vegsundvåg J, Hegbom K, Hole T, Wiseth R. Transthoracic Doppler for detection of stenoses in the three main coronary arteries by use of stenotic to prestenotic velocity ratio and aliased coronary flow. Eur Heart J Cardiovasc Imaging. 2015 Dec;16(12):1323-30. doi: 10.1093/ehjci/jev158. Epub 2015 Jun 25.
- Hoffmann U, Ferencik M, Udelson JE, Picard MH, Truong QA, Patel MR, Huang M, Pencina M, Mark DB, Heitner JF, Fordyce CB, Pellikka PA, Tardif JC, Budoff M, Nahhas G, Chow B, Kosinski AS, Lee KL, Douglas PS; PROMISE Investigators. Prognostic Value of Noninvasive Cardiovascular Testing in Patients With Stable Chest Pain: Insights From the PROMISE Trial (Prospective Multicenter Imaging Study for Evaluation of Chest Pain). *Circulation. 2017 Jun 13;135(24):2320-32. doi: 10.1161/CIRCULATIONAHA.116.024360. Epub 2017 Apr 7.*
- Hozumi T, Yoshida K, Akasaka T, Asami Y, Kanzaki Y, Ueda Y, Yamamuro A, Takagi T, Yoshikawa J. Value of acceleration flow and the prestenotic to stenotic coronary flow velocity ratio by transthoracic color Doppler echocardiography in noninvasive diagnosis of restenosis after percutaneous transluminal coronary angioplasty. J Am Coll Cardiol. 2000 Jan;35(1):164-8.
- Hozumi T, Yoshida K, Akasaka T, Asami Y, Ogata Y, Takagi T, Kaji S, Kawamoto T, Ueda Y, Morioka S. Noninvasive assessment of coronary flow velocity and coronary flow velocity reserve in the left anterior descending coronary artery by Doppler echocardiography: comparison with invasive technique. J Am Coll Cardiol, 32 (1998), pp. 1251-9
- Hozumi T, Yoshida K, Ogata Y, Akasaka T, Asami Y, Takagi T, Morioka S. Noninvasive assessment of significant left anterior descending coronary artery stenosis by coronary flow velocity reserve with transthoracic color Doppler echocardiography. *Circulation. 1998 Apr 28*;97(16):1557-62.
- Hurlock GS, Higashino H, Mochizuki T. History of cardiac computed tomography: single to 320detector row multislice computed tomography. Int J Cardiovasc Imaging. 2009 Apr;25 Suppl 1:31-42. doi: 10.1007/s10554-008-9408-z. Epub 2009 Jan 15. Review.
- Hutchins GD, Schwaiger M, Rosenspire KC, Krivokapich J, Schelbert H, Kuhl DE. Noninvasive quantification of regional blood flow in the human heart using N-13 ammonia and dynamic positron emission tomographic imaging. *J Am Coll Cardiol.* 1990;15:1032-42
- Hutton BF. The origins of SPECT and SPECT/CT. Eur J Nucl Med Mol Imaging. 2014 May;41 Suppl 1:S3-16. doi: 10.1007/s00259-013-2606-5. Epub 2013 Nov 12. Review
- Jaarsma C, Leiner T, Bekkers SC, Crijns HJ, Wildberger JE, Nagel E, Nelemans PJ, Schalla S. Diagnostic performance of noninvasive myocardial perfusion imaging using single-photon emission computed tomography, cardiac magnetic resonance, and positron emission tomography imaging for the detection of obstructive coronary artery disease: a meta-analysis. J Am Coll Cardiol. 2012 May 8;59(19):1719-28. doi: 10.1016/j.jacc.2011.12.040.
- Javadi M, Mahesh M, McBride G, Voicu C, Epley W, Merrill J, Bengel FM. Lowering radiation dose for integrated assessment of coronary morphology and physiology: first experience with step-andshoot CT angiography in a rubidium 82 PET-CT protocol. J Nucl Cardiol. 2008;15:783-90.
- Johnson NP, Gould KL. Integrating noninvasive absolute flow, coronary flow reserve, and ischemic thresholds into a comprehensive map of physiological severity. *JACC Cardiovasc Imaging. 2012* Apr;5(4):430-40. doi: 10.1016/j.jcmg.2011.12.014.
- Kajander SA, Joutsiniemi E, Saraste M, Pietilä M, Ukkonen H, Saraste A, Sipilä HT, Teräs M, Mäki M, Airaksinen J, Hartiala J, Knuuti J. Clinical value of absolute quantification of myocardial perfusion with (15)O-water in coronary artery disease. *Circ Cardiovasc Imaging. 2011 Nov;4(6):678-84. doi:* 10.1161/CIRCIMAGING.110.960732. Epub 2011 Sep 16.
- Kajander S, Ukkonen H, Sipila H, Teras M, Knuuti J. Low radiation dose imaging of myocardial perfusion and coronary angiography with a hybrid PET/CT scanner. *Clin Physiol Funct Imaging.* 2009;29:81-8.
- Kenny A, Shapiro LM. Transthoracic high-frequency two-dimensional echocardiography, Doppler and color flow mapping to determine anatomy and blood flow patterns in the distal left anterior descending coronary artery. *Am J Cardiol. 1992 May 15;69(16):1265-8*.

- Kern MJ, Lerman A, Bech JW, de Bruyne B, Eeckhout E, Fearon WF, Higano ST, Lim MJ, Meuwissen M, Piek JJ, Pijls NH, Siebes M, Spaan JA ; American Heart Association Committee on Diagnostic and Interventional Cardiac Catheterization, Council on Clinical Cardiology. Physiological assessment of coronary artery disease in the cardiac catheterization laboratory: a scientific statement from the American Heart Association Committee on Diagnostic and Interventional Cardiac Catheterization Committee on Diagnostic and Interventional Cardiac Catheterization Committee on Diagnostic and Interventional Cardiac Catheterization, Council on Clinical Cardiology. *Physiology*. J 21-41
- King SB 3rd, Schlumpf M. "Ten-year completed follow-up of percutaneous transluminal coronary angioplasty: the early Zurich experience". J Am Coll Cardiol. 22(2):353–60.(1993) doi:10.1016/0735-1097(93)90037-2. PMID 8335804.
- Knuuti J, Ballo H, Juarez-Orozco LE, Saraste A, Kolh P, Rutjes AWS, Jüni P, Windecker S, Bax JJ, Wijns W. The performance of non-invasive tests to rule-in and rule-out significant coronary artery stenosis in patients with stable angina: a meta-analysis focused on post-test disease probability. *Eur Heart J.* 2018 Sep 14;39(35):3322-30. doi: 10.1093/eurheartj/ehy267
- Knuuti J, Kajander S, Mäki M, Ukkonen H. Quantification of myocardial blood flow will reform the detection of CAD. J Nucl Cardiol. 2009 Jul-Aug; 16(4):497-506. doi: 10.1007/s12350-009-9101-1. Epub 2009 Jun 3.
- Knuuti J, Saraste A. Advances in clinical application of quantitative myocardial perfusion imaging. J Nucl Cardiol. 2012 Aug;19(4):643-6. doi: 10.1007/s12350-012-9530-0.
- Koepfli P, Hany TF, Wyss CA, Namdar M, Burger C, Konstantinidis AV, Berthold T, Von Schulthess GK, Kaufmann PA. CT attenuation correction for myocardial perfusion quantification using a PET/CT hybrid scanner. *J Nucl Med. 2004 Apr;45(4):537-42.*
- Kovanen PT, Kardiologia, 3. painos, 2016
- Krzanowski M, Bodzoń W, Brzostek T, Nizankowski R, Szczeklik A. Value of transthoracic echocardiography for the detection of high-grade coronary artery stenosis: prospective evaluation in 50 consecutive patients scheduled for coronary angiography. J Am Soc Echocardiogr. 2000 Dec;13(12):1091-9.
- Krzanowski M, Bodzoń W, Dimitrow PP. Imaging of all three coronary arteries by transthoracic echocardiography. An illustrated guide. *Cardiovasc Ultrasound. 2003 Nov 17;1:16.*
- Lautamaki R, George RT, Kitagawa K, Higuchi T, Merrill J, Voicu C, Di Paula A, Nekolla SG, Lima JA, Lardo AC, Bengel FM. Rubidium-82 PET-CT for quantitative assessment of myocardial blood flow: validation in a canine model of coronary artery stenosis. *Eur J Nucl Med Mol Imaging.* 2009;36:576-86.
- Lortie M, Beanlands RS, Yoshinaga K, Klein R, Dasilva JN, DeKemp RA. Quantification of myocardial blood flow with 82-Rb dynamic PET imaging. *Eur J Nucl Med Mol Imaging.* 2007;34:1765-74.
- Maaniitty T, Stenström I, Bax JJ, Uusitalo V, Ukkonen H, Kajander S, Mäki M, Saraste A, Knuuti J. Prognostic Value of Coronary CT Angiography With Selective PET Perfusion Imaging in Coronary Artery Disease. JACC: Cardiovascular Imaging, Volume 10, Issue 11, 2017, pp. 1361-70
- Maddahi J, Packard RRS. Cardiac PET Perfusion Tracers: Current Status and Future Directions. Seminars in Nuclear Medicine, Volume 44, Issue 5, 2014, pp. 333-43
- Mancini GBJ, Hartigan PM, Shaw LJ, Berman DS, Hayes SW, Bates ER, Maron DJ, Teo K, Sedlis SP, Chaitman BR, Weintraub WS, Spertus JA, Kostuk WJ, Dada M, Booth DC, Boden WE. Predicting outcome in the COURAGE trial (Clinical Outcomes Utilizing Revascularization and Aggressive Drug Evaluation): coronary anatomy versus ischemia. JACC Cardiovasc Interv. 2014 Feb;7(2):195-201. doi: 10.1016/j.jcin.2013.10.017. Epub 2014 Jan 15
- Mark DB, Shaw L, Harrell FE, Hlatky MA, Lee KL, Bengtson JR, McCants CB, Califf RM, Pryor DB. Prognostic value of a treadmill exercise score in outpatients with suspected coronary artery disease. N Engl J Med 1991;325:849–853.
- Matsumura Y, Hozumi T, Watanabe H, Fujimoto K, Sugioka K, Takemoto Y, Shimada K, Muro T, Yoshiyama M, Takeuchi K, Yoshikawa J. Cut-off value of coronary flow velocity reserve by transthoracic Doppler echocardiography for diagnosis of significant left anterior descending artery stenosis in patients with coronary risk factors. *Am J Cardiol. 2003 Dec 15;92(12):1389-93*.
- McGinn AL, White CW, Wilson RF. Interstudy variability of coronary flow reserve. Influence of heart rate, arterial pressure, and ventricular preload. *Circulation. 1990 Apr;81(4):1319-30.*

- Meijboom WB, Meijs MF, Schuijf JD, Cramer MJ, Mollet NR, van Mieghem CA, Nieman K, van Werkhoven JM, Pundziute G, Weustink AC, de Vos AM, Pugliese F, Rensing B, Jukema JW, Bax JJ, Prokop M, Doevendans PA, Hunink MG, Krestin GP, de Feyter PJ. Diagnostic accuracy of 64slice computed tomography coronary angiography: a prospective, multicenter, multivendor study. J Am Coll Cardiol. 2008 Dec 16;52(25):2135-44. doi: 10.1016/j.jacc.2008.08.058.
- Meijboom WB, Van Mieghem CAG, van Pelt N, Weustink A, Pugliese F, Mollet NR, Boersma E, Regar E, van Geuns RJ, de Jaegere PJ, Serruys PW, Krestin GP, de Feyter PJ. Comprehensive assessment of coronary artery stenosis: computed tomography coronary angiography versus conventional coronary angiography and correlation with fractional flow reserve in patients with stable angina. J Am Coll Cardiol. 2008;52:636-43.
- Melikian N, De Bondt P, Tonino P, De Winter O, Wyffels E, Bartunek J, Heyndrickx GR, Fearon WF, Pijls NH, Wijns W, De Bruyne B. Fractional flow reserve and myocardial perfusion imaging in patients with angiographic multivessel coronary artery disease. JACC Cardiovasc Interv. 2010 Mar;3(3):307-14. doi: 10.1016/j.jcin.2009.12.010.
- Mieres JH, Shaw LJ, Arai A, Budoff MJ, Flamm SD, Hundley WG, Marwick TH, Mosca L, Patel AR, Quinones MA, Redberg RF, Taubert KA, Taylor AJ, Thomas GS, Wenger NK; Cardiac Imaging Committee, Council on Clinical Cardiology, and the Cardiovascular Imaging and Intervention Committee, Council on Cardiovascular Radiology and Intervention, American Heart Association. Role of noninvasive testing in the clinical evaluation of women with suspected coronary artery disease: Consensus statement from the Cardiac Imaging Committee, Council on Clinical Cardiology, and Intervention Committee, Council on Clinical Cardiovascular Imaging and Intervention Committee, Council on Clinical Cardiology, and the Cardiovascular Imaging and Intervention Committee, Council on Cardiovascular Radiology and Intervention, American Heart Association. 2005 Feb 8;111(5):682-96. Epub 2005 Feb 1
- Miller JM, Rochitte CE, Dewey M, Arbab-Zadeh A, Niinuma H, Gottlieb I, Paul N, Clouse ME, Shapiro EP, Hoe J, Lardo AC, Bush DE, de Roos A, Cox C, Brinker J, Lima JA. Diagnostic performance of coronary angiography by 64-row CT. *N Engl J Med.* 2008;359:2324-36.
- Montalescot G, Sechtem U, Achenbach S, Andreotti F, Arden C, Budaj A, Bugiardini R, Crea F, Cuisset T, Di Mario C, Ferreira JR, Gersh BJ, Gitt AK, Hulot JS, Marx N, Opie LH, Pfisterer M, Prescott E, Ruschitzka F, Sabaté M, Senior R, Taggart DP, van der Wall EE, Vrints CJ; ESC Committee for Practice Guidelines, Zamorano JL, Achenbach S, Baumgartner H, Bax JJ, Bueno H, Dean V, Deaton C, Erol C, Fagard R, Ferrari R, Hasdai D, Hoes AW, Kirchhof P, Knuuti J, Kolh P, Lancellotti P, Linhart A, Nihoyannopoulos P, Piepoli MF, Ponikowski P, Sirnes PA, Tamargo JL, Tendera M, Torbicki A, Wijns W, Windecker S; Document Reviewers, Knuuti J, Valgimigli M, Bueno H, Claeys MJ, Donner-Banzhoff N, Erol C, Frank H, Funck-Brentano C, Gaemperli O, Gonzalez-Juanatey JR, Hamilos M, Hasdai D, Husted S, James SK, Kervinen K, Kolh P, Kristensen SD, Lancellotti P, Maggioni AP, Piepoli MF, Pries AR, Romeo F, Rydén L, Simoons ML, Sirnes PA, Steg PG, Timmis A, Wijns W, Windecker S, Yildirir A, Zamorano JL. ESC guidelines on the management of stable coronary artery disease: the Task Force on the management of stable coronary artery disease of the European Society of Cardiology. *Eur Heart J. 2013 Oct;34(38):2949-3003. doi: 10.1093/eurheartj/eht296. Epub 2013 Aug 30.2013 ESC*
- Morise AP, Diamond GA. Comparison of the sensitivity and specificity of exercise electrocardiography in biased and unbiased populations of men and women. *Am Heart J.* 1995 Oct;130(4):741-7.
- Morita K, Inoue T, Okamoto S, Hirata K, Tamaki N. Clinical value of 13N-ammonia PET in assessment of cardiac disease: a meta-analyses [in Japanese]. *Kaku Igaku. 2007;44:365-372*.
- Moss AJ, Williams MC, Newby DE, Nicol ED. The Updated NICE Guidelines: Cardiac CT as the First-Line Test for Coronary Artery Disease. *Curr Cardiovasc Imaging Rep.* 2017;10(5):15. doi: 10.1007/s12410-017-9412-6. *Epub 2017 Mar 27. Review*
- Mowatt G, Cook JA, Hillis GS, Walker S, Fraser C, Jia X, Waugh N. 64-Slice computed tomography angiography in the diagnosis and assessment of coronary artery disease: systematic review and meta-analysis. *Heart. 2008 Nov*;94(11):1386-93. doi: 10.1136/hrt.2008.145292. Epub 2008 Jul 31.
- Murthy VL, Naya M, Foster CR, Hainer J, Gaber M, Di Carli G, Blankstein R, Dorbala S, Sitek A, Pencina MJ, Di Carli MF. Improved cardiac risk assessment with noninvasive measures of

coronary flow reserve. *Circulation.* 2011 Nov 15;124(20):2215-24. doi: 10.1161/CIRCULATIONAHA.111.050427. Epub 2011 Oct 17.

- Muzik O, Duvernoy C, Beanlands RS, Sawada S, Dayanikli F, Wolfe ER Jr, Schwaiger M. Assessment of diagnostic performance of quantitative flow measurements in normal subjects and patients with angiographically documented coronary artery disease by means of nitrogen-13 ammonia and positron emission tomography. *J Am Coll Cardiol. 1998 Mar 1;31(3):534-40.*
- Namdar M, Hany TF, Koepfli P, Siegrist PT, Burger C, Wyss CA, Luscher TF, von Schulthess GK, Kaufmann PA. Integrated PET/CT for the assessment of coronary artery disease: a feasibility study. *J Nucl Med.* 2005 Jun;46(6):930-5.
- Nandalur KR, Dwamena BA, Choudhri AF, Nandalur SR, Reddy P, Carlos RC. Diagnostic performance of positron emission tomography in the detection of coronary artery disease: a meta-analysis. *Acad Radiol. 2008 Apr;15(4):444-51. doi: 10.1016/j.acra.2007.08.012*
- Naya M, Murthy VL, Taqueti VR, Foster CR, Klein J, Garber M, et al. Preserved coronary flow reserve effectively excludes high-risk coronary artery disease on angiography. J Nucl Med 2014;55:248-55.
- Neglia D, Michelassi C, Trivieri MG, Sambuceti G, Giorgetti A, Pratali L, Gallopin M, Salvadori P, Sorace O, Carpeggiani C, Poddighe R, L'Abbate A, Parodi O. Prognostic role of myocardial blood flow impairment in idiopathic left ventricular dysfunction. *Circulation. 2002 Jan 15;105(2):186-93.*
- Nekolla SG, Reder S, Saraste A, Higuchi T, Dzewas G, Preissel A, Huisman M, Poethko T, Schuster T, Yu M, Robinson S, Casebier D, Henke J, Wester HJ, Schwaiger M. Evaluation of the novel myocardial perfusion positron-emission tomography tracer 18F-BMS-747158-02: comparison to 13N-ammonia and validation with microspheres in a pig model. *Circulation. 2009 May* 5;119(17):2333-42. doi: 10.1161/CIRCULATIONAHA.108.797761. Epub 2009 Apr 20.
- Nesterov SV, Han C, Mäki M, Kajander S, Naum AG, Helenius H, Lisinen I, Ukkonen H, Pietilä M, Joutsiniemi E, Knuuti J. Myocardial perfusion quantitation with 15O-labelled water PET: high reproducibility of the new cardiac analysis software (Carimas). Eur J Nucl Med Mol Imaging. 2009 Oct;36(10):1594-602. doi: 10.1007/s00259-009-1143-8. Epub 2009 Apr 30. Erratum in: Eur J Nucl Med Mol Imaging. 2010 Apr;37(4):832.
- Newby D, Williams M, Hunter A, Pawade T, Shah A, Newby D, Flapan A, Forbes J, Hargreaves A, Leslie S, Lewis S, McKillop G, McLean S, Reid J, Spratt J, Uren N, Timmis A, Berry C, Boon N, Clark L, Craig P, Barlow T, Flather M, Forbes J, Lewis S, McCormack C, McLean S, Newby D, Roditi G, van Beek E, Williams M, Hunter A, Shepherd S, Bucukoglu M, Lewis S, Assi V, Parker R, Krishan A, McCormack C, Wee F, Wackett A, Walker A, Milne L, Oatey K, Neary P, Donaldson G, Fairbairn T, Fotheringham M, Hall F, Hargreaves A, Spratt J, Glen S, Perkins S, Taylor F, Cram L, Beveridge C, Cairns A, Dougherty F, Eteiba H, Rae A, Robb K, Crawford W, Clarkin P, Lennon E, Houston G, Pringle S, Ramkumar PG, Sudarshan T, Fogarty Y, Barrie D, Bissett K, Dawson A, Dundas S, Letham D, O'Neill L, Ritchie V, Weir-McCall J, Dougall H, Ahmed F, Cormack A, Findlay I, Hood S, Murphy C, Peat E, McCabe L, McCubbin M, Allen B, van Beek E, Behan M, Bertram D, Brian D, Cowan A, Cruden N, Denvir M, Dweck M, Flint L, Flapan A, Fyfe S, Grubb N, Keanie C, Lang C, MacGillivray T, MacLachlan D, MacLeod M, Mirsadraee S, Morrison A, Mills N, Northridge D, Phillips A, Queripel L, Reid J, Uren N, Weir N, Jacob A, Bett F, Divers F, Fairley K, Keegan E, White T, Fowler J, Gemmill J, McGowan J, Henry M, Francis M, Sandeman D, Dinnel L, Newby D, Bloomfield P, Denvir M, Henriksen P, MacLeod D, Morrison A, Berry C, Mangion K, Mordi I, Roditi G, Tzemos N, Connolly E, Boylan H, Brown A, Farrell L, Frood A, Glover C, Johnstone J, Lanaghan K, McGlynn D, McGregor L, McLennan E, Murdoch L, Paterson V, Teyhan F, Teenan M, Woodward R, Steedman T. SCOT-HEART investigators. CT coronary angiography in patients with suspected angina due to coronary heart disease (SCOT-HEART): an open-label, parallelgroup, multicentre trial. Lancet. 2015 Jun 13;385(9985):2383-91. doi: 10.1016/S0140-6736(15)60291-4. Epub 2015 Mar 15.
- Newby DE, Adamson PD, Berry C, Boon NA, Dweck MR, Flather M, Forbes J, Hunter A, Lewis S, MacLean S, Mills NL, Norrie J, Roditi G, Shah AS V, Timmis AD, Beek EJR van, Williams MC, SCOT-HEART Investigators. Coronary CT Angiography and 5-Year Risk of Myocardial Infarction. N Engl J Med 2018;379:924–933.

- Nieman K, Cademartiri F, Lemos PA, Raaijmakers R, Pattynama PM, de Feyter PJ. Reliable noninvasive coronary angiography with fast submillimeter multislice spiral computed tomography. *Circulation* 2002 Oct 15;106(16):2051-4.
- van Nunen LX, Zimmermann FM, Tonino PA, Barbato E, Baumbach A, Engstrøm T, Klauss V, MacCarthy PA, Manoharan G, Oldroyd KG, Ver Lee PN, Van't Veer M, Fearon WF, De Bruyne B, Pijls NH; FAME Study Investigators. Fractional flow reserve versus angiography for guidance of PCI in patients with multivessel coronary artery disease (FAME): 5-year follow-up of a randomised controlled trial. *Lancet. 2015 Nov 7;386(10006):1853-60. doi: 10.1016/S0140-6736(15)00057-4. Epub 2015 Aug 30.*
- Okin PM, Kligfield P. Gender-specific criteria and performance of the exercise electrocardiogram. *Circulation.* 1995 Sep 1;92(5):1209-16.
- Otsuka R, Watanabe H, Hirata K, Tokai K, Muro T, Hozumi T, Yoshiyama M, Yoshikawa J. A novel technique to detect total occlusion in the right coronary artery using retrograde flow by transthoracic Doppler echocardiography. *J Am Soc Echocardiogr. 2005 Jul;18(7):704-9.*
- Ozdemir M, Yazici GE, Turkoglu S, Timurkaynak T, Cengel A. Metoprolol does not effect myocardial fractional flow reserve in patients with intermediate coronary stenoses. *Int Heart J. 2007 Jul;*48(4):477-83.
- Parkash R, deKemp RA, Ruddy TD, Kitsikis A, Hart R, Beauchesne L, Williams K, Davies RA, Labinaz M, Beanlands RS. Potential utility of rubidium 82 PET quantification in patients with 3-vessel coronary artery disease. J Nucl Cardiol. 2004 Jul-Aug;11(4):440-9.
- Piepoli MF, Hoes AW, Agewall S, Albus C, Brotons C, Catapano AL, Cooney MT, Corrà U, Cosyns B, Deaton C, Graham I, Hall MS, Hobbs FD, Løchen ML, Löllgen H, Marques-Vidal P, Perk J, Prescott E, Redon J, Richter DJ, Sattar N, Smulders Y, Tiberi M, van der Worp HB, van Dis I, Verschuren WM; Additional Contributor: Simone Binno (Italy); Document Reviewers:, De Backer G, Roffi M, Aboyans V, Bachl N, Bueno H, Carerj S, Cho L, Cox J, De Sutter J, Egidi G, Fisher M, Fitzsimons D, Franco OH, Guenoun M, Jennings C, Jug B, Kirchhof P, Kotseva K, Lip GY, Mach F, Mancia G, Bermudo FM, Mezzani A, Niessner A, Ponikowski P, Rauch B, Rydén L, Stauder A, Turc G, Wiklund O, Windecker S, Zamorano JL. 2016 European Guidelines on cardiovascular disease prevention in clinical practice: The Sixth Joint Task Force of the European Society of Cardiology and Other Societies on Cardiovascular Disease Prevention in Clinical Practice (constituted by representatives of 10 societies and by invited experts): Developed with the special contribution of the European Association for Cardiovascular Prevention & Rehabilitation (EACPR). *Eur J Prev Cardiol. 2016 Jul;23(11):NP1-NP96. doi: 10.1177/2047487316653709. Epub 2016 Jun 27.*
- Pijls NH. Optimum guidance of complex PCI by coronary pressure measurement. *Heart. 2004;90:1085-93.*
- Pijls NH, de Bruyne B, Peels K, Van Der Voort PH, Bonnier HJ, Bartunek JKJ, Koolen JJ. Measurement of fractional flow reserve to assess the functional severity of coronary-artery stenosis. N Engl J Med. 1996;334:1703-8.
- Pijls NH, van Gelder B, van der Voort P, Peels K, Bracke FA, Bonnier HJ, el Gamal MI. Fractional flow reserve. A useful index to evaluate the influence of an epicardial coronary stenosis on myocardial blood flow. *Circulation. 1995 Dec 1;92(11): 3183–93.*
- Pijls NH, van Schaardenburgh P, Manoharan G, Boersma E, Bech JW, van't Veer M, Bär F, Hoorntje J, Koolen J, Wijns W, de Bruyne B. Percutaneous coronary intervention of functionally nonsignificant stenosis: 5-year follow-up of the DEFER Study. J Am Coll Cardiol. 2007 May 29;49(21):2105-11. Epub 2007 May 17.
- Pijls NH, van Son JA, Kirkeeide RL, De Bruyne B, Gould KL. Experimental basis of determining maximum coronary, myocardial, and collateral blood flow by pressure measurements for assessing functional stenosis severity before and after percutaneous transluminal coronary angioplasty. *Circulation.* 1993 Apr;87(4):1354-67.
- Pizzuto F, Voci P, Bartolomucci F, Puddu PE, Strippoli G, Broglia L, Rossi P. Usefulness of coronary flow reserve measured by echocardiography to improve the identification of significant left

anterior descending coronary artery stenosis assessed by multidetector computed tomography. *Am J Cardiol. 2009 Sep 1;104(5):657-64. doi: 10.1016/j.amjcard.2009.04.044. Epub 2009 Jun 24.* 

- Pradhan R, Chaudhary A, Donato AA. Predictive accuracy of ST depression during rapid atrial fibrillation on the presence of obstructive coronary artery disease. *Am J Emerg Med.* 2012 Sep;30(7):1042-7. doi: 10.1016/j.ajem.2011.06.027. Epub 2011 Aug 19.
- Pryor DB, Harrell FE Jr, Lee KL, Califf RM, Rosati RA. Estimating the likelihood of significant coronary artery disease. *Am J Med* 1983;75:771-80.
- Raff GL, Gallagher MJ, O'Neill WW, Goldstein JA. Diagnostic accuracy of noninvasive coronary angiography using 64-slice spiral computed tomography. *J Am Coll Cardiol. 2005 Aug 2;46(3):552-7*.
- Radiation dose to patients from radiopharmaceuticals: recalculated data for frequently used radiopharmaceuticals (addendum 2 to ICRP publication 53). *Ann ICRP. 1998;28:1-126*.
- Rizvi A, Han D, Danad I, Ó Hartaigh B, Lee JH, Gransar H, Stuijfzand WJ, Roudsari HM, Park MW, Szymonifka J, Chang HJ, Jones EC, Knaapen P, Lin FY, Min JK, Peña JM. Diagnostic Performance of Hybrid Cardiac Imaging Methods for Assessment of Obstructive Coronary Artery Disease Compared With Stand-Alone Coronary Computed Tomography Angiography: A Meta-Analysis. JACC Cardiovasc Imaging. 2018 Apr;11(4):589-599. doi: 10.1016/j.jcmg.2017.05.020. Epub 2017 Aug 16
- Rossen JD, Winniford MD. Effect of increases in heart rate and arterial pressure on coronary flow reserve in humans. J Am Coll Cardiol. 1993 Feb;21(2):343-8.
- Sampson UK, Dorbala S, Limaye A, Kwong R, Di Carli MF. Diagnostic accuracy of rubidium-82 myocardial perfusion imaging with hybrid positron emission tomography/computed tomography in the detection of coronary artery disease. J Am Coll Cardiol. 2007 Mar 13;49(10):1052-8. Epub 2007 Feb 26.
- Saraste A, Kajander S, Han C, Nesterov SV, Knuuti J. PET: is myocardial flow quantification a clinical reality? *J Nucl Cardiol.* 2012;19:1044-59.
- Saraste M, Koskenvuo JW, Mikkola J, Pelttari L, Toikka JO, Hartiala JJ. Technical achievement: transthoracic Doppler echocardiography can be used to detect LAD restenosis after coronary angioplasty. *Clin Physiol. 2000 Nov;20(6):428-33*
- Saraste M, Vesalainen RK, Ylitalo A, Saraste A, Koskenvuo JW, Toikka JO, Vaittinen MA, Hartiala JJ, Airaksinen KE. Transthoracic Doppler echocardiography as a noninvasive tool to assess coronary artery stenoses--a comparison with quantitative coronary angiography. J Am Soc Echocardiogr. 2005 Jun;18(6):679-85.
- Schenker MP, Dorbala S, Hong EC, Rybicki FJ, Hachamovitch R, Kwong RY, Di Carli MF. Interrelation of coronary calcification, myocardial ischemia, and outcomes in patients with intermediate likelihood of coronary artery disease: a combined positron emission tomography/ computed tomography study. *Circulation.* 2008;117:1693-1700.
- Schindler TH, Schelbert HR, Quercioli A, Dilsizian V. Cardiac PET imaging for the detection and monitoring of coronary artery disease and microvascular health. J Am Coll Cardiol Img. 2010;3:623-40.
- Sara Seitun, Cecilia De Lorenzi, Filippo Cademartiri, Angelo Buscaglia, Nicole Travaglio, Manrico Balbi, Gian Paolo Bezante. CT Myocardial Perfusion Imaging: A New Frontier in Cardiac Imaging. Biomed Res Int. 2018; 2018: 7295460. Published online 2018 Oct 14. doi: 10.1155/2018/7295460
- Sevag Packard RR, Dong Li, Matthew J. Budoff, Ronald P. Karlsberg. Fractional flow reserve by computerized tomography and subsequent coronary revascularization. *Eur Heart J Cardiovasc Imaging.* 2017 Feb; 18(2): 145–152. Published online 2016 Jul 28. doi: 10.1093/ehjci/jew148
- Shaw LJ, Hage FG, Berman DS, Hachamovitch R, Iskandrian A. Prognosis in the era of comparative effectiveness research: where is nuclear cardiology now and where should it be? J Nucl Cardiol. 2012 Oct;19(5):1026-43. doi: 10.1007/s12350-012-9593-y. Review. No abstract available. Erratum in: J Nucl Cardiol. 2012 Oct;19(5):1092-3.
- Sicari R, Nihoyannopoulos P, Evangelista A, Kasprzak J, Lancellotti P, Poldermans D, Voigt J-U, Zamorano JL. Stress Echocardiography Expert Consensus Statement--Executive Summary:

European Association of Echocardiography (EAE) (a registered branch of the ESC). Eur Heart J 2009;30:278–289.

- Takx RA, Blomberg BA, El Aidi H, Habets J, de Jong PA, Nagel E, Hoffmann U, Leiner T. Diagnostic accuracy of stress myocardial perfusion imaging compared to invasive coronary angiography with fractional flow reserve meta-analysis. *Circ Cardiovasc Imaging. 2015 Jan;8(1). pii: e002666. doi:* 10.1161/CIRCIMAGING.114.002666. Review.
- Tavakol M, Ashraf S, Brener SJ. Risks and complications of coronary angiography: a comprehensive review. *Glob J Health Sci. 2012 Jan 1;4(1):65-93. doi: 10.5539/gjhs.v4n1p65*
- Thygesen K, Alpert JS, Jaffe AS, Simoons ML, Chaitman BR, White HD; Joint ESC/ACCF/AHA/WHF Task Force for the Universal Definition of Myocardial Infarction, Katus HA, Lindahl B, Morrow DA, Clemmensen PM, Johanson P, Hod H, Underwood R, Bax JJ, Bonow RO, Pinto F, Gibbons RJ, Fox KA, Atar D, Newby LK, Galvani M, Hamm CW, Uretsky BF, Steg PG, Wijns W, Bassand JP, Menasché P, Ravkilde J, Ohman EM, Antman EM, Wallentin LC, Armstrong PW, Simoons ML, Januzzi JL, Nieminen MS, Gheorghiade M, Filippatos G, Luepker RV, Fortmann SP, Rosamond WD, Levy D, Wood D, Smith SC, Hu D, Lopez-Sendon JL, Robertson RM, Weaver D, Tendera M, Bove AA, Parkhomenko AN, Vasilieva EJ, Mendis S. Third universal definition of 2012 myocardial infarction. Circulation. Oct 16;126(16):2020-35. doi: 10.1161/CIR.0b013e31826e1058. Epub 2012 Aug 24.
- Tonino PA, De Bruyne B, Pijls NH, Siebert U, Ikeno F, van' t Veer M, Klauss V, Manoharan G, Engstrøm T, Oldroyd KG, Ver Lee PN, MacCarthy PA, Fearon WF; FAME Study Investigators. Fractional flow reserve versus angiography for guiding percutaneous coronary intervention. N Engl J Med. 2009 Jan 15;360(3):213-24. doi: 10.1056/NEJMoa0807611.
- Tonino PA, Fearon WF, De Bruyne B, Oldroyd KG, Leesar MA, Ver Lee PN, Maccarthy PA, Van't Veer M, Pijls NH. Angiographic versus functional severity of coronary artery stenoses in the FAME study fractional flow reserve versus angiography in multivessel evaluation. J Am Coll Cardiol. 2010 Jun 22;55(25):2816-21. doi: 10.1016/j.jacc.2009.11.096.
- Tweet MS, Arruda-Olson AM, Anavekar NS, Pellikka PA. Stress echocardiography: what is new and how does it compare with myocardial perfusion imaging and other modalities? *Curr Cardiol Rep.* 2015 Jun;17(6):43. doi: 10.1007/s11886-015-0600-1.
- Uren NG, Melin JA, De Bruyne B, Wijns W, Baudhuin T, Camici PG. Relation between myocardial blood flow and the severity of coronary-artery stenosis. *N Engl J Med.* 1994 Jun 23;330(25):1782-8.
- Vegsundvåg J, Holte E, Wiseth R, Hegbom K, Hole T. Transthoracic echocardiography for imaging of the different coronary artery segments: a feasibility study. *Cardiovasc Ultrasound. 2009 Dec 22;7:58. doi: 10.1186/1476-7120-7-58.*
- Verberne HJ, Acampa W, Anagnostopoulos C, Ballinger J, Bengel F, Bondt P De, Buechel RR, Cuocolo A, Eck-Smit BLF van, Flotats A, Hacker M, Hindorf C, Kaufmann PA, Lindner O, Ljungberg M, Lonsdale M, Manrique A, Minarik D, Scholte AJHA, Slart RHJA, Trägårdh E, Wit TC de, Hesse B, European Association of Nuclear Medicine (EANM). EANM procedural guidelines for radionuclide myocardial perfusion imaging with SPECT and SPECT/CT: 2015 revision. *Eur J Nucl Med Mol Imaging 2015;42:1929–1940. PMID:26290421*
- Watanabe N, Akasaka T, Yamaura Y, Akiyama M, Koyama Y, Kamiyama N, Neishi Y, Kaji S, Saito Y, Yoshida K. Noninvasive detection of total occlusion of the left anterior descending coronary artery with transthoracic Doppler echocardiography. J Am Coll Cardiol. 2001 Nov 1;38(5):1328-32.
- Wener J, Sandberg AA, Scherlis L, Dvordin J, Master AM. The electrocardiographic response to the standard 2-step exercise test. *Can Med Assoc J. 1953 Apr;68(4):368-74.*
- Windecker S, Kolh P, Alfonso F, Collet JP, Cremer J, Falk V, Filippatos G, Hamm C, Head SJ, Jüni P, Kappetein AP, Kastrati A, Knuuti J, Landmesser U, Laufer G, Neumann FJ, Richter DJ, Schauerte P, Sousa Uva M, Stefanini GG, Taggart DP, Torracca L, Valgimigli M, Wijns W, Witkowski A. Zamorano JL, Achenbach S, Baumgartner H, Bax JJ, Bueno H, Dean V, Deaton C, Erol C, Fagard R, Ferrari R, Hasdai D, Hoes AW, Kirchhof P, Knuuti J, Kolh P, Lancellotti P, Linhart A, Nihoyannopoulos P, Piepoli MF, Ponikowski P, Sirnes PA, Tamargo JL, Tendera M, Torbicki A, Wijns W, Windecker S, Sousa Uva M, Achenbach S, Pepper J, Anyanwu A, Badimon L, Bauersachs J, Baumbach A, Beygui F, Bonaros N, De Carlo M, Deaton C, Dobrev D, Dunning J, Eeckhout E,

Gielen S, Hasdai D, Kirchhof P, Luckraz H, Mahrholdt H, Montalescot G, Paparella D, Rastan AJ, Sanmartin M, Sergeant P, Silber S, Tamargo J, Ten Berg J, Thiele H, van Geuns RJ, Wagner HO, Wassmann S, Wendler O, Zamorano JL, Weidinger F, Ibrahimov F, Legrand V, Terzic I, Postadzhiyan A, Skoric B, Georgiou GM, Zelizko M, Junker A, Eha J, Romppanen H, Bonnet JL, Aladashvili A, Hambrecht R, Becker D, Gudnason T, Segev A, Bugiardini R, Sakhov O, Mirrakhimov A, Pereira B, Felice H, Trovik T, Dudek D, Pereira H, Nedeljkovic MA, Hudec M, Cequier A, Erlinge D, Roffi M, Kedev S, Addad F, Yildirir A, Davies J. 2014 ESC/EACTS Guidelines on myocardial revascularization: The Task Force on Myocardial Revascularization of the European Society of Cardiology (ESC) and the European Association for Cardio-Thoracic Surgery (EACTS)Developed with the special contribution of the European Association of Percutaneous Cardiovascular Interventions (EAPCI). *Eur Heart J. 2014 Oct* 1;35(37):2541-619. doi: 10.1093/eurheartj/ehu278. Epub 2014 Aug 29.

- Williams MC, Hunter A, Shah AS, Assi V, Lewis S, Smith J, Berry C, Boon NA, Clark E, Flather M, Forbes J, McLean S, Roditi G, van Beek EJ, Timmis AD, Newby DE; SCOT-HEART Investigators Use of Coronary Computed Tomographic Angiography to Guide Management of Patients With Coronary Disease. J Am Coll Cardiol. 2016 Apr 19;67(15):1759-68. doi: 10.1016/j.jacc.2016.02.026
- Wilson RF, Wyche K, Christensen BV, Zimmer S, Laxson DD. Effects of adenosine on human coronary arterial circulation. *Circulation*. 1990;82:1595-1606.
- Yoshinaga K, Chow BJ, Williams K, Chen L, deKemp RA, Garrard L, Lok-Tin Szeto A, Aung M, Davies RA, Ruddy TD, Beanlands RS. What is the prognostic value of myocardial perfusion imaging using rubidium-82 positron emission tomography? J Am Coll Cardiol. 2006 Sep 5;48(5):1029-39. Epub 2006 Aug 17.
- Yoshinaga K, Katoh C, Noriyasu K, Iwado Y, Furuyama H, Ito Y, Kuge Y, Kohya T, Kitabatake A, Tamaki N. Reduction of coronary flow reserve in areas with and without ischemia on stress perfusion imaging in patients with coronary artery disease: a study using oxygen 15-labeled water PET. J Nucl Cardiol. 2003 May-Jun;10(3):275-83.
- Ziadi MC, deKemp RA, Williams KA, Guo A, Chow BJW, Renaud JM, Ruddy TD, Sarveswaran N, Tee RE, Beanlands RSB. Impaired Myocardial Flow Reserve on Rubidium-82 Positron Emission Tomography Imaging Predicts Adverse Outcomes in Patients Assessed for Myocardial Ischemia. *Journal of the American College of Cardiology, Volume 58, Issue 7, 2011, pp. 740-8*
- Ziadi MC, Dekemp RA, Williams K, Guo A, Renaud JM, Chow BJ, et al. Does quantification of myocardial flow reserve using rubidium-82 positron emission tomography facilitate detection of multivessel coronary artery disease? J Nucl Cardiol 2012;19:670-80



ISBN 978-951-29-7724-6 (PRINT) ISBN 978-951-29-7725-3 (PDF) ISSN 0355-9483 (Print) ISSN 2343-3213 (Online)