



Article The Role of Human Chorionic Gonadotropin Beta (hCGβ) in HPV-Positive and HPV-Negative Oropharyngeal Squamous Cell Carcinoma

Anni Sjöblom ^{1,*,†}^(b), Timo Carpén ^{1,2,3,†}, Ulf-Håkan Stenman ⁴, Lauri Jouhi ², Caj Haglund ^{5,6}, Stina Syrjänen ^{4,7}, Petri Mattila ²^(b), Antti Mäkitie ^{2,3,8,‡} and Jaana Hagström ^{1,5,9,‡}^(b)

- ¹ Department of Pathology, University of Helsinki and Helsinki University Hospital, P.O. Box 21, FI-00014 Helsinki, Finland; timo.carpen@fimnet.fi (T.C.); jaana.hagstrom@hus.fi (J.H.)
- ² Department of Otorhinolaryngology—Head and Neck Surgery, University of Helsinki and Helsinki University Hospital, P.O. Box 263, FI-00029 HUS Helsinki, Finland; lauri.jouhi@helsinki.fi (L.J.); petri.mattila@hus.fi (P.M.); antti.makitie@helsinki.fi (A.M.)
- ³ Research Program in Systems Oncology, Faculty of Medicine, University of Helsinki, P.O. Box 63, FI-00014 Helsinki, Finland
- ⁴ Department of Clinical Chemistry, University of Helsinki and Helsinki University Hospital, P.O. Box 63, FI-00014 Helsinki, Finland; ulf-hakan.stenman@pp.fimnet.fi (U.-H.S.); stisyr@utu.fi (S.S.)
- ⁵ Research Programs Unit, Translational Cancer Medicine, University of Helsinki, P.O. Box 63, FI-00014 Helsinki, Finland; caj.haglund@helsinki.fi
- ⁵ Department of Surgery, University of Helsinki and Helsinki University Hospital, P.O. Box 440, FI-00029 Helsinki, Finland
- ⁷ Department of Pathology, Turku University Hospital, Kiinamyllynkatu 10, 20520 Turku, Finland
- ⁸ Division of Ear, Nose and Throat Diseases, Department of Clinical Sciences, Intervention and Technology, Karolinska Institutet and Karolinska Hospital, SE-171 76 Stockholm, Sweden
- ⁹ Department of Oral Pathology and Oral Radiology, University of Turku, Lemminkäisenkatu 2, 20520 Turku, Finland
- * Correspondence: anni.sjoblom@fimnet.fi
- + These authors contributed equally to this work.
- ‡ These authors contributed equally to this work.

Simple Summary: Oropharyngeal squamous cell carcinoma (OPSCC) is often associated with human papillomavirus (HPV). The management of OPSCC remains a challenge, and HPV-negative disease is commonly associated with impaired survival. Novel insights into diagnostics and treatment modalities are warranted to improve disease outcome. Various potential biomarkers affecting prognosis in OPSCC have been distinguished. Our aim was to study the role of the free β -subunit of human chorionic gonadotropin hormone in HPV-negative and HPV-positive OPSCC.

Abstract: Background: This study was carried out to observe the upregulation of the free β -subunit of human chorionic gonadotropin (hCG β) and its prognostic significance in human papillomavirus (HPV)-positive and HPV-negative oropharyngeal squamous cell carcinoma (OPSCC). Materials and methods: A total of 90 patients with OPSCC treated with curative intent at the Helsinki University Hospital (HUS), Helsinki, Finland, during 2012–2016 were included. Serum samples were collected prospectively, and their hCG β concentrations (S-hCG β) were determined by an immunofluorometric assay. The expression of hCG β in tumor tissues was defined by immunohistochemistry (IHC). HPV determination was performed by combining p16-INK4 IHC and HPV DNA PCR genotyping. Overall survival (OS) and disease-specific survival (DSS) were used as survival endpoints. Results: S-hCGβ positivity correlated with poor OS in the whole patient cohort (p < 0.001) and in patients with HPVnegative OPSCC (p < 0.001). A significant correlation was seen between S-hCG β and poor DSS in the whole cohort (p < 0.001) and in patients with HPV-negative OPSCC (p = 0.007). In a multivariable analysis, S-hCG β was associated with poor DSS. Of the clinical characteristics, higher cancer stage and grade were associated with S-hCG^β positivity. No statistically significant correlation with tissue positivity of hCGB was seen in these analyses. Conclusion: S-hCGB may be a potential independent factor indicating poor prognosis, notably in HPV-negative OPSCC.



Citation: Sjöblom, A.; Carpén, T.; Stenman, U.-H.; Jouhi, L.; Haglund, C.; Syrjänen, S.; Mattila, P.; Mäkitie, A.; Hagström, J. The Role of Human Chorionic Gonadotropin Beta (hCG β) in HPV-Positive and HPV-Negative Oropharyngeal Squamous Cell Carcinoma. *Cancers* **2022**, *14*, 2830. https://doi.org/ 10.3390/cancers14122830

Academic Editors: Anna Starzyńska, Daniela Alterio and Bartosz Kamil Sobocki

Received: 7 May 2022 Accepted: 6 June 2022 Published: 8 June 2022

Publisher's Note: MDPI stays neutral with regard to jurisdictional claims in published maps and institutional affiliations.



Copyright: © 2022 by the authors. Licensee MDPI, Basel, Switzerland. This article is an open access article distributed under the terms and conditions of the Creative Commons Attribution (CC BY) license (https:// creativecommons.org/licenses/by/ 4.0/). **Keywords:** OPSCC; hCGβ; HPV

1. Introduction

The incidence of oropharyngeal squamous cell carcinoma (OPSCC) appears to be increasing in developed countries [1–3]. The majority of new OPSCC cases are associated with human papillomavirus (HPV) infection [4]. HPV is recognized as one of the most important risk factors in OPSCC, together with smoking and alcohol use [5]. The prognosis of HPV-negative OPSCC is adverse; 5-year survival is about 50% among patients who are HPV-negative and 80% among patients who are HPV-positive [6]. HPV-positive OPSCC is widely agreed upon as representing the distinct disease entity compared with HPV-negative OPSCC [7]. The role of HPV in the disease pathogenesis and survival has not been thoroughly studied. Common treatment modalities include surgery with or without adjuvant (chemo-)radiotherapy, or only (chemo-)radiotherapy [8]. Even with successful treatment, a patient's quality of life often declines afterwards. The development of novel methods for diagnostics and treatment is thus highly desirable.

Novel prognostic factors, such as various serum and tissue specific biomarkers, may be valuable for developing management and for improving outcome assessment. Individualized treatment plans could be generated based on pre-treatment biomarker levels, similar to the development of methods for determining HPV status [9]. A potential prognostic biomarker is the free β -subunit of the human chorionic gonadotropin (hCG β) [10,11].

Human chorionic gonadotropin (hCG) is a heterodimeric glycoprotein secreted mainly by trophoblastic cells in the placenta [11]. Different forms of hCG can be observed in subjects who are pregnant or not pregnant. The upregulation of hCG β is often seen in non-trophoblastic malignancies [12,13], including cancer of the breast [14], liver, and pancreas [15,16]. The upregulation of hCG β in cancer is commonly linked to impaired prognosis [13,15,16]. Additionally, there is evidence of increased hCG β concentrations and expression in both serum and in tumor tissue in OPSCC as well as in other cancers of the head and neck [17–19]. However, as far as we are aware, the upregulation of hCG β has not been previously studied while comparing HPV-positive and HPV-negative OPSCC.

The aim of our study was to investigate the serum concentrations and tissue expression of $hCG\beta$ and their correlation with clinical characteristics and prognosis in HPV-positive and HPV-negative OPSCC.

2. Materials and Methods

2.1. Study Population

The study includes 90 patients with OPSCC from an existing database described in previous studies [20,21]. Patients with prospectively collected serum samples and established HPV statuses were admitted to the analysis. HPV status was based on both p16-INK4 immunohistochemistry (IHC) and PCR with Luminex-based multiplex HPV DNA genotyping, as defined in our previous work [20]. The patients were treated with a curative intent at the Helsinki University Hospital (HUS) during 2012–2016, either by surgery with or without postoperative (chemo)radiotherapy, or by definitive (chemo)radiotherapy. Details of the clinical characteristics, treatment, and survival were collected from the electronic patient archives. The characteristics included patient age at diagnosis, gender, cigarette smoking, heavy alcohol use, TNM class (8th edition), stage, differentiation grade, cancer localization, and HPV status of the OPSCC sample. These characteristics were compared to the serum concentration of hCG β (S-hCG β) and to the hCG β tissue expression. In addition, we compared the S-hCG β levels to the serum concentrations of tumor-associated trypsin inhibitor (S-TATI). The methodology of the S-TATI assay is described in our previous work [21]. The Research Ethics Board at the HUS approved the study design, and an institutional permission was granted (Dnr: 51/13/03/02/2013). Written consent of approval was acquired from all participating patients.

2.2. S-hCG_β Determination

S-hCG β was determined by an in-house time-resolved immunofluorometric assay, as described previously [22]. The limit of detection was 0.5 pmol/L, and the coefficient of variation (CV) was <10% at concentrations of 5–5000 pmol/L. The upper reference limit for S-hCG β in the serum was 2 pmol/L. Age or gender did not have a significant effect on the reference range. The selected cut-off value for our analysis was 2 pmol/L, based on the 97.5th percentile for apparently healthy subjects. The method as well as the upper-reference limit were validated previously [22–24].

2.3. Tumor Slides

To observe a possible correlation between the tissue expressions of hCG β and S-hCG β , tumor slides cut from paraffin blocks with thicknesses of 3.5 µm were prepared for immunohistochemistry (IHC). The tumor material from all patients whose S-hCG β exceeded 1.5 pmol/L resulted in 9 slides for immunostaining. Additionally, 9 S-hCG β -negative patients (S-hCG β < 0.9 pmol/L) were selected for the IHC as controls. This resulted in a total of 18 tumor slides for the analysis. Two samples of placental tissue served as positive controls.

2.4. hCG_β Immunohistochemistry

The protocol for immunostaining is described in detail in our previous work [21]. We used a monoclonal anti-hCG β antibody (MAb 9C11) produced in-house [25] as a primary antibody. This antibody is specific for hCG β and shows no reaction with intact hCG [26].

The samples were immunoscored by two researchers (A.S. and J.H.). The hCG β positivity was evaluated according to the percentage of stained nuclei; a sample was considered positive if >10% of the nuclei were stained. The intensity of the staining, which was mainly high, was not taken into consideration. The immunostaining of hCG β is demonstrated in Figure 1.

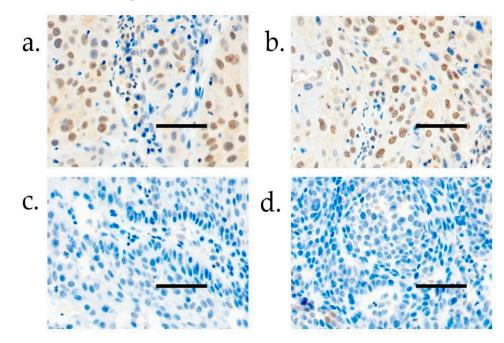

Figure 1. (a) Positive hCG β immunoexpression in tumor tissue. (b) Positive hCG β immunoexpression in tumor tissue. (c) Negative hCG β immunoexpression in tumor tissue. (d) Negative hCG β immunoexpression in tumor tissue. Scale bar length, 100 µm. Magnification, ×400.

2.5. Data Analysis

The statistical analyses were performed with IBM SPSS software version 27. The χ^2 -test and the Fischer's exact test were performed for the crosstab comparisons between hCG β and the clinical characteristics. The independent samples *t*-test was used for the normally distributed continuous variables. For the survival analysis, the endpoints were overall survival (OS) and disease-specific survival (DSS), signifying the time periods from the first day of diagnosis until the end of the follow-up, or the time of death of any cause or from the disease, respectively. Survival was assessed with a log-rank test and illustrated with the Kaplan–Meier method. The Cox regression analysis was used for the univariable and multivariable survival analyses. Variables resulting in *p*-values below 0.05 in the univariable analysis were subjected to a multivariable analysis. To achieve a normal distribution for S-hCG β , the values were logarithmically transformed. *p*-values below 0.05 were considered statistically significant.

3. Results

3.1. Clinical Characteristics and S-hCGβ

The median for S-hCG β was 0.50 pmol/L (range 0.10–6.70 pmol/L). In this cohort, 7 (7.8%) of the patients were S-hCG β -positive (cut-off value 2 pmol/L) and 83 (92.2%) were S-hCG β -negative. The majority (n = 4/7) of the S-hCG β -positive patients were HPV-negative, yet this finding was not statistically significant. A strong correlation was seen between S-hCG β positivity and higher stage (p = 0.013) as well as between S-hCG β positivity and higher stage (p = 0.013) as well as between S-hCG β and other clinical characteristics (Table 1).

Table 1. Clinicopathological data according to positive (>2 pmol/L) and negative (<2 pmol/L) serum
concentrations of hCG β (S-hCG β).

Variable.	S-hCGβ+	%	S-hCG _β -	%	<i>p</i> -Value	Missing/%
Number of patients	7	7.8	83	92.2		
Mean age at diagnosis	64.5		61.4		0.156	
Gender						
Male	5	70.6	61	92.4		
Female	2	8.3	22	91.7	0.906	
Smoking						
Non-smoker	1	3.6	27	96.4		
Ex-smoker	2	6.7	28	93.3		
Current smoker	4	12.5	28	87.5	0.554	
Heavy alcohol use						
Non-drinker	2	4.7	41	95.3		
Ex-drinker	1	10.0	9	90.0		
Current drinker	3	14.3	18	85.7	0.383	16/17.8
T class						
T1–T2	3	5.2	55	94.8		
T3–T4	4	12.5	28	87.5	0.214	
N class						
N0-N1	5	6.8	69	93.2		
N2-N3	2	12.5	14	87.5	0.437	
Stage						
I–II	2	3.2	61	96.8		
III–IV	5	18.5	22	81.5	0.013 *	
Grade						
Ι	0	0.0	3	100.0		
II	4	26.7	11	73.3		
III	3	4.2	69	95.8	0.039 *	

Variable.	S-hCGβ+	%	S-hCGβ-	%	<i>p</i> -Value	Missing/%
Localization						
Tonsil	4	7.5	49	92.5		
Base of tongue	1	4.5	21	95.5		
Soft palate	0	0.0	10	100.0		
Posterior wall of oropharynx HPV	2	40.0	3	60.0	0.097	
HPV+	2	3.8	51	96.2		
HPV-	5	13.5	32	86.5	0.090	
S-TATI						
S-TATI+	4	19.0	17	81.0		
S-TATI-	3	4.3	66	95.7	0.028 *	

Table 1. Cont.

Abbreviations: hCG β : Human chorionic gonadotropin β ; HPV: Human papillomavirus; S-TATI: Serum concentration of tumor-associated trypsin inhibitor. p < 0.05 *.

Additionally, we observed a correlation (p = 0.028) between S-hCG β positivity and S-TATI positivity. However, we found no correlation between the tissue immunostaining of TATI and hCG β .

3.2. Clinical Characteristics and hCGB IHC

Of the tumor slides available for analysis, 12 patients (66.7%) were hCG β tissue-positive and 6 (33.3%) were hCG β tissue-negative. The hCG β IHC analysis revealed no significant association between tissue expression and clinical characteristics. and tissue positivity of hCG β showed no correlation with S-hCG β (Supplemental Table S1).

3.3. Survival and S-hCGβ

In the Kaplan–Meier analysis, S-hCG β positivity was strongly associated with poor OS in all patients (p < 0.001) and in the subgroup of patients who were HPV-negative (p < 0.001). In addition, we found a significant correlation between S-hCG β and poor DSS in the whole cohort (p < 0.001) and in HPV-negative patients (p = 0.007). The survival curves are presented in Figure 2.

In the multivariate Cox regression analysis, poorer OS was significantly linked with age (adjusted hazard ratio (HR) 1.08, 95% confidence interval (CI) 1.03–1.14, p = 0.003) and smoking (p = 0.024). Poorer DSS was significantly correlated with S-hCG β (HR 2.31, 95% CI 1.20–4.45, p = 0.012) and age (HR 1.08, 95% CI 1.02–1.14, p = 0.013). Assessed individually, S-hCG β showed significant correlations with adverse OS (p = 0.001) and DSS (p < 0.001). The results of the multivariate analysis are presented in Table 2.

Table 2. Multivariate Cox regression analysis for overall survival (OS) and disease-specific survival (DSS).

X7 1.1.	OS			DSS		
Variable	HR	95% CI	<i>p</i> -Value	HR	95% CI	<i>p</i> -Value
Age at diagnosis	1.08	1.03–1.14	0.003 *	1.08	1.02–1.14	0.015 *
Smoking			0.024 *			0.183
Ex-smoker versus never smoker	1.28	0.30-5.52	0.738	0.55	0.09–3.34	0.513
Current smoker versus never smoker	4.56	1.35–15.43	0.015 *	2.45	0.64–9.37	0.192
Stages III–IV versus Stages I–II	1.67	0.68-4.10	0.267	1.93	0.60–6.20	0.267
HPV- versus HPV+	1.13	0.40-3.22	0.818	1.02	0.26-3.93	0.980
Ln(S-hCGβ)	1.71	0.98-2.98	0.060	2.31	1.20-4.45	0.012 *

HR: Hazard ratio; CI: Confidence interval. S-hCG β values are log-transformed (Ln). $p < 0.05^*$.

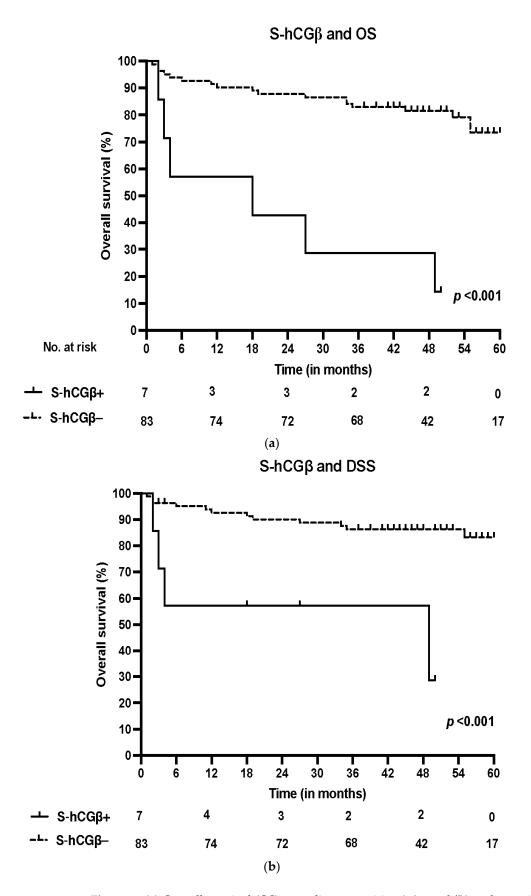

Figure 2. (a) Overall survival (OS) according to positive (>2 pmol/L) and negative (<2 pmol/L) S-hCGβ in the whole patient cohort. (b) Disease-specific survival (DSS) according to positive and negative S-hCGβ in the whole patient cohort.

4. Discussion

There are currently no prognostic serum markers incorporated in the diagnostics or the treatment process of head and neck cancers. Based on our current findings, the determination of S-hCG β levels prior to treatment may offer novel information about prognosis and facilitate the selection of optimal treatment modalities. Thus, a prospective determination of S-hCG β may have value in the management OPSCC. Interestingly, several similarities can be seen between our results and the findings of previous studies concerning hCG β upregulation in other cancers [15,23,24,26]. However, our small sample size limits robust conclusions, and similar studies with larger cohorts are required to validate the present findings.

To the best of our knowledge, the present study is the first one to offer novel information on the prognostic significance of hCG β in HPV-negative and HPV-positive OPSCC. By applying a multivariable model in the statistical analysis, we were able to identify the independent prognostic potential of S-hCG β . Findings similar to ours have been observed earlier, although in these studies, HPV status was not taken into consideration and, furthermore, the sample sizes were small [17,18]. Additionally, our study is the first to utilize both serum and tumor tissue in patients with OPSCC. However, benign conditions associated with hCG β upregulation were not taken into consideration in our analysis [27,28].

Various mechanisms may mediate cancer-related hCG β regulation, but these mechanisms remain to be thoroughly explained [16]. The ability of cancer cells to secrete hCG β has been speculated on previously [11], and hCG β has been shown to inhibit apoptosis in gynecological cancers [29,30]. Both mechanisms described above may be responsible for promoting tumorigenesis in OPSCC, and our findings support this hypothesis. Furthermore, as a majority of the patients in our IHC analysis showed hCG β tissue positivity, we assume that hCG β is synthesized in the OPSCC cells.

Our results showed a correlation between S-hCG β and higher stages and grades in OPSCC. Similar results have been presented in ovarian and gastric cancer [23,24]. Our results showed no correlation between S-hCG β and tissue expression, and similar findings have been seen in renal cancer [26]. Various studies have reported on the function of hCG β as an autocrine growth-promoting factor in cancer [23,31,32]. As larger tumors constitute higher stages in cancer patients and higher stages are a strong prognostic factor for impaired survival [33,34], our findings of the correlation between elevated S-hCG β and higher stage align with these studies. The mechanism of the growth-promoting capabilities of hCG β is not known, but it has been speculated that hCG β may disrupt the actions of various growth factors with growth-inhibiting characteristics, such as transforming growth factor- β (TGF- β) [35]. Furthermore, cell membrane's phospholipid methylation induced by hCG β upregulation has been reported previously [17], and this function promotes tumor growth through different mechanisms [36–38].

In previous studies on prostate cancer, the elevated expression of TATI has been reported during the endocrine treatment of prostate cancer [39]. In this study, the elevation of TATI promoted epithelial–mesenchymal transition, which was associated with impaired prognosis. Similar findings have been observed in ovarian cancer associated with the increased expression of hCG β [40]. There are significant differences in the methodologies between these studies, and they may not be comparable with that of our study. However, as stated above (Table 1), in our results, the serum positivity of hCG β correlated with the serum positivity of TATI, and we speculate that the upregulation of hCG β and TATI may be associated with epithelial–mesenchymal transition in OPSCC as well.

Based on our current results, HPV status may have a moderate effect on hCG β levels. However, the size of our study population is not large enough to draw definitive conclusions. Recently, it was shown that HPV16 E7 induced promoter-methylation and decreased CGB3 gene expression, which may cause the absence or lower levels of hCG β -immunostaining in HPV-positive tumors [41]. Interestingly, the Cox regression analysis showed a significant independent correlation between reduced DSS and S-hCG β (Table 2.). Furthermore, we observed a weak correlation between shorter OS and S-hCG β , although

this result was not statistically significant (p = 0.060). However, our results show definitive proof that S-hCG β has independent prognostic value irrespective of HPV status.

It is possible that the tissue expression of hCG β may be substantial despite low intracellular content, as hCG β is not stored in cells but secreted instantly following synthesis [42]. We speculate that this phenomenon may partially explain the possible discrepancies in our analysis. However, the sample size of our IHC analysis was small (n = 18) and it is not possible to reach definitive conclusions based on our findings. The material for this analysis was scarce, as a majority of the patients received definitive (C)RT without surgery, in which case, the only tissue material available was a small biopsy.

5. Conclusions

According to our findings, increased serum concentrations of hCGβ may be an independent marker of poor prognosis in OPSCC, especially among patients with HPV-negative OPSCC. We are advocating for further prospective research with larger study populations to validate these findings.

Supplementary Materials: The following supporting information can be downloaded at https://www.mdpi.com/article/10.3390/cancers14122830/s1, Table S1: Clinicopathological data according to hCGβ-expression in the tumor tissue.

Author Contributions: Conceptualization, U.-H.S., T.C. and A.S.; methodology, A.S., T.C., L.J., J.H., S.S. and U.-H.S.; software, T.C. and A.S.; validation, T.C., L.J., J.H., U.-H.S., A.M. and C.H.; formal analysis, T.C. and A.S.; investigation, A.S.; resources, data curation, A.S.; writing—original draft preparation, A.S.; writing—review and editing, A.S., T.C., L.J., J.H., U.-H.S., A.M., C.H., S.S. and P.M.; visualization, J.H. and A.S.; supervision, T.C., J.H., and A.M.; project administration T.C., J.H. and A.M., funding acquisition, A.M and A.S. All authors have read and agreed to the published version of the manuscript.

Funding: This research was funded by Suomen Naishammaslääkärit Ry and the Sigrid Jusélius Foundation. Open access funding provided by University of Helsinki.

Institutional Review Board Statement: The study was conducted according to the guidelines of the Declaration of Helsinki and was approved by the Ethics Committee of HUS (Dnr: 51/13/03/02/2013).

Informed Consent Statement: Informed consent was obtained from all subjects involved in the study.

Data Availability Statement: The data presented in this study are available from the corresponding author upon request. The data are not publicly available due to patient data security.

Acknowledgments: Open access funding was provided by the University of Helsinki, including Helsinki University Hospital. The authors thank Pia Saarinen (HUS) for the technical assistance.

Conflicts of Interest: The authors declare no conflict of interest.

References

- 1. Ernster, J.A.; Sciotto, C.G.; O'Brien, M.M.; Finch, J.L.; Robinson, L.J.; Willson, T.; Mathews, M. Rising incidence of oropharyngeal cancer and the role of oncogenic human papilloma virus. *Laryngoscope* **2007**, *117*, 2115–2128. [CrossRef] [PubMed]
- 2. Bray, F.; Ferlay, J.; Soerjomataram, I.; Siegel, R.L.; Torre, L.A.; Jemal, A. Global cancer statistics 2018: GLOBOCAN estimates of incidence and mortality worldwide for 36 cancers in 185 countries. *CA Cancer J. Clin.* **2018**, *68*, 394–424. [CrossRef] [PubMed]
- Sung, H.; Ferlay, J.; Siegel, R.L.; Laversanne, M.; Soerjomataram, I.; Jemal, A.; Bray, F. Global Cancer Statistics 2020: GLOBOCAN Estimates of Incidence and Mortality Worldwide for 36 Cancers in 185 Countries. CA Cancer J. Clin. 2021, 71, 209–249. [CrossRef] [PubMed]
- Berman, T.A.; Schiller, J.T. Human papillomavirus in cervical cancer and oropharyngeal cancer: One cause, two diseases. *Cancer* 2017, 123, 2219–2229. [CrossRef]
- Gillison, M.L.; Koch, W.M.; Capone, R.B.; Spafford, M.; Westra, W.H.; Wu, L.; Zahurak, M.L.; Daniel, R.W.; Viglione, M.; Symer, D.E.; et al. Evidence for a causal association between human papillomavirus and a subset of head and neck cancers. *J. Natl. Cancer Inst.* 2000, *92*, 709–720. [CrossRef]
- 6. Lewis, J.S. Chapter 10: Malignant Neoplasms of the Oropharynx. In *Head and Neck Pathology*, 3rd ed.; Thompson, L.D.R., Bishop, J.A., Eds.; Elsevier: Philadelphia, PA, USA, 2019; pp. 230–240.e1.

- Allen, C.T.; Lewis, J.S., Jr.; El-Mofty, S.K.; Haughey, B.H.; Nussenbaum, B. Human papillomavirus and oropharynx cancer: Biology, detection and clinical implications. *Laryngoscope* 2010, 120, 1756–1772. [CrossRef]
- Li, Y.; Jiang, B.; Huang, M.; Wang, G.; Bai, Y.; Huang, W. Retrospective study of the clinicopathological characteristics and prognosis of elderly patients with oropharyngeal squamous cell carcinoma. *J. Int. Med. Res.* 2021, 49, 3000605211016662. [CrossRef]
- Haughey, B.H.; Sinha, P. Prognostic factors and survival unique to surgically treated p16+ oropharyngeal cancer. *Laryngoscope* 2012, 122 (Suppl. S2), S13–S33. [CrossRef]
- 10. Mann, K.; Saller, B.; Hoermann, R. Clinical use of HCG and hCG beta determinations. *Scand. J. Clin. Lab. Investig. Suppl.* **1993**, 216, 97–104. [CrossRef]
- 11. Cole, L.A. Biological functions of hCG and hCG-related molecules. Reprod. Biol. Endocrinol. 2010, 8, 102. [CrossRef]
- 12. Stenman, U.H.; Tiitinen, A.; Alfthan, H.; Valmu, L. The classification, functions and clinical use of different isoforms of HCG. *Hum. Reprod. Update* **2006**, *12*, 769–784. [CrossRef]
- 13. Marcillac, I.; Troalen, F.; Bidart, J.M.; Ghillani, P.; Ribrag, V.; Escudier, B.; Malassagne, B.; Droz, J.P.; Lhommé, C.; Rougier, P.; et al. Free human chorionic gonadotropin beta subunit in gonadal and nongonadal neoplasms. *Cancer Res.* **1992**, *52*, 3901–3907.
- 14. Gehring, C.; Siepmann, T.; Heidegger, H.; Jeschke, U. The controversial role of human chorionic gonadotropin in the development of breast cancer and other types of tumors. *Breast* **2016**, *26*, 135–140. [CrossRef]
- Lyytinen, I.; Lempinen, M.; Nordin, A.; Mäkisalo, H.; Stenman, U.H.; Isoniemi, H. Prognostic significance of tumor-associated trypsin inhibitor (TATI) and human chorionic gonadotropin-β (hCGβ) in patients with hepatocellular carcinoma. *Scand. J. Gastroenterol.* 2013, 48, 1066–1073. [CrossRef]
- 16. Stenman, U.H.; Alfthan, H.; Hotakainen, K. Human chorionic gonadotropin in cancer. Clin. Biochem. 2004, 37, 549–561. [CrossRef]
- Hedström, J.; Grenman, R.; Ramsay, H.; Finne, P.; Lundin, J.; Haglund, C.; Alfthan, H.; Stenman, U.H. Concentration of free hCGbeta subunit in serum as a prognostic marker for squamous-cell carcinoma of the oral cavity and oropharynx. *Int. J. Cancer* 1999, *84*, 525–528. [CrossRef]
- Bhalang, K.; Kafrawy, A.H.; Miles, D.A. Immunohistochemical study of the expression of human chorionic gonadotropin-beta in oral squamous cell carcinoma. *Cancer* 1999, 85, 757–762. [CrossRef]
- Meda, S.; Reginald, B.A.; Reddy, B.S. Immunohistochemical study of the expression of human chorionic gonadotropin-β in salivary gland tumors. *Cancer Res. Ther.* 2018, 14, 952–956.
- Carpén, T.; Sjöblom, A.; Lundberg, M.; Haglund, C.; Markkola, A.; Syrjänen, S.; Tarkkanen, J.; Mäkitie, A.; Hagström, J.; Mattila, P. Presenting symptoms and clinical findings in HPV-positive and HPV-negative oropharyngeal cancer patients. *Acta Oto-Laryngol.* 2018, 138, 513–518. [CrossRef]
- Sjöblom, A.; Stenman, U.H.; Hagström, J.; Jouhi, L.; Haglund, C.; Syrjänen, S.; Mattila, P.; Mäkitie, A.; Carpén, T. Tumor-Associated Trypsin Inhibitor (TATI) as a Biomarker of Poor Prognosis in Oropharyngeal Squamous Cell Carcinoma Irrespective of HPV Status. *Cancers* 2021, 13, 2811. [CrossRef]
- 22. Alfthan, H.; Haglund, C.; Dabek, J.; Stenman, U.H. Concentrations of human choriogonadotropin, its beta-subunit, and the core fragment of the beta-subunit in serum and urine of men and nonpregnant women. *Clin. Chem.* **1992**, *38*, 1981–1987. [CrossRef]
- Vartiainen, J.; Lehtovirta, P.; Finne, P.; Stenman, U.H.; Alfthan, H. Preoperative serum concentration of hCGbeta as a prognostic factor in ovarian cancer. *Int. J. Cancer* 2001, 95, 313–316.
- Louhimo, J.; Kokkola, A.; Alfthan, H.; Stenman, U.H.; Haglund, C. Preoperative hCGbeta and CA 72-4 are prognostic factors in gastric cancer. Int. J. Cancer 2004, 111, 929–933. [CrossRef]
- Louhimo, J.; Nordling, S.; Alfthan, H.; von Boguslawski, K.; Stenman, U.H.; Haglund, C. Specific staining of human chorionic gonadotropin beta in benign and malignant gastrointestinal tissues with monoclonal antibodies. *Histopathology* 2001, 38, 418–424. [CrossRef]
- Hotakainen, K.; Ljungberg, B.; Haglund, C.; Nordling, S.; Paju, A.; Stenman, U.H. Expression of the free beta-subunit of human chorionic gonadotropin in renal cell carcinoma: Prognostic study on tissue and serum. *Int. J. Cancer* 2003, 104, 631–635. [CrossRef]
- Stewart, J.A.; Koistinen, R.; Lempiäinen, A.; Hotakainen, K.; Salminen, U.S.; Vakkuri, A.; Wennervirta, J.; Stenman, U.H.; Koistinen, H. Dramatic increase in serum trypsinogens, SPINK1 and hCGβ in aortic surgery patients after hypothermic circulatory arrest. *Scand. J. Clin. Lab. Investig.* 2020, 80, 640–643. [CrossRef]
- 28. Braunstein, G.D. False-positive serum human chorionic gonadotropin results: Causes, characteristics, and recognition. *Am. J. Obstet. Gynecol.* **2002**, *187*, 217–224. [CrossRef]
- Wu, W.; Gao, H.; Li, X.; Peng, S.; Yu, J.; Liu, N.; Zhan, G.; Zhu, Y.; Wang, K.; Guo, X. β-hCG promotes epithelial ovarian cancer metastasis through ERK/MMP2 signaling pathway. *Cell Cycle* 2019, *18*, 46–59. [CrossRef]
- 30. Li, D.; Wen, X.; Ghali, L.; Al-Shalabi, F.M.; Docherty, S.M.; Purkis, P.; Iles, R.K. hCG beta expression by cervical squamous carcinoma—In vivo histological association with tumour invasion and apoptosis. *Histopathology* **2008**, *53*, 147–155. [CrossRef]
- Acevedo, H.F.; Krichevsky, A.; Campbell-Acevedo, E.A.; Galyon, J.C.; Buffo, M.J.; Hartsock, R.J. Expression of membraneassociated human chorionic gonadotropin, its subunits, and fragments by cultured human cancer cells. *Cancer* 1992, 69, 1829–1842. [CrossRef]
- Gillott, D.J.; Iles, R.K.; Chard, T. The effects of beta-human chorionic gonadotrophin on the in vitro growth of bladder cancer cell lines. *Br. J. Cancer* 1996, 3, 323–326. [CrossRef] [PubMed]

- Been, M.J.; Watkins, J.; Manz, R.M.; Gentry, L.R.; Leverson, G.E.; Harari, P.M.; Hartig, G.K. Tumor volume as a prognostic factor in oropharyngeal squamous cell carcinoma treated with primary radiotherapy. *Laryngoscope* 2008, *118*, 1377–1382. [CrossRef] [PubMed]
- Agarwal, J.P.; Mallick, I.; Bhutani, R.; Ghosh-Laskar, S.; Gupta, T.; Budrukkar, A.; Murthy, V.; Sengar, M.; Dinshaw, K.A. Prognostic factors in oropharyngeal cancer—Analysis of 627 cases receiving definitive radiotherapy. *Acta Oncol.* 2009, 48, 1026–1033. [CrossRef] [PubMed]
- 35. Butler, S.A.; Iles, R.K. The free monomeric beta subunit of human chorionic gonadotrophin (hCG beta) and the recently identified homodimeric beta-beta subunit (hCG beta beta) both have autocrine growth effects. *Tumor Biol.* **2004**, *25*, 18–23. [CrossRef]
- Hirata, F.; Axelrod, J. Phospholipid methylation and biological signal transmission. *Science* 1980, 209, 1082–1090. [CrossRef]
 Abramovitch, R.; Tavor, E.; Jacob-Hirsch, J.; Zeira, E.; Amariglio, N.; Pappo, O.; Rechavi, G.; Galun, E.; Honigman, A. A pivotal
- role of cyclic AMP-responsive element binding protein in tumor progression. *Cancer Res.* **2004**, *64*, 1338–1346. [CrossRef] 38. Simpson, B.J.; Ramage, A.D.; Hulme, M.J.; Burns, D.J.; Katsaros, D.; Langdon, S.P.; Miller, W.R. Cyclic adenosine 3',5'-
- monophosphate-binding proteins in human ovarian cancer: Correlations with clinicopathological features. *Clin. Cancer Res.* **1996**, *2*, 201–206.
- Tiwari, R.; Manzar, N.; Bhatia, V.; Yadav, A.; Nengroo, M.A.; Datta, D.; Carskadon, S.; Gupta, N.; Sigouros, M.; Khani, F.; et al. Androgen deprivation upregulates SPINK1 expression and potentiates cellular plasticity in prostate cancer. *Nat. Commun.* 2020, 11, 384. [CrossRef]
- 40. Liu, N.; Peng, S.M.; Zhan, G.X.; Yu, J.; Wu, W.M.; Gao, H.; Li, X.F.; Guo, X.Q. Human chorionic gonadotropin β regulates epithelial-mesenchymal transition and metastasis in human ovarian cancer. *Oncol. Rep.* **2017**, *38*, 1464–1472. [CrossRef]
- Singh, P.; Chalertpet, K.; Sukbhattee, J.; Wongmanee, N.; Suwannakart, P.; Yanatatsaneejit, P. Association between promoter methylation and gene expression of CGB3 and NOP56 in HPV-infected cervical cancer cells. *Biomed. Rep.* 2022, 16, 1. [CrossRef]
- 42. Handwerger, S.; Wilson, S.P.; Tyrey, L.; Conn, P.M. Biochemical evidence that human placental lactogen and human chorionic gonadotropin are not stored in cytoplasmic secretion granules. *Biol. Reprod.* **1987**, *37*, 28–32. [CrossRef]