

# OUTCOMES OF EARLY HEMIVERTEBRECTOMY IN CHILDREN WITH CONGENITAL SCOLIOSIS: A PROSPECTIVE FOLLOW-UP STUDY

# H. M. Oksanen<sup>1,2</sup>, T. Jalanko<sup>3</sup>, I. J. Helenius<sup>1,2</sup>

<sup>1</sup>Department of Pediatric Orthopedic Surgery, University of Turku and Turku University Hospital, Turku, Finland

<sup>2</sup>Department of Orthopaedics and Traumatology, University of Helsinki and Helsinki University Hospital, Helsinki, Finland

<sup>3</sup>University of Helsinki and Helsinki University Hospital, Helsinki, Finland

# ABSTRACT

*Background and Aims:* Posterolateral hemivertebrectomy with monosegmental instrumentation at an early age is an established method to correct congenital scoliosis but is associated with a relatively high risk of instrumentation failure and health-related quality of life outcomes are not available. We aimed to investigate the effects hemivertebrectomy with postoperative hip spica cast on complications and health-related quality of life in small children with congenital scoliosis.

*Materials and Methods:* A follow-up study of 30 children (at mean age = 3.4 years, range = 1.0–8.5 years) undergoing posterolateral hemivertebrectomy and short pedicle instrumentation. Children were immobilized postoperative with hip spica cast for 6 weeks and immobilization for 4 months using a rigid thoracolumbosacral orthosis. The Caregivers filled out Scoliosis Research Society 24 outcome questionnaire preoperatively, at 6 months, and at final follow-up visit on behalf of their child. Standing radiographs were obtained preoperatively, postoperatively in the cast, and standing at final follow-up.

*Results:* Mean major curve was 41° (range = 26°–87°) preoperatively and was corrected to 14° (4.0°–35°) at final follow-up. Eight (27%) children had postoperative complications, including three (10%) deep surgical site infections. The Scoliosis Research Society 24 back domain showed an improvement from a mean of 3.8 preoperatively to 4.4 at final follow-up (p < 0.001). Function from back condition domain showed a significant deterioration from 4.2 preoperatively to 3.7 at 6 months (p = 0.020) but improved back to baseline at final follow-up (4.2, p = 0.0022 6 months vs final follow-up).

*Conclusion:* Hemivertebrectomy with short instrumentation resulted into 64% correction of scoliosis and improved health-related quality of life in back pain and function domains.

Key words: Congenital scoliosis; hemivertebrectomy; hip spica cast; health-related quality of life; complications; spinal deformity

Correspondence:

Hanna M. Oksanen, RN Department of Pediatric Orthopedic Surgery University of Turku and Turku University Hospital Kiinamyllynkatu 4-8, 20521 Turku, Finland Email: hanna.oksanen@tyks.fi Scandinavian Journal of Surgery

© The Finnish Surgical Society 2021 Article reuse guidelines: sagepub.com/journals-permissions DOI: 10.1177/14574969211020640 journals.sagepub.com/home/sjs

# INTRODUCTION

Congenital scoliosis can be caused by malformations of the vertebrae like hemivertebra, unilateral bar, or a combination of these two (1,2). The treatment of congenital vertebral anomaly focuses on early diagnosis and appropriate surgical management before the development of large curves (3,4,5,6).

Hemivertebra is the most frequent case of congenital scoliosis. The fully segmented hemivertebra has a unilateral growth potential creating a wedge-shaped deformity that typically progresses during growth (7). Posterolateral (PL) hemivertebrectomy with monosegmental instrumentation at an early age is an established method to correct congenital scoliosis and to prevent compensatory curves but is associated with a relatively high risk of pedicle fracture and instrumentation failure (8,9,10,11,12). Supplementation of pedicle screws with a third rod with laminar hooks in young children protects against the most common mode of implant failure in these patients (11). The senior author has, however, noted that a third rod is often very prominent in small children, and therefore, an advanced postoperative immobilization instead using a hip spica cast has been applied to prevent instrumentation failure.

Quality of life (QoL) is commonly conceptualized as health-related quality of life (HRQoL) in health care research, which includes the perceived impact of a disease and its treatment on physical, psychological, and social well-being (13,14,15,16,17). The effects of PL hemivertebrectomy at an early age on HRQoL remain unknown.

The aims of this study were to evaluate the effects of hemivertebrectomy with postoperative hip spica casting on the surgical outcomes and complications as well as HRQoL in small children with congenital scoliosis. We hypothesized that early hemivertebrectomy would improve radiographic parameters and HRQoL, and second, that postoperative hip spica cast would effectively prevent spinal instrumentation failure in these children.

### MATERIALS AND METHODS

#### PATIENTS

Thirty consecutive children, who had undergone a single-staged PL hemivertebra excision and monosegmental spinal fusion and instrumentation for congenital scoliosis before the age of 10 years between 2009 and 2018, were prospectively followed up at Helsinki and Turku University Hospitals in Finland (Table 1).

All children were immobilized postoperatively with hip spica cast (both legs) for 6 weeks and immobilization was continued for an additional 4 months with a rigid thoracolumbosacral orthosis. The hip spica cast was extended to above ankle on the operated side and above the knee joint on the other side and to under arm in the upper part to provide adequate immobilization.

## STUDY DESIGN

The study design was a retrospective analysis of prospectively collected data, single surgeon case series of 30 children at mean age 3.4 years (range = 1.0-8.5 years) undergoing PL hemivertebrectomy with monosegmental pedicle screw fixation (one pair of pedicle screws above and below the hemivertebrectomy site; Vertex Max and CD 4.5, Medtronic) (Fig. 1). All children had a minimum 2-year radiographic follow-up.

## SRS-24 OUTCOME QUESTIONNAIRE

The parents or other caregivers filled out SRS-24 preoperatively, at 6 months, and at final follow-up visit. The SRS-24 is an original disease-specific HRQoL questionnaire by the Scoliosis Research Society (SRS) (18,19,20) used to assess the current state of patients with adolescent idiopathic scoliosis and the effects of scoliosis surgery. The questionnaire consists of 24 questions with a minimum score of 1.0 and maximum score of 5.0, indicating a highly satisfied and asymptomatic patient. The SRS-24 questionnaire has seven domains: pain, general self-image, function from back condition, general level of activity, postoperative selfimage, postoperative function, and satisfaction. Each domain score ranges from one to five with higher scores indicating better patient outcomes (18,19,20). The translation of the SRS-24 was performed according to accepted guidelines and this questionnaire has been widely used in our country for HRQoL, but it has not been officially validated in the Finnish cultural setting (19,21). EOŚQ-24 would have been the optimal HRQoL questionnaire in this patient group, but it has been launched recently (18), which prevented us using it as this study was started on 2009. The SRS-24 questionnaire has not been used previously in this patient group, but SRS-22, the modification of this original questionnaire, has recently shown a good correlation with the EOSQ-24 questionnaire in this patient population (22).

#### RADIOGRAPHIC MEASUREMENTS

Standard standing or sitting posteroanterior and lateral radiographs were taken of the entire spine preoperatively and at follow-up visits. The main thoracic, and thoracolumbar/lumbar curves were measured from the posteroanterior radiographs using the Cobb method (23). Thoracic kyphosis (T5–T12) and lumbar lordosis (T12–S1) were measured from the lateral radiographs by the Cobb technique by an independent observer experienced in the radiographic measurement techniques (H.M.O. and T.J.).

#### STATISTICAL METHODS

Mean values and ranges are given. Mean values and standard deviation (SD) are given for the results of the SRS-24. Statistical comparisons were made using the  $\chi^2$  test for categorical values and non-paired *t*-test for continuous variables. Wilcoxon signed-rank sum test was used to evaluate whether significant changes occurred in the SRS-24 domains from preoperative to final follow-up. In postoperative domains (postoperative self-image, postoperative function, and satisfaction), the comparison was between 6-month and the final follow-up. *p*-values 0.05 or below were considered statistically significant.

#### Outcomes of early hemivertebrectomy

TABLE 1
Clinical characteristics and perioperative data of the study groups. <sup>a</sup>

	Whole group $(n = 30)$	Thoracic $(n = 12)$	Lumbar ( $n = 18$ )	<i>p</i> -value <sup>b</sup>
Age at surgery (years)	3.4 (1.0-8.5)	3.5 (1.0-8.1)	3.3 (1.2-8.5)	0.82
Males/females	22/8	9/3	13/5	0.87
Follow-up time (years)	3.4 (2.0-8.0)	3.7 (2.0-8)	3.2 (2.0-8)	0.56
Age at final follow-up (years)	6.9 (3.0–16.1)	7.2 (3.0–16.1)	6.7 (3–12.0)	0.67
Associated anomalies				
Heart anomaly	5	2	3	0.54
Kidney	1		1	
Other urologic	1		1	
Gastrointestinal	1		1	
Spinal cord syrinx	2		2	
Tethered cord	1	1		
Syndromic				
Down syndrome	1	1		
Goldenhar syndrome	1	1		
Level of hemivertebra excised				
T2				NA
T3				
T4				
T5	3	3		
T6		2		
Τ7	1	1		
Τ8				
Т9	1	1		
T10	1	1		
T11				
T12	3		1	
L1	4		4	
L2	6		6	
L3	3		3	
L4	3		3	
L5	3		3	
L6 or S1	2		2	
	2		2	
Operative time (h)	3.2 (1.8-6.5)	3.4 (1.8-6.5)	3.1 (2.0-5.0)	0.58
Blood loss (mL)	264 (10-1200)	259 (10-700)	267 (55–1200)	0.94

NA: not applicable.

<sup>a</sup>Values are mean values and range.

<sup>b</sup>Statistical comparisons between the thoracic and lumbar subgroups were made using the chi-square test for categorical values and non-paired *t*-test for continuous variables.

## ETHICAL CONSIDERATIONS

All procedures performed were in accordance with the ethical standards of the institutional and/or national research committee and with the 1964 Helsinki Declaration and its later amendments. Ethical committee approval (reference no: ETMK 162/13/03/03/2008 and T216/2018) was obtained from the University Hospital.

## RESULTS

Thirty children operated at mean age of 3.4 years (range = 1.0-8.5 years) were identified, and they had a mean postoperative follow-up time of 3.4 years (range = 2.0-8.0 years) (Table 1). Of them, 27 had a single hemivertebra and 3 patients had two hemivertebrae. Fifteen hemivertebrae were in the thoracic and twenty in the lumbar region (Table 2). One child had

two hemivertebrectomies at the same level and two children had two hemivertebrectomies at distant levels during the same surgery.

#### RADIOGRAPHIC OUTCOMES

Mean major curve was 41° (range = 26°–87°) preoperatively and was corrected to 14° (4.0°–35°) at final follow-up (FFU) (mean correction 64%) (p < 0.001) (Tables 2 and 3; Fig. 1). In the subgroups, the major curves averaged preoperatively 42° (range = 32°–64°) in the thoracic group and 41° (range = 26°–87°) in the lumbar group (Tables 2 and 3). These were corrected to 16° (range = 4.0°–35°) in the thoracic group and 12° (range = 6.0°–21°) in the lumbar group at final followup (p < 0.001 preoperative vs final follow-up). This represented a 62% correction of the thoracic and 71% in the lumbar group (not significant (NS)).

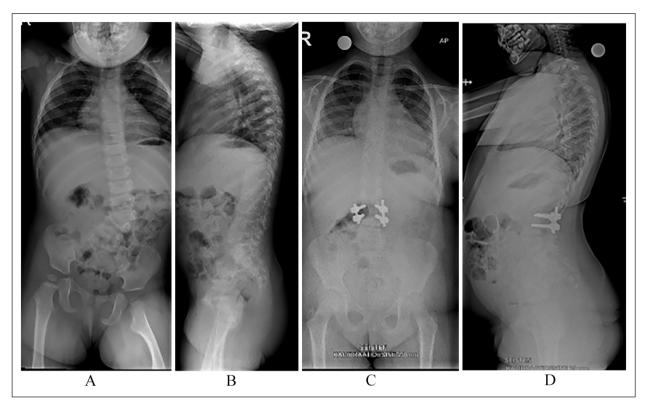

Fig. 1. Standing posteroanterior (A) and lateral spinal radiograph (B) on an 18-month-old girl shows an isolated lumbar fully segmented hemivertebra with congenital scoliosis. Standing posteroanterior (C) and lateral spinal radiographs (D) 4 years after posterolateral hemivertebrectomy and one pair of pedicle screws above and below the osteotomy site. Radiographs demonstrate good correction of scoliosis and spinal imbalance with solid intercorporeal spinal fusion.

In the whole group, the mean thoracic kyphosis (T5–T12) and lumbar lordosis (T12–S1) remained unchanged from preoperative to final follow-up (mean thoracic kyphosis 30° and lordosis 43° preoperatively and at final follow-up, NS) (Table 3). In the subgroup analysis, thoracic kyphosis (T5–T12) averaged preoperatively 41° in the thoracic group and 22° in the lumbar group (p = 0.010) and were 35° in the thoracic group and 27° in the lumbar group at final follow-up FU (p = 0.17). Similarly, lumbar lordosis (T12–S1) averaged preoperatively 54° in the thoracic group and 35° in the lumbar group (p = 0.020) and were 54° in the thoracic group and 36° in the lumbar group at final FU (p = 0.040).

### COMPLICATIONS

Eight (27%) children had complications, including one intraoperative pedicle fracture, one cerebrospinal fluid leak, one superficial surgical site infection (SSI), three deep SSIs, one distal femoral fracture, and one with pleural effusion requiring chest tube (Supplemental Material). There was no spinal cord or permanent nerve root associated complications. Eight children required additional surgery: three for deep wound infection (irrigation and debridement) and one for laminar hook removal. The indication for a hook removal was a prominent implant not a complication. Two children underwent additional hemivertebrectomy at another level. There were two postoperative partial instrumentation failures during follow-up which did not change the course of treatment (one unilateral iliac screw and connector disconnection; one partial unilateral pedicle screw pull out). One child had later surgery for congenital bar at distant level and one atlantoaxial arthrodesis for os odontoideum with cervical instability.

#### HRQOL

In the whole group, the mean (SD) SRS-24 total scores were preoperatively 4.52 (0.42), 3.83 (0.37) at 6 months, and 4.10 (0.41) at final follow-up (p < 0.001preoperative vs 6 months and preoperative vs final follow-up) (Table 4). The SRS-24 back pain domain showed an improvement from a mean (SD) of 3.85 (0.50) preoperatively to 4.17 (0.57) at 6 months (p = 0.064) and further to 4.38 (0.72) at final follow-up (p< 0.001). The function from back condition domain showed a significant deterioration from 4.23 (0.47) preoperatively to 3.70 (0.63) at 6 months (p = 0.020) but improved back to baseline at final follow-up  $(4.22 \ (0.18), p = 0.0022 \ 6 \ \text{months vs final follow-up}).$ The satisfaction domain was on high level being 4.52 (0.64) at 6 months and 4.41 (0.48) at final follow-up (NS). There were no significant differences in the SRS-24 total score or the domains between the thoracic and lumbar hemivertebra subgroups preoperatively, at 6 months, or at final follow-up. As the

					Limical characteristics of the patients and outcomes of hemiverteorectomy.	<i>тие ратен</i> т <i>s a</i>	на оисот	es of nemiveriebre	stomy.		
Patient number	Sex	Age at surgery	Level of hemivertebra	Segmentation	Associated anomalies	Major curve (°)ª	Time to FFU	Levels instrumented	Third rod with laminar hooks	Outcome	Major curve (°) FFU
1	щ	1.0	T9	Segmented		59	2.0	T8-T10	No	Staged excision: first thoracic then lumbar hemivertebrectomies. Fused	27
2	М	1.6	T11	Segmented		38	2.0	T10-T12	No	Fused	11
б	Н	1.8	T12	Segmented		40	3.0	T10-L1	No	Deep SSI. Irrigation and debridement twice resolved and fused	10
4	Ν	1.8	T4	Segmented	Trisomia 21	36	3.0	T4-T6	No	Deep SSI. Irrigation and debridement. Fused	21
Ŋ	Σ	2.4	T11	Segmented		33	2.0	T10-T12	Yes	Deep SSI. Irrigation and debridement resolved and fused. Third rod removed	8
9	М	2.4	T8	Semisegmented	VSD, ASD	39	2.2	T7-T9	No	Fused	19
~	Μ	3.2	T12	Segmented	Wolff-Parkinson- White syndrome	42	4.0	T11-L1	Yes	Fused	13
8	Σ	3.2	T4	Segmented	Goldenhar syndrome	39	2.0	T3-T5	No	Fused	21
6	Σ	4.7	T4	Segmented	ASD	34	8.0	T3-T5	Yes	Fused	8
10	Μ	5.5	T12 and L4	Segmented	Several other vertebral anomalies	32	6.0	T11-L1, L3-L5	No	Fused	14
11	Ц	6.5	T11 and T12	Segmented		68	2.6	T10-L1	No	Instrumentation partial pull out, not revised. Fused	40
12	Σ	8.1	T6	Segmented		39	8.0	T3-T8	No	Fused. Later fusion for os odontoideum	19
13	M	1.2	L2 and L5 T8 and T10		Left side renal agenesis, clubfoot, butterfly vertebrae T5 and T12	87	2.0	L1-L3, L4-S1, T7-T10	No	Staged excision: first lumbar then thoracic hemis. Intrapleural effusion. Superficial SSI. Intraoperative pedicle fracture. Fused	9
14	ц	1.4	L3	Segmented		40	2.0	L2-L4	No	Fused	IJ
15	Ν	2,2	L2	Segmented		35	2.0	L1-L3	No	Fused	9
16	Μ	1.7	L1	Segmented	Wedged T10 and bar above L1	57	3.0	T12-L2	No	Fused	30
17	Ν	1.8	L1	Segmented	Tetralogy of fallot operated	40	2.0	T12-L2	No	Fused	11
18	Σ	2.0	L1	Segmented		28	8.0	T12-L2	No	Fused	10
										(Cc	(Continued)

TABLE 2 Clinical characteristics of the patients and outcomes of hemivertebrectomy. Outcomes of early hemivertebrectomy

Patient number	Sex	Sex Age at surgery	Age at Level of surgery hemivertebra	Segmentation	Associated anomalies Major curve	Major curve (°)ª	Time to FFU	Levels instrumented	Third rod with laminar hooks	Outcome	Major curve (°) FFU
19	щ	2.0	L5	Semisegmented	MMC	30	2.5	L3-S1	No	Fused, iliac screw disconnected from connector	2
20	М	2.0	L1	Segmented		50	2.0	T12-L2	No	Dural tear, sealed. Fused	9
21	Σ	2.1	L4	Segmented		39	2.0	L3–L5	No	Fused	12
22	Μ	2.2	L3	Semisegmented	VSD, six lumbar vertebrae	36	2.0	L2-L4	No	Fused	~
23	Σ	3.1	L3	Segmented		44	6.0	L2-L4	No	Fused	12
24	Ц	3.5	L2	Segmented	Tethered cord. Butterfly vertebrae	39	2.2	L1-L2	No	Fused	21
25	ц	3.6	L2	Segmented	Tethered cord and thickened fatty filum. Paraparesis, back pain, Babinski+	49	2.0	L1-L3	No	Fused	19
26	М	4.0	L6	Semisegmented	Atresia ani	28	8.0	L5-S2	No	Fused	10
27	Μ	4.1	L1	Segmented		41	7.0	T12-L2	Yes	Fused. Later surgery for congenital bar outside operated area	15
28	Z	5.9	L4	Segmented	Lipoma of the filum. Hydromyelia. Several other vertebral anomalies	26	2.5	L3-L5	No	Fused	17
29	ц	8.3	S1	Semisegmented		31	2.0	L5-S2	No	Fused	18
30	Σ	8.5	L1	Segmented		36	2.1	T12-L2	No	Fused	9
FFU: finé ªThe maj	al follc or cur	w-up; VS ve in all p	D: ventricular se atients represent	FFU: final follow-up; VSD: ventricular septal defect; ASD: atrial <sup>a</sup> The major curve in all patients represents the coronal curve.	rial septal defect; MMC: myelomeningocele; SSI: surgical site infection.	myelomenin	igocele; SS	51: surgical site ir	rfection.		

H. M. Oksanen, et al.

	Whole study group $(n = 30)$	Thoracic $(n = 12)$	Lumbar $(n = 18)$	<i>p</i> -value <sup>b</sup>
Major curve (°)				
Preoperative	41 (26–87)	42 (32–64)	41 (26-87)	0.91
Immediate postoperative	12 (2–35)	15 (3–35)	10 (2–14)	0.27
1 year	14 (2-40)	15 (2-40)	13 (6-21)	0.59
Final follow-up	14 (4–35)	16 (4-35)	12 (6-21)	0.25
Thoracic kyphosis (°, T5–T12)				
Preoperative	30 (7–54)	41 (16-54)	22 (7-46)	0.01
Immediate postoperative	28 (17–40)	32 (24–40)	26 (17-40)	0.06
1 year	31 (17–50)	39 (27-50)	26 (17-37)	0.01
Final follow-up	30 (17–45)	35 (20-45)	27 (17-37)	0.17
Lumbar lordosis (°, T12–S1)				
Preoperative	43 (13–79)	54 (36–79)	35 (13-49)	0.02
Immediate postoperative	39 (10-65)	47 (10-65)	33 (14-50)	0.12
1 year	45 (15–72)	56 (45-72)	37 (15-48)	0.01
Final follow-up	43 (15–71)	54 (30–71)	36 (15-48)	0.04

<sup>a</sup>Values are given as mean value and range.

<sup>b</sup>Statistical comparisons between the thoracic and lumbar subgroups were made using the non-paired *t*-test.

		TABLE 4		
	Changes in the Scoliosis Re	esearch Society (SRS-24) domain	scores. <sup>a</sup>	
SRS-24 domain	Preoperative	6-month FU	Final FU	<i>p</i> -value <sup>b</sup>
Total	$4.52\pm0.42$	$3.83 \pm 0.37$	$4.10 \pm 0.41$	< 0.001
Back pain	$3.85 \pm 0.50$	$4.17\pm0.57$	$4.38\pm0.72$	< 0.001
Self-image	$4.74\pm0.47$	$4.58\pm0.59$	$4.70 \pm 0.30$	0.71
Function	$4.23\pm0.47$	$3.70 \pm 0.63$	$4.22\pm0.18$	0.53
Activity	$4.94\pm0.19$	$3.95 \pm 0.41$	$4.51 \pm 1.0$	0.35
Postoperative self-image	NA	$3.09 \pm 0.36$	$3.11 \pm 0.40$	0.60
Postoperative function	NA	$2.28\pm0.80$	$2.89\pm0.38$	0.020
Satisfaction	NA	$4.52\pm0.64$	$4.41\pm0.48$	0.40

FU: follow-up; NA: not applicable.

<sup>a</sup>Values are given as the mean values and SD.

<sup>b</sup>Statistical comparison between the preoperative and final follow-up except for postoperative domains, in which comparison was between 6-month and final follow-up values.

4 scores <sup>a</sup>	Preoperative	6-month FU	n-value <sup>b</sup>	Final FU
Individu	al question scores on th	e SRS-24 outcome ques	tionnaire.	
en 6-month and final follow-up values.	TAB	LE 5		

SRS-24 scores <sup>a</sup>	Preoperative	6-month FU	<i>p</i> -value <sup>b</sup>	Final FU	<i>p</i> -value <sup>c</sup>
Pain last 6 months (#1)	4.7	4.1	0.22	4.6	0.87
Pain last 1 month (#2)	4.7	4.7	0.91	4.6	0.77
Current level of activity (#4)	4.8	4.1	0.082	4.6	0.68
Current level of school activity (#7)	4.8	4.2	0.047	4.9	0.44
Pain medication (#8)	4.9	4.7	0.28	4.7	0.62
Ability to do things around the house (#9)	5	4.2	0.14	4.6	0.35

<sup>a</sup>Number at the end question refers to the numbering of the questions on the SRS-24 outcome questionnaire.

<sup>b</sup>*p*-value comparing preoperative versus 6-month follow-up.

<sup>c</sup>*p*-value comparing preoperative versus final follow-up.

questionnaire SRS-24 was not constructed for small children, we also present results of those individual questions that are applicable for this age group (Table 5). These scores show a similar tendency with a postoperative decrease and return to preoperative level as the domain scores.

#### DISCUSSION

#### STRENGTHS AND LIMITATIONS

The study design was a prospective data collection with a radiographic follow-up rate of 100%. Validated patient outcome tool, SRS-24, was used for the HRQoL

evaluation. All the surgical procedures were carried out by the same orthopedic spine surgeon. The surgical technique was standardized, that is, PL hemivertebrectomy with monosegmental pedicle screw fixation and all were immobilized postoperative with both leg hip spica cast and rigid thoracolumbar orthosis. HRQoL evaluation included preoperative, 6 months, and 2-year follow-up.

It should be noted that because of the young age, the patients themselves were not able to fill out the questionnaires and required help from their parents. The SRS-24 has been designed to be used in the evaluation of treatment outcomes in adolescent idiopathic scoliosis (19). However, there was no other validated scoliosis-specific health-related quality of questionnaire available, when this follow-up study was planned and initiated in 2009. In addition, the SRS-22 questionnaire, which is a modification of the original SRS-24, has been shown to provide similar results as the early onset scoliosis questionnaire 24 (EOSQ-24) in congenital scoliosis with the strongest relationship between the age group between 0 and 5 years (22). The domains of the ŠRS questionnaire used in this questionnaire such daily activities outside the home may reflect more the QoL in teenagers and not in smaller children. The HRQoL assessment did not take into account the normal development during childhood, for example, starting to walk around the age of one. However, 29 out of 30 children had started to walk before the hemivertebrectomy.

The reliability to let caregivers answer instead of the patient has been evaluated previously and seems a reliable method (24,25,26). It is possible that not the same caregiver answered the questionnaire pre- and post-operatively. Although many of the children with congenital scoliosis presented with other associated anomalies, for example, cardiac or renal, none of these children had mental developmental problems, which could have affected the HRQoL assessment. Other limitations of this study include a relatively small patient group. Follow-up period was minimum 2 years, but as these children were operated all before the age of 10 years for a congenital scoliosis, a followup until skeletal maturity should be the goal.

#### COMPARISON WITH PREVIOUS DATA

Ruf and Harms were the first to describe a PL hemivertebrectomy with monosegmental pedicle screw technique (10). Pedicle fracture or pedicle screw pull out has been an issue with this otherwise effective technique for congenital scoliosis (11,12,13). Therefore, Hedequist et al. (11) introduced a three-rod instrumentation using bilateral pedicle screws and a hook construct between these two rods. In our practice, the third rod has been very prominent in younger children (less than 5 years). To reduce the forces acting on the pedicle screws, we have employed a technique of a temporary third rod using the hooks as an additional corrective maneuver and this third rod has been removed at the end of surgery. In addition, all patients have been casted into a both leg hip spica cast. These maneuvers seem to be useful, as we did not see any patient with postoperative pedicle fracture in this case series (Fig. 1).

A few studies have investigated the effects of hemivertebrectomy on the HRQoL in young children (10). The effect of immobilization at an early age on HRQoL has remained unknown. The difficulties encountered in this evaluation include their young age, and therefore, we asked their parents to fulfill these questionnaires (22). In accordance with our hypothesis, the long immobilization (cast 6 weeks and brace 3 months) decreased their QoL at 6 months, although the function domain of the SRS-24 improved further to final follow-up. Future research needs to address ways to decrease the incidence of skin-related complications.

#### CONCLUSION

Hemivertebrectomy at a mean age of 3.4 years provided 64% correction of scoliosis. Postoperative high hip spica cast prevented postoperative instrumentation failure in all 30 consecutive children, but three children (10%) developed deep SSI. The HRQoL as assessed using SRS-24 questionnaire filled out by caregivers suggested improvement in pain domain and high satisfaction.

## AUTHOR CONTRIBUTIONS

H.M.O. collected the data, analyzed the data, and wrote the manuscript. T.J. collected the data, analyzed the data, and edited the manuscript. I.J.H. performed the surgeries, and wrote the manuscript.

## DECLARATION OF CONFLICTING INTERESTS

The author(s) declared the following potential conflicts of interest with respect to the research, authorship, and/or publication of this article: H.M.O. and T.J. declare no conflict of interest. I.J.H. is a consultant for Medtronic International, and received grants and research funding from Medtronic International and Baxter International.

## ETHICAL CONSIDERATIONS

All procedures performed in studies involving human participants were in accordance with the ethical standards of the institutional research committee and with the 1964 Helsinki Declaration and its later amendments or comparable ethical standards. Ethical committee approval was obtained from the University Hospital (reference. no. ETMK 162/13/03/03/2008 and T08/035/19). As no patients were contacted, no informed consent was requested by the ethical committee.

## FUNDING

The author(s) disclosed receipt of the following financial support for the research, authorship, and/or publication of this article: The grants to the institution were received from Medtronic International and K2M via Innosurge.

# ORCID ID

Hanna M. Oksanen D https://orcid.org/0000-0002-9341-8443

# SUPPLEMENTAL MATERIAL

Supplemental material for this article is available online.

## REFERENCES

- 1. Konieczny M, Senyurt H, Krauspe R: Epidemiology of adolescent idiopathic scoliosis. J Child Orthop 2013;7(1):3–9.
- McMaster MJ: Congenital scoliosis. In: Weinstein SL (Ed.) The Pediatric Spine: Principles and Practices. Raven Press, New York; 1994, pp. 227–244.
- 3. Hedequist D, Emans J: Congenital scoliosis: A review and update. J Pediatr Orthop 2007;27(1):106–116.
- Pehrsson K, Larsson S, Oden A et al: Long-term follow-up of patients with untreated scoliosis. A study of mortality causes of death, and symptoms. Spine 1992;17:1091–1096.
- 5. Helenius I, Sponseller P, McClung A et al: Surgical and healthrelated quality-of-life outcomes of growing rod "graduates" with severe vs. moderate early-onset scoliosis. Spine 2019;15:698–706.
- Yang C, Zheng Z, Liu H et al: Posterior vertebral column resection in spinal deformity: A systematic review. Eur Spine J 2016;25(8):2368–2375.
- 7. Crostelli M, Mazza O, Mariani M: Posterior approach lumbar and thoracolumbar hemivertebra resection in congenital scoliosis in children under 10 years of age: Results with 3 years mean follow-up. Eur Spine J 2014;23(1):209–215.
- 8. Helenius I: Treatment strategies for early-onset scoliosis. EFORT Open Rev 2018;3(5):287–293.
- 9. Jalanko T, Rintala R, Puisto V et al: Hemivertebra resection for congenital scoliosis in young children. Spine 2010;36: 41–49.
- 10. Ruf M, Harms J: Posterior hemivertebra resection with transpedicular instrumentation: Early correction in children aged 1 to 6 years. Spine 2003;28:32–38.
- Hedequist D, Emans J, Proctor M: Three rod technique facilitates hemivertebra wedge excision in young children through a posterior only approach. Spine 2009;34:5–9.
- Guo J, Zhang J, Wang S et al: Surgical outcomes and complications of posterior hemivertebra resection in children younger than 5 years old. J Orthop Surg and Res 2016;11:1–7.

- Leidy NK, Revicki DA, Genesté B: Recommendations for evaluating the validity of quality of life claims for labeling and promotion. Value Health 1999;2(2):113–127.
- Helseth S, Misvaer N: Adolescents perceptions of quality of life: What it is and what matters. J Clin Nurs 2010;19:1454–1461.
- Edgar M, Mehta M: Long-term follow-up of fused and unfused idiopathic scoliosis. J Bone Joint Surg Br 1988;70(5):712–716.
- Fayers P, Machin D: Quality of Life: Assessment, Analysis and Interpretation of Patient-Reported Outcomes. Wiley, Chichester, 2000.
- 17. Danielsson A, Hasserius R, Ohlin A et al: Health-related quality of life in untreated versus brace-treated patients with adolescent idiopathic scoliosis. Spine 2010;35:199–205.
- Matsumoto H, Williams B, Park HY et al: The final 24-item early-onset Scoliosis Questionnaires (EOSQ-24): Validity, reliability and responsiveness. J Pediatr Orthop 2018;38(3):144–151.
- Helenius I, Remes V, Lamberg T et al: Long-term health-related quality of life after surgery for adolescent idiopathic scoliosis and spondylolisthesis. J Bone Joint Surg Am 2008;90(6):1231–1239.
- Merola A, Haher T, Brkaric M et al: A multicenter study of the outcomes of the surgical treatment of adolescent idiopathic scoliosis using the Scoliosis Research Society (SRS) outcome instrument. Spine 2002;27:2046–2051.
- Helenius L, Diarbakerli E, Grauers A et al: Back pain and quality of life after surgical treatment for adolescent idiopathic scoliosis at 5-year follow-up. comparison with healthy controls and patients with untreated idiopathic scoliosis. J Bone Joint Surgery 2019;101:1460–1466.
- Li Y, Burke MC, Gagnier J et al: Comparison of EOSQ-24 and SRS-22 scores in congenital scoliosis: A preliminary study. J Pediatr Orthop 2020;40(3):e182–e185.
- Cobb JR: Outline for the study of scoliosis. American Academy of Orthopaedic Surgeons. Instr Course Lect 1948;5:261–275.
- 24. Jokovic A, Locker D, Guyatt G: How well do parents know their children? Implications for proxy reporting of child healthrelated quality of life. Qual Life Res 2004;13(7):1297–1307.
- Eiser C, Morse R: Can parents rate their child's health-related quality of life? Results of a systematic review. Qual Life Res 2001;10:347–351.
- 26. Sheffler L, Hanley C, Bagley A et al: Comparison of self-reports and parent proxy-reports of function and quality of life of children with below-the-elbow deficiency. J Bone Joint Surg Am 2009;91(12):2852–2859.

Received: May 29, 2020 Accepted: April 30, 2021