



# Evaluation of [<sup>68</sup>Ga]Ga-NODAGA-RGD for PET Imaging of Rat Autoimmune Myocarditis

Arghavan Jahandideh<sup>1</sup>, Mia Ståhle<sup>1</sup>, Jenni Virta<sup>1</sup>, Xiang-Guo Li<sup>1</sup>, Heidi Liljenbäck<sup>1,2</sup>, Olli Moisio<sup>1</sup>, Juhani Knuuti<sup>1,3</sup>, Anne Roivainen<sup>1,2,3</sup> and Antti Saraste<sup>1,3,4\*</sup>

<sup>1</sup> Turku PET Centre, University of Turku, Turku, Finland, <sup>2</sup> Turku Center for Disease Modeling, University of Turku, Turku, Finland, <sup>3</sup> Turku PET Centre, Turku University Hospital, Turku, Finland, <sup>4</sup> Heart Center, Turku University Hospital and University of Turku, Turku, Finland

<sup>68</sup>Gallium-labeled The 1,4,7-triazacyclononane-1-glutaric acid-4,7-diacetic acid coniudated radiolabelled arginine-glycine-aspartic acid peptide ([68Ga]Ga-NODAGA-RGD) is a positron emission tomography (PET) tracer binding to cell surface receptor  $\alpha_{\nu}\beta_{3}$  integrin that is upregulated during angiogenesis and inflammation. We studied whether  $\alpha_{V}\beta_{3}$  targeting PET imaging can detect myocardial inflammation in a rat model of autoimmune myocarditis. To induce myocarditis, rats (n = 8) were immunized with porcine cardiac myosin in complete Freund's adjuvant on days 0 and 7. Control rats (n = 8) received Freund's adjuvant alone. On day 21, in vivo PET/CT imaging with [68Ga]Ga-NODAGA-RGD followed by ex vivo autoradiography and immunohistochemistry were carried out. Inflammatory lesions were detected histologically in the myocardium of 7 out of 8 immunized rats. In vivo PET images showed higher [68Ga]Ga-NODAGA-RGD accumulation in the myocardium of rats with inflammation than the non-inflamed myocardium of control rats (SUV<sub>mean</sub> 0.4  $\pm$  0.1 vs. 0.1  $\pm$  0.02; P = 0.00006). Ex vivo autoradiography and histology confirmed that [68Ga]Ga-NODAGA-RGD uptake co-localized with inflammatory lesions containing  $\alpha_{\nu}\beta_{3}$  integrin-positive capillary-like structures. A non-specific [<sup>68</sup>Ga]Ga-DOTA-(RGE)<sub>2</sub> tracer showed 76% lower uptake than [68Ga]Ga-NODAGA-RGD in the inflamed myocardium. Our results indicate that  $\alpha_{\nu}\beta_{3}$  integrin-targeting [^{68}Ga]Ga-NODAGA-RGD is a potential PET tracer for the specific detection of active inflammatory lesions in autoimmune myocarditis.

Keywords: angiogenesis,  $\alpha_{\nu}\beta_3$  integrin, inflammation, positron emission tomography, myocarditis

# INTRODUCTION

Myocarditis is defined as myocardial inflammation characterized by immune cell infiltration and myocyte necrosis, resulting from infectious or non-infectious initiators (1). Clinical sequelae of myocarditis include conduction disturbances, ventricular arrhythmias, and inflammatory cardiomyopathy defined as myocarditis associated with cardiac dysfunction (1).

Positron emission tomography (PET)/CT with 2-deoxy-2-[<sup>18</sup>F]fluoro-D-glucose ([<sup>18</sup>F]FDG) is a sensitive non-invasive imaging technique for the detection of myocardial inflammation. While

#### **OPEN ACCESS**

#### Edited by:

Ismaheel Lawal, University of Pretoria, South Africa

#### Reviewed by:

Alfred Ankrah, Korle Bu Teaching Hospital, Ghana Alfonso Waller, The State University of New Jersey, United States

> \*Correspondence: Antti Saraste antti.saraste@utu.fi

#### Specialty section:

This article was submitted to Nuclear Medicine, a section of the journal Frontiers in Medicine

Received: 26 September 2021 Accepted: 15 November 2021 Published: 15 December 2021

#### Citation:

Jahandideh A, Ståhle M, Virta J, Li X-G, Liljenbäck H, Moisio O, Knuuti J, Roivainen A and Saraste A (2021) Evaluation of [<sup>68</sup>Ga]Ga-NODAGA-RGD for PET Imaging of Rat Autoimmune Myocarditis. Front. Med. 8:783596. doi: 10.3389/fmed.2021.783596

1

cardiac [<sup>18</sup>F]FDG PET has shown good accuracy in the detection of cardiac inflammation, the non-specific physiological uptake of the [<sup>18</sup>F]FDG in the myocardium may limit its specificity and usefulness in monitoring active disease (2, 3). Recent studies have provided evidence that more specific identification of myocardial inflammatory lesions could be possible with alternative tracers (4–10).

Angiogenesis, which is known as the formation of new capillaries from pre-existing vessels, plays a role in the pathogenesis of various human diseases. Inflammatory cytokines are one of the key stimulants of angiogenesis (11). Studies have shown increased angiogenesis in cancer (12), ischaemic heart disease (13) as well as many inflammatory diseases, such as rheumatoid arthritis (14, 15), diabetic retinopathy (16), psoriasis (17), pulmonary sarcoidosis or fibrosis (18, 19), and atherosclerosis (20, 21).

The  $\alpha_{v}\beta_{3}$  integrin is a cell membrane glycoprotein receptor that is highly expressed on angiogenic endothelial cells, mediates their adhesion to the extracellular matrix, and functions as a regulator of angiogenesis (11, 22, 23). Radiolabelled arginine-glycine-aspartic acid (RGD) derivatives targeting  $\alpha_{\rm v}\beta_3$ integrin have been investigated as tracers to image angiogenesis in cancer, inflammation, and cardiovascular diseases (24). We have previously demonstrated that cardiac PET with radiolabelled RGD peptides, such as <sup>68</sup>Gallium-labeled 1,4,7triazacyclononane-1-glutaric acid-4,7-diacetic acid conjugated RGD peptide ([68Ga]Ga-NODAGA-RGD), can be used to detect  $\alpha_{v}\beta_{3}$  integrin expression after ischemic myocardial injury (25– 27). However,  $\alpha_{v}\beta_{3}$  integrin targeted imaging has not been investigated in myocarditis. We hypothesized that myocarditisassociated cardiac inflammation is associated with enhanced expression of  $\alpha_v \beta_3$  integrin in angiogenic endothelial cells and activated macrophages providing a target for imaging.

Here, we studied the expression of  $\alpha_{\nu}\beta_{3}$  integrin in myocardial inflammatory lesions and evaluated the feasibility of detecting myocardial inflammation in a rat model of autoimmune myocarditis using  $\alpha_{\nu}\beta_{3}$  targeted [<sup>68</sup>Ga]Ga-NODAGA-RGD PET.

# MATERIALS AND METHODS

### Animal Model and the Study Protocol

All animal experiments were approved by the National Animal Experiment Board in Finland and the Regional State Administrative Agency for Southern Finland. Autoimmune myocarditis was induced in rats as previously described (4). Briefly, eight male Lewis rats aged 6 to 8 weeks (weight in g, 287  $\pm$  17) were immunized with subcutaneous injections of 5 mg/ml pig cardiac myosin (M0531; Sigma Aldrich) in an equal volume of complete Freund's adjuvant supplemented with 1 mg/ml heat-killed and dried mycobacterium tuberculosis (F5881; Sigma Aldrich) into the hock of the left foot twice 7 days apart (days 0 and 7). To enhance the immunization effect, intraperitoneal injection of 250 ng/ml pertussis toxin (P2980; Sigma Aldrich) was also made on day 0. Eight male control Lewis rats (weight in g, 293.2  $\pm$  23) received the adjuvant alone into the hock of the left foot. All procedures were carried out under isoflurane anesthesia (1.5-2.5%) and buprenorphine (0.03 mg/kg) was being administered two times a day for 2 days after immunization for analgesia.

Positron emission tomography (PET) imaging with  $[{}^{68}Ga]Ga$ -NODAGA-RGD was performed 3 weeks after the first immunization (day 21). To visualize the myocardium, contrast-enhanced CT or  $[{}^{18}F]FDG$  PET imaging was carried out. At 100 min after imaging with  $[{}^{68}Ga]Ga$ -NODAGA-RGD, rats were euthanized and the heart and other organs were excised, weighed, and analyzed for the biodistribution of  $[{}^{68}Ga]Ga$ -NODAGA-RGD utilizing a gamma counter (Triathler 3''; Hidex, Turku, Finland) (4). The heart was frozen and sliced into serial transverse 20 and 8  $\mu$ m cryosections at 1 mm intervals from base to apex for autoradiography, histology, and immunostainings.

### Radiotracer

<sup>68</sup>Gallium-labeled 1,4,7-triazacyclononane-1-glutaric acid-4,7diacetic acid conjugated RGD peptide ([<sup>68</sup>Ga]Ga-NODAGA-RGD) was synthesized according to previously described procedures (27). The radiochemical purity was ≥ 99% and the molar activity was 18 ± 7.3 GBq/µmol (n = 9). A non-targeted peptide [<sup>68</sup>Ga]Ga-DOTA-E[c(RGEfK)]<sub>2</sub>, where  $E[c(RGEfk)]_2 =$  glutamic acid-[cyclo(arginyl-glycyl-glutamic acid-*D*-phenylalanine-lysine)], was used as a negative control as previously described (28).

# In vivo PET/CT Imaging

The rats were imaged using a small animal PET/CT device (Inveon Multimodality; Siemens Medical Solutions) after [<sup>68</sup>Ga]Ga-NODAGA-RGD injection under isoflurane anesthesia as previously described (4). The rats were injected with 50.8  $\pm$  2.8 MBq [<sup>68</sup>Ga]Ga-NODAGA-RGD intravenously and either a 10 min static PET acquisition starting at 60 min post-injection (n = 4 immunized rats and n = 8 controls) or a 90 min dynamic PET acquisition starting at the time of injection ( $6 \times 10$  s,  $4 \times 60$  s,  $5 \times 300$  s, and  $6 \times 600$  s frames, n = 4 immunized rats) was performed to study the kinetics of the tracer.

In order to localize the myocardium, a high-resolution CT was acquired in all animals immediately after the [<sup>68</sup>Ga]Ga-NODAGA-RGD PET injection 300  $\mu$ L intravascular iodinated contrast agent (eXia<sup>TM</sup> 160XL; Binitio Biomedical Inc.) as described earlier (4). In addition to CT, a 40 min static [<sup>18</sup>F]FDG (38.5 ± 2.9 MBq) PET acquisition starting at 20 min postinjection was carried out in 11 rats (n = 6 immunized rats and n = 5 controls) on day 20 to facilitate localization of the myocardium.

[<sup>68</sup>Ga]Ga-NODAGA-RGD PET images were co-registered with CT or [<sup>18</sup>F]FDG images using Carimas 2.9 software (Turku PET Center, Turku, Finland), and regions of interest (ROI) with uniform size were defined in the left ventricle (LV) myocardium in [<sup>68</sup>Ga]Ga-NODAGA-RGD images. In immunized rats, ROIs were drawn in myocardial areas roughly corresponding to inflammatory lesions in histology. In controls rats, ROIs were drawn in similar areas as in immunized rats. The uptake is expressed as mean standardized uptake value (SUV<sub>mean</sub>) and was compared between inflammatory lesions of immunized rats and the non-inflamed myocardium of control rats. Blood pool activity

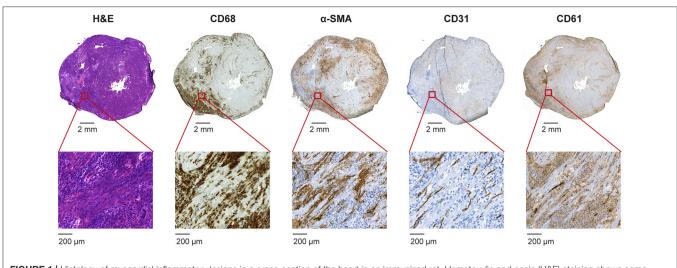

**FIGURE 1** Histology of myocardial inflammatory lesions in a cross-section of the heart in an immunized rat. Hematoxylin and eosin (H&E) staining shows some diffuse inflammation and a large inflammatory lesion in the inferior wall of the left ventricle extending to the right ventricular wall characterized by infiltrated inflammatory cells and myocyte necrosis. Immunostaining (brown color) shows dense infiltrates of CD68-positive macrophages, some  $\alpha$ -smooth muscle actin ( $\alpha$ -SMA)-positive myofibroblasts as well as a dense capillary network of CD31-positive endothelial cells. Staining with CD61 antibody indicates that some of the capillaries express integrin  $\beta_3$ .

was measured as the average of ROIs drawn in the LV cavity and inferior vena cava. Additional ROIs were drawn in the lung, liver, kidney, and foreleg muscle. Decay-corrected time-activity curves (TACs) were extracted from dynamic image data.

# *Ex vivo* Autoradiography, Histology, and Immunostainings

For histology,  $20 \,\mu$ m cryosections were stained with H&E. For immunohistochemistry, adjacent serial  $8 \,\mu$ m cryosections were stained with a monoclonal mouse anti-rat CD68 (1:1000, MCA341GA, Bio-Rad, Hercules, CA, USA) to detect macrophages, a monoclonal mouse anti-rat CD61 antibody (dilution 1:500, MCA1773, Bio-Rad, Hercules, CA, USA) to detect integrin  $\beta$ 3 chain, a polyclonal rabbit antirat CD31 antibody (1:200, NB100-2284, Novus Biologicals, Centennial, CO, USA) to detect endothelial cells, and monoclonal mouse anti-  $\alpha$ -smooth muscle actin ( $\alpha$ -SMA) antibody (1:12,000, A5228-200, Sigma-Aldrich, St. Louis, MO, USA) to detect myofibroblasts.

Uptake of [<sup>68</sup>Ga]Ga-NODAGA-RGD in the inflamed and non-inflamed myocardium was analyzed by *ex vivo* digital autoradiography of 20  $\mu$ m tissue sections as previously described (4). Multiple ROIs were drawn in the inflamed and noninflamed myocardium in co-registered autoradiographs and images of H&E stainings of the same sections using TINA<sup>TM</sup> 2.10f software (Raytest Isotopenmessgeräte GmbH., Straubenhardt, Germany). Inflamed myocardium was defined as the presence of inflammatory cell infiltrate and signs of myocyte necrosis in the H&E-stained section. Non-inflamed myocardium was defined as the absence of both inflammations in the H&E-stained section and CD68 positive macrophages in a serial tissue section. The whole area of histologically inflamed myocardium was sampled, whereas the non-inflamed myocardium was sampled using multiple, uniformly sized ROIs. The results are as average photostimulated luminescence per square millimeter (PSL/mm<sup>2</sup>).

### Studies With Non-specific [<sup>68</sup>Ga]Ga-DOTA-E[c(RGEfK)]<sub>2</sub> Peptide

To study the specificity of  $[^{68}$ Ga]Ga-NODAGA-RGD uptake in cardiac inflammatory lesions, uptake of a non-specific control peptide  $[^{68}$ Ga]Ga-DOTA-E[c(RGEfK)]<sub>2</sub> was analyzed in three immunized rats (weight in g, 310.3 ± 6.6). The rats were injected with 52.4 ± 0.8 MBq  $[^{68}$ Ga]Ga-DOTA-E[c(RGEfK)]<sub>2</sub> via the tail vein and euthanized at 90 min post-injection. Then, tracer biodistribution was analyzed and *ex vivo* autoradiography of 20  $\mu$ m cryosections of the myocardium was performed as described above.

### **Statistical Analysis**

Formal power calculation was not performed for this exploratory study. However, uptake of [<sup>68</sup>Ga]DOTA-RGD in healthy myocardium (SUV  $0.19 \pm 0.02$ ) in a previous study (26) indicated that it was possible to detect at least 20% difference in tracer uptake with a sample size of 6 rats at 90% probability and the alpha value of 0.05. All data are expressed as mean  $\pm$ *SD*. Statistical analysis was performed with GraphPad Prism 6 Software. Unpaired or paired Student's *t*-test was used for single comparisons between two groups with normally distributed data. The statistical significance threshold was P < 0.05.

# RESULTS

### Histology

Histological analysis showed that of the eight immunized rats, seven (78%) developed wide-spread cardiac inflammatory lesions, whereas none of the eight control rats developed any inflammatory lesions (**Figure 1**).

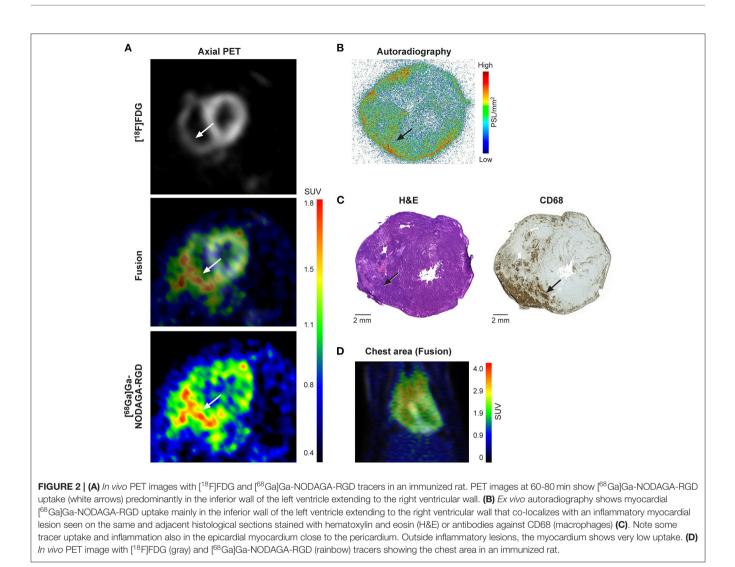

The inflammatory lesions were characterized by intense inflammatory cell infiltration and myocyte necrosis. Consistent with our previous findings in this model (4), the immunohistochemical staining revealed that CD68-positive macrophages are the most abundant inflammatory cells in the lesions. Positive  $\alpha$ -SMA staining indicates the presence of myofibroblasts and CD31 positive staining shows the presence of capillary network within the inflammatory lesions (**Figure 1**). CD61 staining co-localized in the same areas with CD31-positive staining and there were capillary-like structures showing positive staining (**Figure 1**).

#### In vivo PET/CT Imaging

In vivo [<sup>68</sup>Ga]Ga-NODAGA-RGD PET/CT images showed visually increased tracer uptake in the myocardium of all immunized rats with histological inflammation (n = 7), while there was no visible tracer uptake in the myocardium of the immunized rat without inflammation (n = 1) or control rats (n = 8) (**Figure 2**).

Analysis of the kinetics of [<sup>68</sup>Ga]Ga-NODAGA-RGD uptake based on TACs demonstrated that tracer uptake in the inflamed myocardium was most stable after 30 min postinjection (**Figure 3A**).

The uptake of the [<sup>68</sup>Ga]Ga-NODAGA-RGD at 60– 80 min post-injection was significantly higher in the inflamed myocardium compared to the non-inflamed myocardium of control rats (SUV<sub>mean</sub>,  $0.4 \pm 0.1$  vs.  $0.1 \pm 0.02$ ; P = 0.00006, **Figure 3B**). The blood SUV<sub>mean</sub>, was  $0.3 \pm 0.1$  (p = 0.09 vs. inflamed myocardium) and the uptake ratio between inflamed myocardium and blood was  $1.4 \pm 0.5$ .

# *Ex vivo* Autoradiography and Biodistribution

The results of  $[^{68}Ga]Ga$ -NODAGA-RGD biodistribution at 100 min are shown in **Table 1**. Tracer uptake was higher in the myocardium than in blood in both immunized and control rats (P < 0.01). Compared with control rats, tracer accumulation was higher in the hearts and lymph nodes (mediastinal and axillary) in the immunized rats. Notably, in addition to the heart,

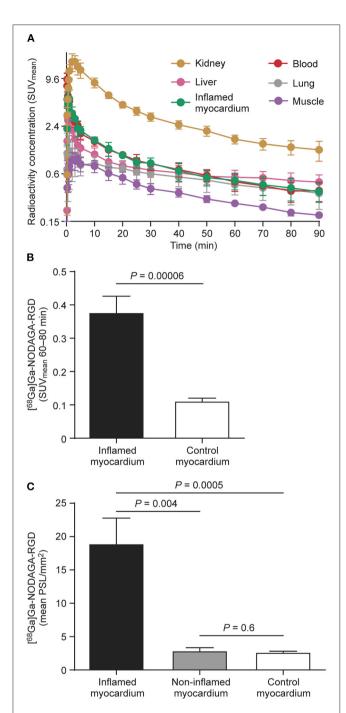

**FIGURE 3 | (A)** Time-activity curves of [<sup>68</sup>Ga]Ga-NODAGA-RGD from rats with autoimmune myocarditis (n = 4) shows that tracer uptake (mean standardized uptake value, SUV<sub>mean</sub>) remains numerically slightly higher in inflamed myocardium than in blood. Bars indicate standard deviation. Note that the y-axis is on a logarithmic scale. **(B)** The average myocardial [<sup>68</sup>Ga]Ga-NODAGA-RGD uptake (SUV<sub>mean</sub>) 60–80 min after injection significantly increased in the inflamed myocardium (n = 7) as compared to the myocardium of control rats (n = 8). **(C)** Bars demonstrate [<sup>68</sup>Ga]Ga-NODAGA-RGD uptake by *ex vivo* autoradiography as mean photo-stimulated luminescence per square millimeter (PSL/mm<sup>2</sup>) in inflamed myocardium (n = 7), and myocardium of control rats (n = 8). Values are mean  $\pm$  *SD*; unpaired *t*-tests for comparisons of inflamed and non-inflamed myocardium.

	Immunized rats $(n = 7)$	Control rats $(n = 8)$	P-value
Blood	0.16 ± 0.10	$0.14 \pm 0.05$	0.80
Heart	$0.34\pm0.10$	$0.21\pm0.08$	0.029*
Intestine without content	$1.44\pm0.32$	$2.61 \pm 1.37$	0.07
Kidney	$2.24\pm0.87$	$3.19 \pm 1.59$	0.23
Liver	$0.62 \pm 0.17$	$1.12\pm0.69$	0.12
Lung	$0.64\pm0.21$	$0.89\pm0.47$	0.26
Lymph node	$0.72\pm0.19$	$0.39\pm0.72$	0.05*
Muscle	$0.11\pm0.03$	$0.15\pm0.07$	0.29
Plasma	$0.32\pm0.16$	$0.25\pm0.10$	0.41
Pancreas	$0.30\pm0.08$	$0.58\pm0.45$	0.18
Spleen	$0.80\pm0.30$	$1.79 \pm 1.42$	0.14
Thymus	$0.43\pm0.15$	$0.40\pm0.20$	0.80
Urine	$32.98\pm6.30$	$34.42\pm5.73$	0.70
White adipose tissue	$0.10\pm0.03$	$0.09\pm0.05$	0.84

TABLE 1 | Ex vivo biodistribution of [68Ga]Ga-NODAGA-RGD in rats at 100 min

The results are expressed as SUVs (mean  $\pm$  SD).

after intravenous injection.

\*A statistically significant difference based on Student's t-test.

inflammation was evident in the lymph nodes of immunized rats by histology (**Supplementary Figure 1**).

Autoradiography showed focally increased [<sup>68</sup>Ga]Ga-NODAGA-RGD uptake in the LV myocardium of immunized rats colocalizing with histological inflammatory lesions. Tracer uptake was low in the non-inflamed myocardium of immunized rats or myocardium of controls. Quantitatively, the average [<sup>68</sup>Ga]Ga-NODAGA-RGD uptake in the inflamed area was 6.7  $\pm$  3.0-fold higher than the uptake in the non-inflamed area of immunized rats (19  $\pm$  9.3 vs. 2.9  $\pm$  1.1 PSL/mm<sup>2</sup>; *P* = 0.004) and 7.1  $\pm$  3.5-fold higher than controls (2.7  $\pm$  0.4 PSL/mm<sup>2</sup> *n* = 8; *P* = 0.0005; **Figure 3C**).

# Studies With Non-specific [<sup>68</sup>Ga]Ga-DOTA-E[c(RGEfK)]<sub>2</sub>

*Ex vivo* autoradiography showed that uptake of non-specific  $[{}^{68}$ Ga]Ga-DOTA-E[c(RGEfK)]<sub>2</sub> in histologically confirmed inflammatory lesions of three immunized rats was 76% lower as compared to  $[{}^{68}$ Ga]Ga-NODAGA-RGD in inflammatory lesions of seven immunized rats (4.5 ± 0.6 vs. 19 ± 9.3 PSL/mm<sup>2</sup>; *P* = 0.04). The average  $[{}^{68}$ Ga]Ga-DOTA-E[c(RGEfK)]<sub>2</sub> uptakes in the inflamed area was higher than the uptake in the non-inflamed area of those three immunized rats (4.5 ± 0.6 vs. 0.9 ± 0.3 PSL/mm<sup>2</sup>; *P* = 0.004) but lower than the uptake of  $[{}^{68}$ Ga]Ga-NODAGA-RGD in the inflamed area.

#### DISCUSSION

We demonstrated that [<sup>68</sup>Ga]Ga-NODAGA-RGD shows specific uptake in inflammatory myocardial lesions in a rat model of autoimmune myocarditis. *Ex vivo* autoradiography

showed more than six times higher [<sup>68</sup>Ga]Ga-NODAGA-RGD uptake in inflammatory lesions of immunized rats as compared with the non-inflamed myocardium. The uptake was significantly higher than that of a non-specific tracer indicating a high degree of specific binding. The [<sup>68</sup>Ga]Ga-NODAGA-RGD signal was modestly, but significantly higher in the inflamed than non-inflamed myocardium also in *in vivo* PET images.

Rat model of autoimmune myocarditis is a well-established model of myocarditis, which has been shown to represent features of human giant cell myocarditis eventually progressing to dilated cardiomyopathy (29-31). The model is characterized by the high prevalence of macrophages in the inflammatory lesions (4). We provided evidence that  $\alpha_{v}\beta_{3}$  integrin is expressed in this model at 21 d after first immunization when the peak in acute inflammation in this model occurs (29, 30).  $\alpha_v\beta_3$  integrin mediates angiogenesis and plays a role in the regulation of macrophage responses during inflammation (21, 22, 32, 33). We found a capillary network within the inflammatory lesions and capillary-like structures that were stained with integrin  $\beta_3$  antibodies. Thus, we suggest that [<sup>68</sup>Ga]Ga-NODAGA-RGD uptake is associated with the presence of angiogenesis in the inflammatory lesions similar to that observed after an ischemic myocardial injury (24-26). However, it has been demonstrated that  $\alpha_{v}\beta_{3}$  integrin can also be expressed by macrophages that were also present in inflammatory lesions (21, 32). Consistent with the interplay between angiogenesis and inflammation, our results indicate that imaging of  $\alpha_{\nu}\beta_{3}$  integrin expression is a potential target for imaging myocardial inflammatory activity in myocarditis.

Imaging of  $\alpha_{v}\beta_{3}$  expression in inflamed myocardium by [<sup>68</sup>Ga]Ga-NODAGA-RGD offers a potential approach for the non-invasive assessment of myocarditis. Our study revealed that [<sup>68</sup>Ga]Ga-NODAGA-RGD shows specific uptake in the inflamed myocardium with increased  $\alpha_{v}\beta_{3}$  integrin expression detectable by in vivo PET imaging. This was confirmed by injection of a nonspecific tracer [68Ga]Ga-DOTA-E[c(RGEfK)]<sub>2</sub>, which showed 76% lower uptake. Our results also suggest that [68Ga]Ga-NODAGA-RGD PET provides a relatively high contrast between inflamed and non-inflamed myocardium (6.7  $\pm$  3.0) that is similar to or even higher than with other tracers evaluated in the same animal model, such as  $[^{18}F]$ -FOL (7.8  $\pm$  1.4) (4),  $[^{18}F]FDG$  (3.4 ± 0.7) (5), or  $[^{11}C]$  methionine (2.1 ± 0.2) (5). We have previously shown in a rat model of myocardial infarction that measurement of SUV in static images showed comparable results to kinetic modeling of distribution volume of [<sup>68</sup>Ga]DOTA-RGD uptake simplifying in vivo analysis (26). The fact that  $[^{68}Ga]Ga$ -NODAGA-RGD, like other  $\alpha_v\beta_3$  targeted tracers, have been previously used in humans, may facilitate clinical studies on this approach also in the setting of myocarditis (24, 34).

The biodistribution result showed increased accumulation of [<sup>68</sup>Ga]Ga-NODAGA-RGD in the lymph nodes of immunized rats that is most likely attributed to inflammation in these tissues (**Supplementary Figure 1**). This is consistent with the common involvement of mediastinal lymph nodes in inflammatory cardiac disease (1).

There are some limitations in our experimental study. One is that we were not able to directly compare uptake of [68Ga]Ga-NODAGA-RGD in inflamed myocardium with that of [<sup>18</sup>F]FDG, because of suppression of physiological [<sup>18</sup>F]FDG uptake in the myocardium was not successful in our model. Another limitation of our study is a relatively weak signal of the inflamed myocardium compared to the adjacent liver in in vivo PET images with [68Ga]Ga-NODAGA-RGD. Due to weak signal, the low resolution of PET images, and diffuse inflammatory lesions, comparison of [68Ga]Ga-NODAGA-RGD uptake between inflamed and adjacent noninflamed myocardium of immunized rats was not feasible in in vivo images, but was evident by ex vivo autoradiography. The exact role of  $\alpha_{v}\beta_{3}$  integrin and angiogenesis in myocarditis is currently uncertain and therefore, our results should be considered only as an initial proof that [68Ga]Ga-NODAGA-RGD imaging can detect myocardial inflammatory lesions.

In conclusion, [<sup>68</sup>Ga]Ga-NODAGA-RGD is specifically taken up in myocardial inflammatory lesions indicating increased  $\alpha_v\beta_3$ integrin expression in a rat model of autoimmune myocarditis. Targeted PET imaging of  $\alpha_v\beta_3$  integrin is a potential approach for the detection of active myocardial inflammation.

# DATA AVAILABILITY STATEMENT

The original contributions presented in the study are included in the article/**Supplementary Material**, further inquiries can be directed to the corresponding author/s.

# ETHICS STATEMENT

The animal study was reviewed and approved by the National Animal Experiment Board in Finland and the Regional State Administrative Agency for Southern Finland.

# **AUTHOR CONTRIBUTIONS**

AS, AR, and JK contributed to study design, supervision, data analysis, and funding acquisition. AJ contributed to data collection, data analysis, and wrote the first draft of the manuscript. X-GL, MS, JV, HL, and OM contributed to data collection. All authors contributed to the writing of the manuscript and approved the submitted version of the manuscript.

# FUNDING

This study was financially supported by grants from the Academy of Finland (310136 and 343152), Jane and Aatos Erkko Foundation, Finnish Foundation for Cardiovascular Research, the Finnish Medical Foundation, Sigrid Jusélius Foundation, and State Research Funding from the Hospital District of Southwest Finland.

#### ACKNOWLEDGMENTS

The authors thank Aake Honkaniemi for assistance in PET studies, Marja-Riitta Kajaala and Erica Nyman (Histology Core, Institute of Biomedicine, University of Turku) for tissue sectioning and immunohistochemical staining, and Timo Kattelus for assistance in the preparation of figures.

#### REFERENCES

- Caforio AL, Pankuweit S, Arbustini E, Basso C, Gimeno-Blanes J, Felix SB, et al. Current state of knowledge on etiology, diagnosis, management, and therapy of myocarditis: a position statement of the European Society of Cardiology Working Group on Myocardial and Pericardial Diseases. *Eur Heart J.* (2013) 34:2636–48. doi: 10.1093/eurheartj/ eht210
- Slart RHJA, Glaudemans A WJM, Lancellotti P, Hyafil F, Blankstein R, Schwartz RG, et al. A joint procedural position statement on imaging in cardiac sarcoidosis: from the Cardiovascular and Inflammation & Infection Committees of the European Association of Nuclear Medicine, the European Association of Cardiovascular Imaging, and the American Society of Nuclear Cardiology. *Eur Heart J Cardiovasc Imaging.* (2017) 18:1073–89. doi: 10.1093/ehjci/j ex146
- Tang R, Wang JT, Wang L, Le K, Huang Y, Hickey AJ, et al. Impact of patient preparation on the diagnostic performance of <sup>18</sup>F-FDG PET in cardiac sarcoidosis: A systematic review and meta-analysis. *Clin Nucl Med.* (2016) 41:e327–339. doi: 10.1097/RLU.0000000000 001063
- Jahandideh A, Uotila S, Stahle M, Virta J, Li XG, Kytö V, et al. Folate Receptor β Targeted PET Imaging of Macrophages in Autoimmune Myocarditis. J Nucl Med. (2020) 61:1643–9. doi: 10.2967/jnumed.119.241356
- Maya Y, Werner RA, Schütz C, Wakabayashi H, Samnick S, Lapa C, et al. <sup>11</sup>C-Methionine PET of myocardial inflammation in a rat model of experimental autoimmune myocarditis. *J Nucl Med.* (2016) 57:1985– 90. doi: 10.2967/jnumed.116.174045
- Martineau P, Pelletier-Galarneau M, Juneau D, Leung E, Nery PB, de Kemp R, et al. Imaging cardiac sarcoidosis WITH FLT-PET compared with FDG/perfusion-PET: A prospective pilot study. *JACC Cardiovasc Imaging.* (2019) 12:2280–1. doi: 10.1016/j.jcmg.2019. 06.020
- Lapa C, Reiter T, Kircher M, Schirbel A, Werner RA, Pelzer T, et al. Somatostatin receptor based PET/CT in patients with the suspicion of cardiac sarcoidosis: an initial comparison to cardiac MRI. Oncotarget. (2016) 7:77807–14. doi: 10.18632/oncotarget. 12799
- Gormsen LC, Haraldsen A, Kramer S, Dias AH, Kim WY, Borghammer P, et al. dual tracer <sup>68</sup>Ga-DOTANOC PET/CT and <sup>18</sup>F-FDG PET/CT pilot study for detection of cardiac sarcoidosis. *EJNMMI Res.* (2016) 6:52. doi: 10.1186/s13550-016-0207-6
- Kim GR, Paeng JC, Jung JH, Moon BS, Lopalco A, Denora N, et al. Assessment of TSPO in a rat experimental autoimmune myocarditis model: A comparison study between [<sup>18</sup>F]Fluoromethyl-PBR28 and [<sup>18</sup>F]CB251. Int J Mol Sci. (2018) 19:276. doi: 10.3390/ijms190 10276
- Lapa C, Reiter T, Li X, Werner RA, Samnick S, Jahns R, et al. Imaging of myocardial inflammation with somatostatin receptor based PET/CT - A comparison to cardiac MRI. *Int J Cardiol.* (2015) 194:44– 9. doi: 10.1016/j.ijcard.2015.05.073
- Fam NP, Verma S, Kutryk M, Stewart DJ. Clinician guide to angiogenesis. Circulation. (2003) 108:2613–8. doi: 10.1161/01.CIR.0000102939.04279.75
- 12. Aguilar-Cazares D, Chavez-Dominguez R, Carlos-Reyes A, et al. Contribution of angiogenesis to inflammation and cancer. *Front Oncol.* (2019) 9:1399.

# SUPPLEMENTARY MATERIAL

The Supplementary Material for this article can be found online at: https://www.frontiersin.org/articles/10.3389/fmed. 2021.783596/full#supplementary-material

Supplementary Figure 1 | Histology of the left axillary lymph node in an immunized rat stained with hematoxylin and eosin (H&E) or antibodies against CD68 (macrophages).

- Wu W, Li X, Zuo G, Pu J, Wu X, Chen S. The role of angiogenesis in coronary artery disease: a double-edged sword: intraplaque angiogenesis in physiopathology and therapeutic angiogenesis for treatment. *Curr Pharm Des.* (2018) 24:451–64. doi: 10.2174/1381612824666171227220815
- Marrelli A, Cipriani P, Liakouli V, Carubbi F, Perricone C, Perricone R, et al. Angiogenesis in rheumatoid arthritis: A disease specific process or a common response to chronic inflammation? *Autoimmun Rev.* (2011) 10:595– 8. doi: 10.1016/j.autrev.2011.04.020
- Elshabrawy HA, Chen Z, Volin MV, Ravella S, Virupannavar S, Shahrara S. The pathogenic role of angiogenesis in rheumatoid arthritis. *Angiogenesis*. (2015) 18:433–48. doi: 10.1007/s10456-015-9477-2
- Rezzola S, Loda A, Corsini M, Semeraro F, Annese T, Presta M, et al. Angiogenesis-inflammation cross talk in diabetic retinopathy: novel insights from the chick embryo chorioallantoic membrane/human vitreous platform. *Front Immunol.* (2020) 11:581288. doi: 10.3389/fimmu.2020.581288
- Guérard S, Pouliot R. The role of angiogenesis in the pathogenesis of psoriasis: mechanisms and clinical implications. J Clin Exp Dermatol Res. (2012) S2:007. doi: 10.4172/2155-9554.S2-007
- Antoniou KM, Tzouvelekis A, Alexandrakis MG, Sfiridaki K, Tsiligianni I, Rachiotis G, et al. Different angiogenic activity in pulmonary sarcoidosis and idiopathic pulmonary fibrosis. *Chest.* (2006) 130:982–8. doi: 10.1378/chest.130.4.982
- Ziora D, Jastrzebski D, Adamek M. Czuba Z, Kozielski JJ, Grzanka A, et al. Circulating concentration of markers of angiogenic activity in patients with sarcoidosis and idiopathic pulmonary fibrosis. *BMC Pulm Med.* (2015) 15:113. doi: 10.1186/s12890-015-0110-3
- Camaré C, Pucelle M, Nègre-Salvayre A, Salvayre R. Angiogenesis in the atherosclerotic plaque. *Redox Biol.* (2017) 12:18– 34. doi: 10.1016/j.redox.2017.01.007
- Antonov AS, Kolodgie FD, Munn DH, Gerrity RG. Regulation of macrophage foam cell formation by alphaVbeta3 integrin: potential role in human atherosclerosis. *Am J Pathol.* (2004) 165:247–58. doi: 10.1016/s0002-9440(10)63293-2
- Carmeliet P, Jain RK. Molecular mechanisms and clinical applications of angiogenesis. *Nature*. (2011) 473:298–307. doi: 10.1038/nature 10144
- Eliceiri BP, Cheresh DA. The role of alphav integrins during angiogenesis: insights into potential mechanisms of action and clinical development. J Clin Invest. (1999) 103:1227–30. doi: 10.1172/JCI6869
- 24. Chen H, Niu G, Wu H, Chen X. Clinical Application of Radiolabeled RGD Peptides for PET Imaging of Integrin  $\alpha\nu\beta3$ . *Theranostics.* (2016) 6:78–92. doi: 10.7150/thno.13242
- 25. Sherif HM, Saraste A, Nekolla SG, Weidl E, Reder S, Tapfer A, et al. Molecular imaging of early  $\alpha\nu\beta3$  integrin expression predicts long-term left-ventricle remodeling after myocardial infarction in rats. *J Nucl Med.* (2012) 53:318–23. doi: 10.2967/jnumed.111.091652
- 26. Kiugel M, Dijkgraaf I, Kaytö V, Helin S, Liljenbäck H, Saanijoki T, et al. Dimeric [<sup>68</sup>Ga]DOTA-RGD peptide targeting  $\alpha v\beta$  3 integrin reveals extracellular matrix alterations after myocardial infarction. *Mol Imaging Biol.* (2014) 16:793–801. doi: 10.1007/s11307-014-0752-1
- 27. Grönman, M, Tarkia, M, Kiviniemi T, Halonen P, Kuivanen A, Savunen T, et al. Imaging of ανβ3 integrin expression in experimental myocardial ischemia with [<sup>68</sup>Ga]NODAGA-RGD positron emission tomography. *J Transl Med.* (2017) 15:144. doi: 10.1186/s12967-017-1245-1

- Siitonen R, Peuhu E, Autio A, Liljenbäck H, Mattila E, Metsälä O, et al. <sup>68</sup>Ga-DOTA-E[c(RGDfK)]2 PET Imaging of SHARPIN-Regulated Integrin Activity in Mice. J Nucl Med. (2019) 60:1380–7. doi: 10.2967/jnumed.118.2 22026
- Kodama M, Matsumoto Y, Fujiwara M, Masani F, Izumi T, Shibata A, et al. novel experimental model of giant cell myocarditis induced in rats by immunization with cardiac myosin fraction. *Clin Immunol Immunopathol.* (1990) 57:250–62. doi: 10.1016/0090-1229(90)90039-s
- Kodama M. H Hanawa, M Saeki, H Hosono, T Inomata, K Suzuki, Shibata A. Rat dilated cardiomyopathy after autoimmune giant cell myocarditis. *Circ Res.* (1994) 75:278–84. doi: 10.1111/j.1365-2249.1992.tb 07951.x
- Błyszczuk P. Myocarditis in Humans and in Experimental Animal Models. Front Cardiovasc Med. (2019) 6:64. doi: 10.3389/fcvm.2019.00064
- Brooks PC, Clark RA, Cheresh DA. Requirement of vascular integrin alpha v beta 3 for angiogenesis. *Science*. (1994) 264:569– 71. doi: 10.1126/science.7512751
- Antonov AS, Antonova GN, Munn DH, Mivechi N, Lucas R, Catravas JD, et al. αVβ3 integrin regulates macrophage inflammatory responses via PI3 kinase/Akt-dependent NF-κB activation. J Cell Physiol. (2011) 226:469– 76. doi: 10.1002/jcp.22356
- Gnesin S, Mitsakis P, Cicone F, Deshayes E, Dunet V, Gallino AF. First inhuman radiation dosimetry of 68Ga-NODAGA-RGDyK. *EJNMMI Res.* (2017) 7:43. doi: 10.1186/s13550-017-0288-x

**Conflict of Interest:** AS received consultancy or speaker fees from Amgen, Astra Zeneca, Boehringer Ingelheim, Abbott, and Bayer not related to the present study. JK received consultancy fees from GE Healthcare and AstraZeneca and speaker fees from GE Healthcare, Bayer, and Lundbeck. Boehringer-Ingelheim and Merck, outside of the submitted work.

The remaining authors declare that the research was conducted in the absence of any commercial or financial relationships that could be construed as a potential conflict of interest.

**Publisher's Note:** All claims expressed in this article are solely those of the authors and do not necessarily represent those of their affiliated organizations, or those of the publisher, the editors and the reviewers. Any product that may be evaluated in this article, or claim that may be made by its manufacturer, is not guaranteed or endorsed by the publisher.

Copyright © 2021 Jahandideh, Ståhle, Virta, Li, Liljenbäck, Moisio, Knuuti, Roivainen and Saraste. This is an open-access article distributed under the terms of the Creative Commons Attribution License (CC BY). The use, distribution or reproduction in other forums is permitted, provided the original author(s) and the copyright owner(s) are credited and that the original publication in this journal is cited, in accordance with accepted academic practice. No use, distribution or reproduction is permitted which does not comply with these terms.