



Liprin- α 1 Expression in Tumor-Infiltrating Lymphocytes Associates with Improved Survival in Patients with HPV-Positive Oropharyngeal Squamous Cell Carcinoma

Anni Sjöblom¹ · Henna Pehkonen² · Lauri Jouhi³ · Outi Monni⁴ · Reija Randén-Brady¹ · Piia-Riitta Karhemo² · Jussi Tarkkanen¹ · Caj Haglund⁵ · Petri Mattila³ · Antti Mäkitie^{3,6,9} · Jaana Hagström^{7,8} · Timo Carpén⁹

Received: 31 March 2023 / Accepted: 3 June 2023

© The Author(s) 2023

Abstract

Background Liprin- α 1 is a scaffold protein involved in cell adhesion, motility, and invasion in malignancies. Liprin- α 1 inhibits the expression of metastatic suppressor CD82 in cancers such as oral carcinoma, and the expression of these proteins has been known to correlate negatively. The role of these proteins has not been previously studied in human papillomavirus (HPV)-related head and neck cancers. Our aim was to assess the clinical and prognostic role of liprin- α 1 and CD82 in HPV-positive oropharyngeal squamous cell carcinoma (OPSCC) in comparison to HPV-negative OPSCC.

Methods The data included 139 OPSCC patients treated at the Helsinki University Hospital (HUS) during 2012–2016. Immunohistochemistry was utilized in HPV determination and in biomarker assays. Overall survival (OS) was used in the survival analysis.

Results Stronger expression of liprin- α 1 in tumor-infiltrating lymphocytes (TILs) was linked to lower cancer stage ($p < 0.001$) and HPV positivity ($p < 0.001$). Additionally, we found an association between elevated expression of liprin- α 1 and weak expression of CD82 in tumor cells ($p = 0.029$). In survival analysis, we found significant correlation between favorable OS and stronger expression of liprin- α 1 in TILs among the whole patient cohort ($p < 0.001$) and among HPV-positive patients ($p = 0.042$).

Conclusions Increased liprin- α 1 expression in the TILs is associated with favorable prognosis in OPSCC, especially among HPV-positive patients.

Keywords OPSCC · HPV · Prognosis · Biomarker

Introduction

Oropharyngeal squamous cell carcinoma (OPSCC) is a form of head and neck malignancy that has been associated with adverse prognosis (5-year survival 50–80%) [1]. Currently, the majority of newly diagnosed OPSCC patients carry human papillomavirus (HPV) [2], and the characteristics of HPV-positive OPSCC differ clearly from the HPV-negative form of the disease [3]. Thus, HPV-positive OPSCC has been established as a separate disease entity [4]. In addition to HPV, smoking and heavy alcohol use are patient characteristics known to increase the risk of OPSCC as well as to affect patient survival [5]. An ongoing discussion on

whether the treatment of HPV-positive OPSCC should be de-escalated continues, but to date, there remain no conclusive findings resulting in de-escalation recommendations [6]. Further information on the role of HPV in treatment response and tumor pathogenesis is desired.

The incidence of HPV-positive OPSCC in particular has been rising rapidly in the Western world, partly because of the spread of HPV [7]. Despite the improved survival of HPV-positive OPSCC [5], HPV-negative OPSCC remains a burden on healthcare, as well as on the quality of patient's life, due to complicating factors such as common recurrences and adverse treatment responses [5]. Thus, to improve outcomes, advocating for the customization of treatment modalities such as immunotherapies is crucial, and polishing diagnostic methods is desirable. Incorporating biomarkers in the management of other malignancies has been known to facilitate the development of individualized, targeted

Jaana Hagström and Timo Carpén contributed equally to this work.

Extended author information available on the last page of the article

treatments [8]. Similarly, biomarkers could provide potential benefits in the management of OPSCC. Biomarker assays include various benefits, most significantly the prospects of monitoring the disease as well as assessing survival and treatment responses [9]. However, the introduction of biomarkers into clinical use is challenging [10]. To date, aside from HPV/p16 determinations [11], biomarker assays have not been used in the selection of treatment modalities among OPSCC patients.

The objective of our study was to assess the role of two tissue-specific biomarkers known as liprin- α 1 and CD82 in OPSCC. Both markers are proteins known to have separate functions in cellular motility and adhesion [12, 13]. Liprin- α 1 has been observed to possess cancer-promoting abilities, and elevated expression has been linked with impaired prognosis in head and neck cancers, as well as in breast cancers [14–17]. In contrast, previous studies have shown that CD82 is a tumor suppressor [18], and low CD82 expression has been associated with increased probability of metastatic disease [19]. It has further been discovered that liprin- α 1 inhibits CD82 in cancers of the breast and of the head and neck region [16]. To assess the potential of these biomarkers in the management of HPV-positive and HPV-negative OPSCC, we compared the expression of liprin- α 1 and CD82 in tumor cells to clinical characteristics and survival of the patients. Additionally, the expression of these biomarkers in tumor-infiltrating inflammatory cells was included in the analysis, as they are considered a significant prognostic factor in head and neck cancers [20].

Materials and Methods

Study Cohort and Patient Material

Our study population included 139 newly diagnosed OPSCC patients treated at the Helsinki University Hospital (HUS, Helsinki, Finland) during 2012–2016. Treatment modalities included definitive radiotherapy with or without chemotherapy, or surgery with or without postoperative (chemo)radiotherapy. The inclusion criteria for the study were existing tissue microarray (TMA) slides with adequate tissue material prepared in advance, as well as available HPV status.

Follow-up information and details on clinical characteristics were acquired manually from electronic patient records from the same database as was used in our previous reports [21, 22]. The clinicopathological characteristics included mean age at diagnosis, gender, smoking habit, alcohol use, TNM class (8th edition of American Joint Committee on Cancer staging), stage, grade of differentiation, and tumor site. Clinical characteristics were compared to biomarker assays performed with tumor samples. To further investigate the differences between HPV-positive and HPV-negative

OPSCC, we performed additional, corresponding analyses within patient subgroups according to HPV status. Follow-up time was determined as the time period from the date of the end of treatment until the last follow-up date or death.

The study design was approved by the Research Ethics Board at the HUS (Dnr: 51/13/03/02/2013), and institutional study permission was granted. Patients gave written consent prior to participation in the study.

Tissue Microarrays

TMAAs were prepared in advance from formalin-fixed and paraffin-embedded primary tumors for the immunohistochemical (IHC) analysis. Representative areas were selected from hematoxylin and eosin-stained slides, and six core biopsies (one mm in diameter) were detached from each tumor with the assistance of digital software by Auria Biobank (Turku, Finland). The core biopsies were then placed in a separate paraffin block with a tissue microarrayer (Beecher Instruments, Silver Spring, MD, USA). The method is the same as that described previously in our earlier reports [22]. In a few cases, the TMA spots no longer contained tumor tissue, in which case the result was excluded from the IHC analysis.

HPV Determination by mRNA in situ Hybridization

In situ hybridization (ISH) for high-risk HPV E6/E7 mRNA was carried out with the RNAscope[®] 2.5 HD Reagent kit (Advanced Cell Diagnostics, Inc., Hayward, CA) for genotypes 16, 18, 26, 31, 33, 35, 39, 45, 51, 52, 53, 56, 58, 59, 66, 68, 73, and 82. An endogenous housekeeping gene HS-PPIB (RNAscope[®]) probe and a bacterial gene DapB, diaminopimelate (RNAscope[®]) probe were used as positive and negative controls, respectively. The methodology is described in detail in the earlier work of Randén-Brady et al., where it was further shown that mRNA ISH is the recommended method for HPV determination in OPSCC [22].

Biomarker Immunohistochemistry

The primary antibodies used in our analysis were rabbit polyclonal liprin- α 1 (Proteintech, Manchester, U.K.) and mouse monoclonal CD82 (Abcam, Cambridge, U.K.). The secondary antibodies used were horseradish peroxidase (HRP) conjugate goat anti-mouse IgG (H+L) (Life Technologies, Rockford, IL, U.S.), and HRP conjugate goat anti-rabbit IgG (H+L) (Life Technologies, Rockford, IL, U.S.). The protocol for immunohistochemical staining analyses in our institution is described in detail in our earlier publication [21]. A positive control was applied in both liprin- α 1 and CD82 analyses.

The samples were immunoscored separately by two researchers (J. H. and A. S.). If there was disagreement between the investigators, the consensus was achieved unanimously. The expression of liprin- α 1 and CD82 was scored in the tumor cells and in the tumor-infiltrating lymphocytes (TILs). In our samples, the tumor cells can be differentiated from TILs by their nuclei; in tumor cells, the nuclei are large, and their morphology can be diverse, while in TILs, the nuclei are small and uniform in morphology, as illustrated in Figs. 1, 2. The staining of both biomarkers was mainly cytoplasmic. Liprin- α 1 expression was scored in tumor cells and in TILs, whereas CD82 expression was scored solely in tumor cells as TILs were consistently negative. As the majority of the samples showed positive immunostaining, the samples were graded according to intensity/darkness of staining (0 = negative/no staining, 1 = weak/light staining, 2 = moderate/medium staining, 3 = strong/dark staining), as presented in Fig. 3.

Statistical Methods

Statistical analyses were performed separately by three researchers (A.S., T.C., and L.J.), and the results were then compared for validation. We used IBM SPSS software version 27.0 for the statistical analyses. The χ^2 -test and Fischer's exact test were used to achieve the crosstab comparisons between biomarker expression and clinical characteristics. The independent samples *t* test was used with normally distributed continuous variables. For non-normally distributed continuous variables, the Mann-Whitney test was performed. Overall survival (OS) was utilized to assess survival, determined as the time period between the date of diagnosis and either the end of the follow-up or death of any cause. Log-rank test and Cox proportional hazards test were used for the statistical survival analysis, and the survival curves were illustrated by the Kaplan-Meier method.

To further measure the independent prognostic value of the biomarkers, we first performed univariable Cox test with each variable, with variables receiving *p* values below 0.01 being admitted to the multivariable analysis.

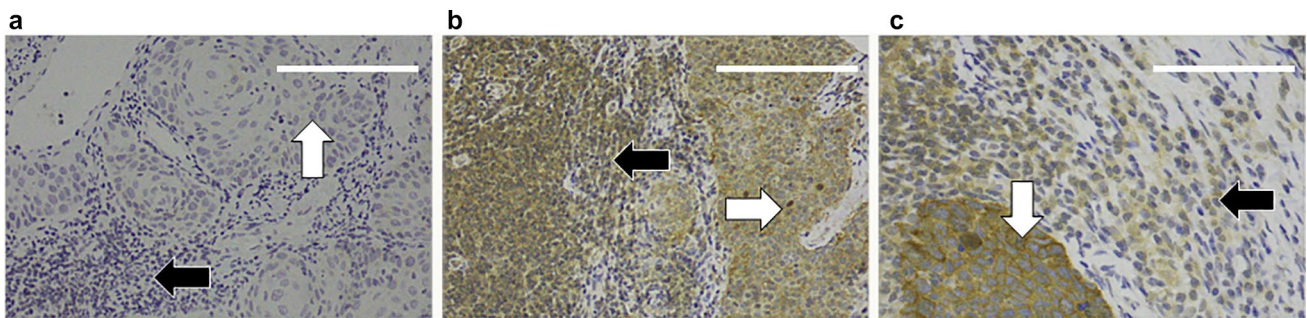

Fig. 1 Liprin- α 1 immunostaining (a) Negative immunostaining in tumor cells (white arrow) and in tumor-infiltrating lymphocytes (TILs) (black arrow), scale bar length 150 μ m, magnification \times 200 (b) Positive immunostaining in tumor cells (white arrow) and in TILs

(black arrow), scale bar length 150 μ m, magnification \times 200 (c) Positive immunostaining in tumor cells (white arrow) and in TILs (black arrow), scale bar length 75 μ m, magnification \times 400

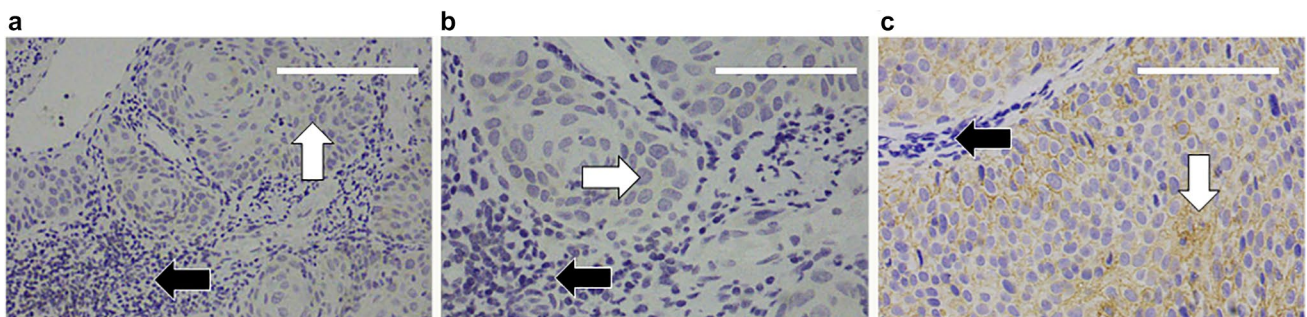

Fig. 2 CD82 immunostaining (a) Negative immunostaining in tumor cells (white arrow) and in TILs (black arrow), scale bar length 150 μ m, magnification \times 200 (b) Negative immunostaining in tumor cells (white arrow) and in TILs (black arrow), scale bar length 75 μ m,

magnification \times 400 (c) Negative immunostaining in TILs (black arrow) and positive immunostaining in tumor cells (white arrow), scale bar length 75 μ m, magnification \times 400

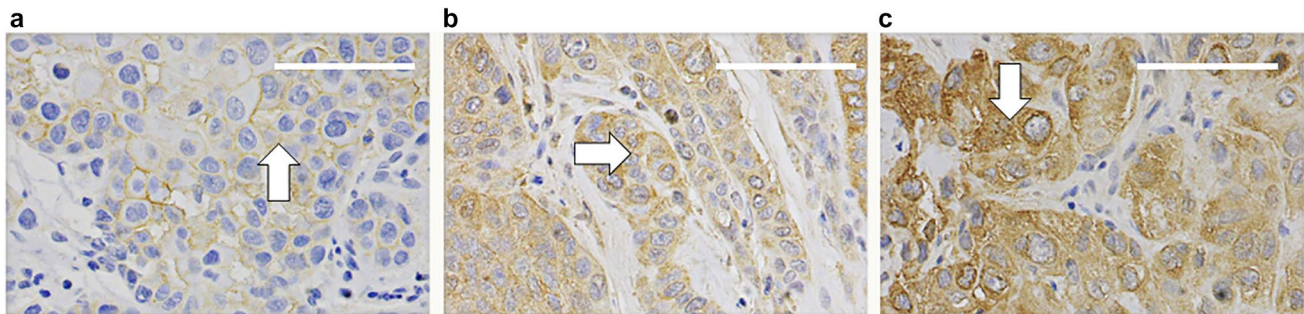

Fig. 3 Grading of immunostaining intensity (a) weak/light staining (b) moderate/medium staining (c) strong/dark staining of biomarker, scale bar length 75 μ m, magnification \times 400

Results

Clinical Characteristics

Moderate or strong expression of liprin- α 1 in TILs was detected in 81 patients (59.6%) among the whole cohort, and the stronger expression correlated with male gender ($p=0.013$), lower N class ($p=0.004$), lower stage ($p<0.001$), and higher grade of differentiation ($p=0.048$). We further observed a correlation with smoking and negative or weak expression of liprin- α 1 in TILs ($p=0.010$), as most of non- and ex-smokers (63.2% and 75.6%, respectively) presented stronger immunostaining, whereas most of current smokers (54.4%) presented negative or weak immunostaining. We observed no correlation between liprin- α 1 expressions in TILs and in tumor cells. Further, liprin- α 1 expression in TILs did not correlate with CD82 expression in tumor cells (Table 1).

There was moderate or strong expression of liprin- α 1 in tumor cells in 104 patients (75.9%) among the whole cohort. We found significant correlation between liprin- α 1 and CD82 expression in tumor cells ($p=0.029$). Among the patients with negative or weak CD82 immunostaining, 71.2% showed moderate or strong immunostaining of liprin- α 1. No further correlation was seen between liprin- α 1 expression in tumor cells and clinical characteristics (Table 2).

The majority of the patients (77.4%) among the whole cohort presented negative or weak CD82 expression in tumor cells. We saw no correlation between CD82 expression and clinical characteristics (Table 3).

Survival

The median follow-up time was 50 months (range 0–60). In the Log-rank analysis, moderate or strong expression of liprin- α 1 in TILs correlated with favorable OS among the whole cohort ($p<0.001$) and among HPV-positive patients ($p=0.042$). There was no significant correlation in the

survival analysis among the HPV-negative subgroup. The Kaplan–Meier curves of the association of OS and liprin- α 1 are illustrated in Fig. 4.

In the Cox regression univariable analysis, moderate or strong expression of liprin- α 1 in TILs correlated with favorable OS ($p=0.002$). However, in multivariable analysis, we saw no independent prognostic significance with liprin- α 1 expression in TILs (Supplemental Table 1).

There were no associations with survival and elevated expression of liprin- α 1 or CD82 in tumor cells.

HPV Subgroups

Among the entire patient cohort, we found significant correlation between moderate or strong liprin- α 1 expressions in TILs and HPV positivity ($p<0.001$); a majority (68.3%) of the HPV-positive samples presented moderate or strong liprin- α 1 expression in TILs (Table 1). Following division according to HPV status, 104 patients (74.8%) altogether were in the HPV-positive subgroup, and 35 patients (25.2%) were in the HPV-negative subgroup.

In the analyses within the subgroups, there was a moderate correlation between male gender and strong liprin- α 1 expression in TILs ($p=0.049$) among the HPV-positive patients. Further, among HPV-positive patients, we found an association with strong liprin- α 1 expression and concurrent negative or weak CD82 expression in tumor cells ($p=0.006$). Among HPV-negative patients, there was a moderate correlation between current smoking habit and negative or weak CD82 expression in tumor cells ($p=0.048$). The findings according to the HPV subgroup are presented in Supplemental Tables 2 and 3

Discussion

Our study reports novel findings regarding liprin- α 1 expression in OPSCC. The previous findings of Pehkonen et al. have shown the prognostic significance of liprin- α 1 in head

Table 1 Clinical characteristics according to liprin- α 1-expression in tumor-infiltrating lymphocytes

	liprin- α 1 0–1	%	liprin- α 1 2–3	%	<i>p</i> value	Miss- ing / % (<i>N</i> = 136)
Number of patients	55	40.4	81	59.6		
Mean age at diagnosis	62.5		60.8		0.289	
Gender					0.013	
Male	37	34.9	69	65.1		
Female	18	60.0	12	40.0		
Smoking habit					0.010	
Non	14	36.8	24	63.2		
Ex	10	24.4	31	75.6		
Current	31	54.4	26	45.6		
Heavy alcohol use					0.056	23 / 16.9
Non	23	35.9	41	64.1		
Ex	11	68.8	5	31.2		
Current	13	39.4	20	60.6		
T class					0.667	
T1–T2	56	39.1	53	60.9		
T3–T4	21	42.9	28	57.1		
N class					0.004	
N0–N1	34	33.7	69	66.3		
N2–N3	20	62.5	12	37.5		
Stage					< 0.001	
I–II	28	30.4	64	69.6		
III–IV	27	61.4	17	38.6		
Grade of differentiation					0.033	
I	2	66.7	1	33.3		
II	15	60.0	10	40.0		
III	38	35.2	70	64.8		
Tumor site					0.068	
Tonsil	27	32.5	56	67.5		
Base of tongue	16	47.1	18	52.9		
Soft palate	9	64.3	5	35.7		
Posterior wall of oropharynx	3	60.0	2	40.0		
HPV status					< 0.001	
HPV +	32	31.7	69	68.3		
HPV –	23	65.7	12	34.3		

HPV Human papillomavirus, liprin- α 1 0–1 negative-weak positivity, liprin- α 1 2–3 moderate-strong positivity

p < 0.05

and neck squamous cell carcinomas [23], and these findings provided the background for our study. Although in our analysis, the majority of the patient samples showed moderate or strong liprin- α 1 positivity in tumor cells, no statistically significant association with impaired prognosis was observed. Instead, elevated liprin- α 1 expression in the TILs had a favorable association with prognosis, especially in HPV-positive OPSCC patients, but also among the entire patient cohort. Furthermore, we found that elevated liprin- α 1 expression in tumor cells correlated with weak tumor expression of CD82, which is in line with a previous finding [16].

Our findings, especially considering liprin- α 1 expression in TILs, may be valuable in the future, particularly when considering potential candidates for immunotherapies in both HPV-positive and HPV-negative OPSCC [24].

It is well established that chromosomal region 11q13 is often overexpressed in oral carcinomas [25]. The PPFIA1 gene residing at the 11q13 region encodes liprin- α 1 protein, and therefore, we assume that the elevated expression of liprin- α 1 in OPSCC could be partly explained by 11q13 amplification. Remarkably, it has recently been discovered that PPFIA1 gene is targeted by miR-142-3p, and possibly

Table 2 Clinical characteristics according to liprin- α 1-expression in tumor cells

	liprin- α 1 0–1	%	liprin- α 1 2–3	%	<i>p</i> value	Miss- ing / % (<i>N</i> =137)
Number of patients	33	24.1	104	75.9		
Mean age at diagnosis	61.4		61.6		0.886	
Gender					0.913	
Male	26	24.3	81	75.7		
Female	7	23.3	23	76.7		
Smoking habit					0.267	
Non	13	33.3	26	66.7		
Ex	9	22.0	32	78.0		
Current	11	19.3	46	80.7		
Heavy alcohol use					0.513	23 / 16.8
Non	21	32.3	44	67.7		
Ex	3	18.8	13	81.2		
Current	8	24.2	25	75.8		
T class					0.417	
T1–T2	56	21.8	68	78.2		
T3–T4	14	28.0	36	72.0		
N class					0.363	
N0–N1	27	26.0	77	74.0		
N2–N3	6	18.2	27	81.8		
Stage					0.227	
I–II	25	27.2	67	72.8		
III–IV	8	17.8	37	82.2		
Grade of differentiation					1.000	
I	0	0.0	3	100.0		
II	6	24.0	19	76.0		
III	27	24.8	82	75.2		
Tumor site					0.684	
Tonsil	20	24.1	63	75.9		
Base of tongue	10	28.6	25	71.4		
Soft palate	3	21.4	11	78.6		
Posterior wall of oropharynx	0	0.0	5	100.0		
HPV status					0.265	
HPV +	27	26.5	75	73.5		
HPV –	6	17.1	29	82.9		
CD82 in tumor					0.029	
0–1	30	28.8	74	71.2		
2–3	3	9.7	28	90.3		

HPV human papillomavirus, liprin- α 1 0–1 negative-weak positivity, liprin- α 1 2–3 moderate-strong positivity. *p* < 0.05

downregulated in HPV-positive OPSCC [26]. Additionally, it is possible that the previously observed tumor-promoting functions of liprin- α 1 are context-dependent, as has earlier been suggested for breast cancer [15]. Interestingly, Ramos-Garcia et al. additionally suggested that cigarette smoking may associate with the 11q13 amplification, and that HPV has little to no effect on the phenomenon [25]. However, this hypothesis cannot be validated based on our analysis. Further research is needed to define the possible interactions

of HPV and liprin- α 1 in OPSCC, particularly considering OPSCC's distinct disease profile compared to other malignancies of the head and neck [4].

Few significant differences were observed between HPV-positive and HPV-negative OPSCC patient subgroups in our analysis. In the HPV-positive subgroup, strong liprin- α 1 expression in TILs was associated with favorable OS and male gender. Furthermore, strong liprin- α 1 expression in tumor tissue correlated with weak CD82 staining.

Table 3 Clinical characteristics according to CD82 expression in tumor cells

	CD82 0–1	%	CD82 2–3	%	<i>p</i> value	Miss- ing / % (<i>N</i> =137)
Number of patients	106	77.4	31	22.6		
Mean age at diagnosis	62.1		60.1		0.296	
Gender					0.280	
Male	79	75.2	26	24.8		
Female	27	84.4	5	15.6		
Smoking habit					0.478	
Non	32	80.0	8	20.0		
Ex	29	70.7	12	29.3		
Current	45	80.4	11	19.6		
Heavy alcohol use					1.000	23 / 16.8
Non	51	77.3	15	22.7		
Ex	12	80.0	3	20.0		
Current	26	78.8	7	21.2		
T class					0.326	
T1–T2	65	74.7	22	25.3		
T3–T4	41	82.0	9	18.0		
N class					0.484	
N0–N1	79	76.0	25	24.0		
N2–N3	27	81.8	6	18.2		
Stage					0.722	
I–II	72	78.3	20	21.7		
III–IV	34	75.6	11	24.4		
Grade of differentiation					0.177	
I	1	33.3	2	66.7		
II	19	76.0	6	24.0		
III	86	78.9	23	21.1		
Tumor site					0.811	
Tonsil	63	75.9	20	24.1		
Base of tongue	29	82.9	6	17.1		
Soft palate	10	71.4	4	28.6		
Posterior wall of oropharynx	4	80.0	1	20.0		
HPV status					0.537	
HPV +	81	78.6	22	21.4		
HPV –	25	73.5	9	26.5		

HPV human papillomavirus, CD82 0–1 negative-weak positivity, CD82 2–3 moderate-strong positivity

Interestingly, these results were in line with those of the entire patient cohort. In HPV-negative patients, weak CD82 expression appeared to correlate with current smoking habit. However, it is difficult to assess the impact of this finding, as most of the HPV-negative patients were smokers. Indeed, previous studies on other malignancies have not been able to establish a link between smoking and CD82 regulation [27]. Although our small sample size may limit definitive conclusions, it seems that there are distinct dissimilarities in the clinicopathological characteristics of the expression of liprin-α1 and CD82 between HPV-positive and HPV-negative OPSCC.

According to the present results, strong expression of liprin-α1 in TILs correlated significantly with improved survival among the entire cohort as well as among HPV-positive patients. Remarkably, as mentioned earlier, previous studies have associated liprin-α1 with impaired prognosis in other malignancies when found specifically in tumor cells [16, 17, 28], and therefore, our study presents novel information regarding the possible role of liprin-α1 in the tumor microenvironment (TME), of which TILs are significant components in OPSCC [24]. Although the small number of events in our data may limit robust conclusions on independent prognostic significance, we suggest that elevated

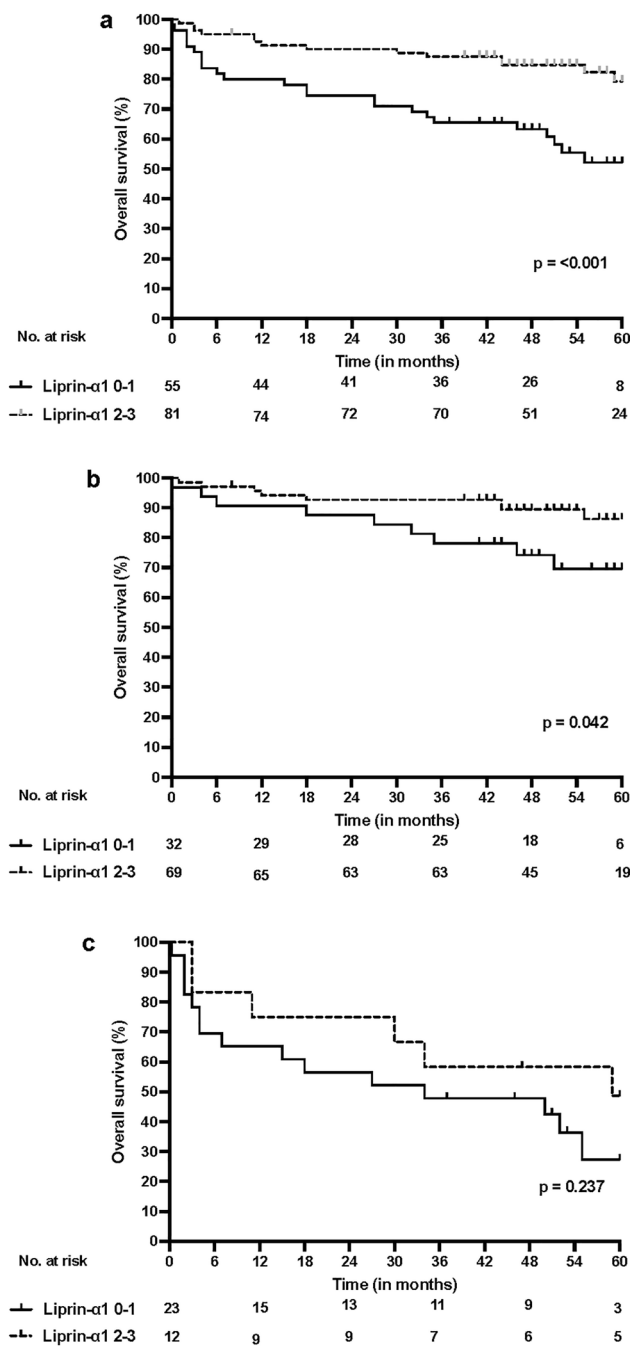

Fig. 4 (a) Overall survival (OS) according to liprin-α1 expression in TILs in the whole patient cohort (b) OS according to liprin-α1 in TILs in HPV-positive patients (c) OS according to liprin-α1 expression in TILs in HPV-negative patients

liprin-α1 expression in TME is not as detrimental to survival as opposed to elevated expression in the tumor cells, particularly in HPV-positive OPSCC.

As we have previously shown, HPV-positive OPSCC patients often carry a primary tumor with smaller volume compared to patients with HPV-negative OPSCC [4]. Furthermore, the prognostic role of TILs has been thoroughly

studied in other malignancies [29–31], and particularly in OPSCC, a high number of TILs have been associated with favorable prognosis and lower T class [20]. Therefore, based on our results, we suggest that liprin-α1 in TME could be one of the factors contributing to the phenomena described above, possibly by restricting tumor growth. We believe that single-cell assays could provide adequate means to assess the functions of liprin-α1 in TME for further research. It is widely recognized that spatial analysis of the expressed proteins and tumor tissues can provide more detailed information on the pathophysiological functions of different biomarkers and their interactions in oncogenic processes [9].

In other malignancies such as breast cancer, it has been shown that liprin has several cancer-promoting functions when found in tumor cells [12, 23, 28], for example, the ability to increase cell motility and extracellular matrix degradation, and thus, invasiveness. However, the functions of liprin-α1 may differ depending on the type of cancer, partly due the complexity and heterogeneity of the 11q13 chromosome region [13, 25]. Remarkably, it has been suggested that liprin-α1 has invasion-inhibiting abilities in head and neck squamous cell carcinomas [23]. Furthermore, evidence of interactions with a tumor suppressor ING4 in vitro has been found [32]. These phenomena could partly contribute to the favorable prognosis in OPSCC, as is presented in our analysis. Interestingly, in earlier findings with breast cancer by Chiaretti et al., liprin-α1 was found to interact with liprin-β proteins, and liprin-β2 was seen to disrupt cancer cell invasion [14]. However, liprin-β proteins were not observed in our analysis, and thus, their role in OPSCC remains unclear.

In addition to the association with favorable OS, in our analysis, the expression of liprin-α1 in TILs appeared to be linked with lower N class and tumor stage among the entire cohort, and these two clinical characteristics are known to associate with favorable prognosis in OPSCC [33]. Further, strong liprin-α1 expression in TILs was further associated with higher grade, but the impact of this finding is unclear, as the prognostic significance of the grade of differentiation of the tumor is disputable in OPSCC [34].

Although the role of liprin-α1 has previously been studied in head and neck squamous cell carcinomas in vitro [16], to our knowledge, the current analysis is the first clinical study to consider squamous cell carcinomas as well as the association of TILs exclusive to the region of oropharynx, and further involving the HPV status in the analysis. In addition, the strengths of our analysis included extensive follow-up time. The limitations of our study include the limited number of samples.

Conclusions

Our findings suggest that elevated expression of liprin- α 1 in TILs may play a prognostic role in OPSCC and particularly in the HPV-positive disease. However, the details of the pathogenesis were not addressed in the present study. Furthermore, it is possible that in OPSCC, HPV infection may affect liprin- α 1 expression and function in tumor cells. Our results, along with several previous intriguing findings, are worthy of more detailed inspection. We are advocating the incorporation of HPV-differentiation analyses in biomarker studies regarding OPSCC to gain more specific information on the role of HPV in the pathogenesis as well as to facilitate treatment individualization. Further research with larger sample sizes and added focus on the pathogenetic aspects are warranted to define the role of liprin- α 1 in HPV-positive and HPV-negative OPSCC.

Supplementary Information The online version contains supplementary material available at <https://doi.org/10.1007/s12105-023-01565-7>.

Acknowledgements The authors thank Onerva Levälampi for excellent technical support and Kenneth Quek for language editing.

Author Contributions Conceptualization; AS, TC, JH, HP, OM. Data curation; AS, TC. Formal analysis; AS, TC, LJ, RR-B, HP, OM, PRK. Funding acquisition; AS, AM. Investigation; AS, JH, OM, HP. Methodology; TC, LJ, AS, AM, JH, HP, OM, RR-B, PRK. Project administration; AS, JH, TC, AM. Resources; AM, TC, CH, OM. Software; AS, TC, LJ. Supervision; JH, AM, TC. Validation; TC, JH, AM, LJ, RR-B, OM, HP, JT, CH, PM. Visualization; AS. Roles/Writing—original draft; AS. Writing—review and editing; AS, TC, LJ, JH, AM, RR-B, OM, HP, JT, CH, PM, PRK.

Funding Open Access funding provided by University of Helsinki including Helsinki University Central Hospital. This research was funded by the Sigrid Jusélius Foundation, Suomen Naishammaslääkärityr. and Cancer Foundation Finland.

Data Availability Data presented in this study are available on request from the corresponding author. The data are not publicly available due to patient data security.

Code Availability Not applicable in this study.

Declarations

Conflict of Interests The authors declare that they have no conflict of interest.

Ethical Approval All procedures performed in studies involving human participants were in accordance with the ethical standards of the institutional and/or national research committee and with the 1964 Helsinki Declaration and its later amendments or comparable ethical standards. Approval was granted by the Research Ethics Board of Helsinki University Hospital (Dnr: 51/13/03/02/2013).

Informed Consent Informed consent was obtained from all individual participants included in the study.

Consent for Publication For this type of study, consent for publication is not required.

Open Access This article is licensed under a Creative Commons Attribution 4.0 International License, which permits use, sharing, adaptation, distribution and reproduction in any medium or format, as long as you give appropriate credit to the original author(s) and the source, provide a link to the Creative Commons licence, and indicate if changes were made. The images or other third party material in this article are included in the article's Creative Commons licence, unless indicated otherwise in a credit line to the material. If material is not included in the article's Creative Commons licence and your intended use is not permitted by statutory regulation or exceeds the permitted use, you will need to obtain permission directly from the copyright holder. To view a copy of this licence, visit <http://creativecommons.org/licenses/by/4.0/>.

References

- Sung H, Ferlay J, Siegel RL, Laversanne M, Soerjomataram I, Jemal A, Bray F (2021) Global Cancer Statistics 2020: GLOBOCAN estimates of incidence and mortality worldwide for 36 cancers in 185 countries. *CA Cancer J Clin* 71(3):209–249. <https://doi.org/10.3322/caac.21660>
- Mehanna H, Beech T, Nicholson T, Hariry I, McConkey C, Paleri V, Roberts S (2013) Prevalence of human papillomavirus in oropharyngeal and nonoropharyngeal head and neck cancer—systematic review and meta-analysis of trends by time and region. *Head Neck* 35(5):747–755. <https://doi.org/10.1002/hed.22015>
- Benson E, Li R, Eisele D, Fakhry C (2014) The clinical impact of HPV tumor status upon head and neck squamous cell carcinomas. *Oral Oncol* 50(6):565–574. <https://doi.org/10.1016/j.oraloncol.2013.09.008>
- Carpén T, Sjöblom A, Lundberg M, Haglund C, Markkola A, Syrjänen S et al (2018) Presenting symptoms and clinical findings in HPV-positive and HPV-negative oropharyngeal cancer patients. *Acta Otolaryngol* 138(5):513–518. <https://doi.org/10.1080/00016489.2017.1405279>
- Ang KK, Harris J, Wheeler R, Weber R, Rosenthal DI, Nguyen-Tân PF et al (2010) Human papillomavirus and survival of patients with oropharyngeal cancer. *N Engl J Med* 363(1):24–35. <https://doi.org/10.1056/NEJMoa0912217>
- Oosthuizen JC, Kinsella JB (2016) Is treatment de-escalation a reality in HPV related oropharyngeal cancer? *Surgeon* 14(4):180–183. <https://doi.org/10.1016/j.surge.2016.04.002>
- Stjernström KD, Jensen JS, Jakobsen KK, Grønhøj C, von Buchwald C (2019) Current status of human papillomavirus positivity in oropharyngeal squamous cell carcinoma in Europe: a systematic review. *Acta Otolaryngol* 139(12):1112–1116. <https://doi.org/10.1080/00016489.2019.1669820>
- Kamel HFM, Al-Amodi HSAB (2017) Exploitation of gene expression and cancer biomarkers in paving the path to era of personalized medicine. *Genomics Proteomics Bioinformatics* 15(4):220–235. <https://doi.org/10.1016/j.gpb.2016.11.005>
- Sant GR, Knopf KB, Albala DM (2017) Live-single-cell phenotypic cancer biomarkers—future role in precision oncology? *NPJ Precis Oncol* 1(1):21. <https://doi.org/10.1038/s41698-017-0025-y>
- Füzéry AK, Levin J, Chan MM, Chan DW (2013) Translation of proteomic biomarkers into FDA approved cancer diagnostics: issues and challenges. *Clin Proteomics* 10(1):13. <https://doi.org/10.1186/1559-0275-10-13>
- Bozec A, Culié D, Poissonnet G, Demard F, Dassonville O (2021) Current therapeutic strategies in patients with oropharyngeal

- squamous cell carcinoma: impact of the tumor HPV status. *Cancers* (Basel). <https://doi.org/10.3390/cancers13215456>
12. Chiaretti S, de Curtis I (2016) Role of Liprins in the Regulation of Tumor Cell Motility and Invasion. *Curr Cancer Drug Targets* 16(3):238–248. <https://doi.org/10.2174/156800961603160206124103>
 13. Pehkonen H, von Nandelstadh P, Karhemo PR, Lepikhova T, Grenman R, Lehti K, Monni O (2016) Liprin- α 1 is a regulator of vimentin intermediate filament network in the cancer cell adhesion machinery. *Sci Rep* 6:24486. <https://doi.org/10.1038/srep24486>
 14. Chiaretti S, Astro V, Chiricozzi E, de Curtis I (2016) Effects of the scaffold proteins liprin- α 1, β 1 and β 2 on invasion by breast cancer cells. *Biol Cell* 108(3):65–75. <https://doi.org/10.1111/boc.201500063>
 15. Astro V, Asperti C, Cangi MG, Doglioni C, de Curtis I (2011) Liprin- α 1 regulates breast cancer cell invasion by affecting cell motility, invadopodia and extracellular matrix degradation. *Oncogene* 30(15):1841–1849. <https://doi.org/10.1038/onc.2010.562>
 16. Pehkonen H, Lento M, von Nandelstadh P, Filippou A, Grénman R, Lehti K, Monni O (2018) Liprin- α 1 modulates cancer cell signaling by transmembrane protein CD82 in adhesive membrane domains linked to cytoskeleton. *Cell Commun Signal* 16(1):41. <https://doi.org/10.1186/s12964-018-0253-y>
 17. Xu C, Liu Y, Wang P, Fan W, Rue TC, Upton MP et al (2010) Integrative analysis of DNA copy number and gene expression in metastatic oral squamous cell carcinoma identifies genes associated with poor survival. *Mol Cancer* 9:143. <https://doi.org/10.1186/1476-4598-9-143>
 18. Liu WM, Zhang XA (2006) KAI1/CD82, a tumor metastasis suppressor. *Cancer Lett* 240(2):183–194. <https://doi.org/10.1016/j.canlet.2005.08.018>
 19. Miranti CK (2009) Controlling cell surface dynamics and signaling: how CD82/KAI1 suppresses metastasis. *Cell Signal* 21(2):196–211. <https://doi.org/10.1016/j.cellsig.2008.08.023>
 20. Almagush A, Jouhi L, Atula T, Haglund C, Mäkitie A, Hagström J, Leivo I (2022) Tumour-infiltrating lymphocytes in oropharyngeal cancer: a validation study according to the criteria of the International Immuno-Oncology Biomarker Working Group. *Br J Cancer* 126(11):1589–1594. <https://doi.org/10.1038/s41416-022-01708-7>
 21. Sjöblom A, Stenman UH, Hagström J, Jouhi L, Haglund C, Syrjänen S et al (2021) Tumor-associated trypsin inhibitor (TATI) as a biomarker of poor prognosis in oropharyngeal squamous cell carcinoma irrespective of HPV status. *Cancers* (Basel). <https://doi.org/10.3390/cancers13112811>
 22. Randén-Brady R, Carpén T, Jouhi L, Syrjänen S, Haglund C, Tarkkanen J et al (2019) In situ hybridization for high-risk HPV E6/E7 mRNA is a superior method for detecting transcriptionally active HPV in oropharyngeal cancer. *Hum Pathol* 90:97–105. <https://doi.org/10.1016/j.humpath.2019.05.006>
 23. Pehkonen H, de Curtis I, Monni O (2021) Liprins in oncogenic signaling and cancer cell adhesion. *Oncogene* 40(46):6406–6416. <https://doi.org/10.1038/s41388-021-02048-1>
 24. Hendry S, Salgado R, Gevaert T, Russell PA, John T, Thapa B et al (2017) Assessing tumor-infiltrating lymphocytes in solid tumors: a practical review for pathologists and proposal for a standardized method from the international immuno-oncology biomarkers working group: part 2: TILs in melanoma, gastrointestinal tract carcinomas, non-small cell lung carcinoma and mesothelioma, endometrial and ovarian carcinomas, squamous cell carcinoma of the head and neck, genitourinary carcinomas, and primary brain tumors. *Adv Anat Pathol* 24(6):311–335. <https://doi.org/10.1097/pap.0000000000000161>
 25. Ramos-García P, Ruiz-Ávila I, Gil-Montoya JA, Ayén Á, González-Ruiz L, Navarro-Triviño FJ, González-Moles MÁ (2017) Relevance of chromosomal band 11q13 in oral carcinogenesis: an update of current knowledge. *Oral Oncol* 72:7–16. <https://doi.org/10.1016/j.oraloncology.2017.04.016>
 26. Wang J, Xi X, Shang W, Acharya A, Li S, Savkovic V et al (2019) The molecular differences between human papillomavirus-positive and -negative oropharyngeal squamous cell carcinoma: a bioinformatics study. *Am J Otolaryngol* 40(4):547–554. <https://doi.org/10.1016/j.amjoto.2019.04.015>
 27. Yu L, Zhou L, Wu S, Gong X, Feng Z, Ma L et al (2014) Clinicopathological significance of cancer stem cells marked by CD133 and KAI1/CD82 expression in laryngeal squamous cell carcinoma. *World J Surg Oncol* 12:118. <https://doi.org/10.1186/1477-7819-12-118>
 28. Yang J, Wu NN, Huang DJ, Luo YC, Huang JZ, He HY et al (2017) PPF1A1 is upregulated in liver metastasis of breast cancer and is a potential poor prognostic indicator of metastatic relapse. *Tumour Biol* 39(7):1010428317713492. <https://doi.org/10.1177/1010428317713492>
 29. Chang H, Jung WY, Kang Y, Lee H, Kim A, Kim HK et al (2016) Programmed death-ligand 1 expression in gastric adenocarcinoma is a poor prognostic factor in a high CD8+ tumor infiltrating lymphocytes group. *Oncotarget* 7(49):80426–80434. <https://doi.org/10.18632/oncotarget.12603>
 30. Kinoshita T, Muramatsu R, Fujita T, Nagumo H, Sakurai T, Noji S et al (2016) Prognostic value of tumor-infiltrating lymphocytes differs depending on histological type and smoking habit in completely resected non-small-cell lung cancer. *Ann Oncol* 27(11):2117–2123. <https://doi.org/10.1093/annonc/mdw319>
 31. Stanton SE, Disis ML (2016) Clinical significance of tumor-infiltrating lymphocytes in breast cancer. *J Immunother Cancer* 4:59. <https://doi.org/10.1186/s40425-016-0165-6>
 32. Shen JC, Unoki M, Ythier D, Duperray A, Varticovski L, Kumamoto K et al (2007) Inhibitor of growth 4 suppresses cell spreading and cell migration by interacting with a novel binding partner, liprin alpha1. *Cancer Res* 67(6):2552–2558. <https://doi.org/10.1158/0008-5472.Can-06-3870>
 33. de França GM, da Silva WR, Medeiros CKS, Júnior JF, de Moura SE, Galvão HC (2022) Five-year survival and prognostic factors for oropharyngeal squamous cell carcinoma: retrospective cohort of a cancer center. *Oral Maxillofac Surg* 26(2):261–269. <https://doi.org/10.1007/s10006-021-00986-4>
 34. Roland NJ, Caslin AW, Nash J, Stell PM (1992) Value of grading squamous cell carcinoma of the head and neck. *Head Neck* 14(3):224–229. <https://doi.org/10.1002/hed.2880140310>

Publisher's Note Springer Nature remains neutral with regard to jurisdictional claims in published maps and institutional affiliations.

Authors and Affiliations

Anni Sjöblom¹  · Henna Pehkonen² · Lauri Jouhi³ · Outi Monni⁴ · Reija Randén-Brady¹ · Piia-Riitta Karhemo² · Jussi Tarkkanen¹ · Caj Haglund⁵ · Petri Mattila³ · Antti Mäkitie^{3,6,9} · Jaana Hagström^{7,8} · Timo Carpen⁹

✉ Anni Sjöblom
anni.sjoblom@fimnet.fi
Henna Pehkonen
henna.pehkonen@helsinki.fi
Lauri Jouhi
lauri.jouhi@helsinki.fi
Outi Monni
outi.monni@helsinki.fi
Reija Randén-Brady
reija.randen-brady@hus.fi
Piia-Riitta Karhemo
piia-riitta.karhemo@helsinki.fi
Jussi Tarkkanen
jussi.tarkkanen@hus.fi
Caj Haglund
caj.haglund@hus.fi
Petri Mattila
petri.mattila@hus.fi
Antti Mäkitie
antti.makitie@helsinki.fi
Jaana Hagström
jaana.hagstrom@hus.fi
Timo Carpen
timo.carpen@fimnet.fi

- ¹ Department of Pathology, University of Helsinki and Helsinki University Hospital, PO Box 21, 00014 Helsinki, Finland
- ² Applied Tumor Genomics Research Program, Faculty of Medicine, University of Helsinki, Helsinki, Finland
- ³ Department of Otorhinolaryngology, Head and Neck Surgery, University of Helsinki and Helsinki University Hospital, Helsinki, Finland
- ⁴ Applied Tumor Genomics Research Program and Department of Oncology, Clincum, Faculty of Medicine, University of Helsinki, Helsinki, Finland
- ⁵ Research Programs Unit, Translational Cancer Medicine and Department of Surgery, University of Helsinki and Helsinki University Hospital, Helsinki, Finland
- ⁶ Division of Ear, Nose and Throat Diseases, Department of Clinical Sciences, Intervention and Technology, Karolinska Institutet and Karolinska Hospital, Stockholm, Sweden
- ⁷ Department of Pathology and Research Programs Unit, Translational Cancer Medicine, University of Helsinki, Helsinki, Finland
- ⁸ Department of Oral Pathology and Oral Radiology, University of Turku, Turku, Finland
- ⁹ Departments of Pathology and of Otorhinolaryngology, Head and Neck Surgery and Research Program in Systems Oncology, Faculty of Medicine, University of Helsinki, Helsinki, Finland